Celula Eucariota

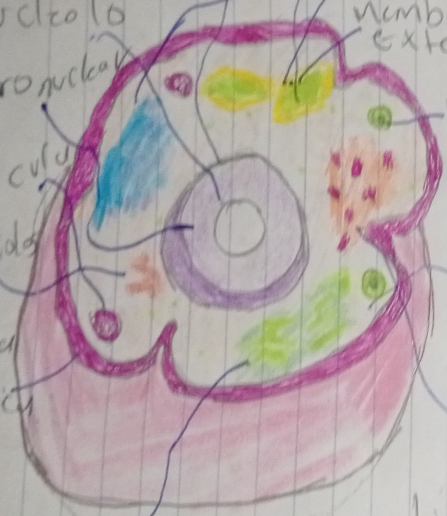

Reticulo endoplasmatico liso

Reticulo endoplasmatico Rugoso.

Celula Procariota

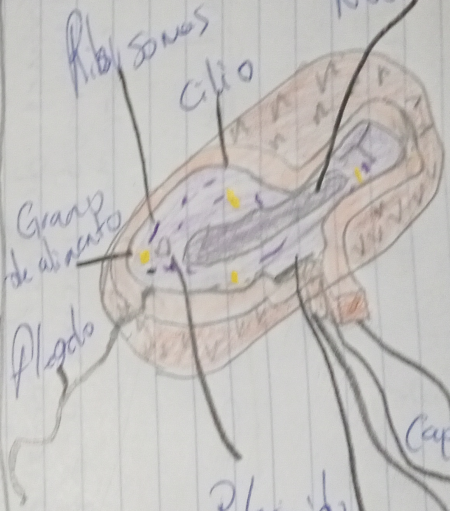

Elek G.
Zamo Recinos
Lic. Enfermeria
3er trimestre