

Mi Universidad

MAPAS

Jonathan Omar Galdámez Altamirano

Parcial II

Fisiopatología III

Dr. Gerardo Cancino Gordillo

Medicina Humana

Cuarto Semestre

Comitán de Domínguez, Chiapas a 26 de Abril de 2025

Resfriado común

infección de vías respiratorias superiores de origen viral



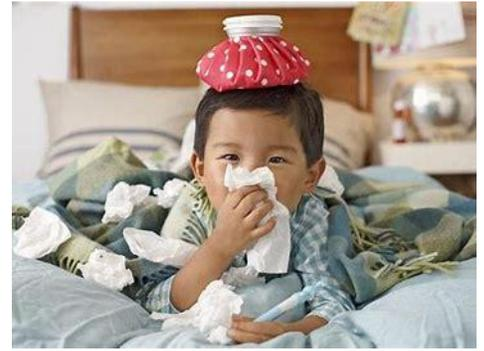

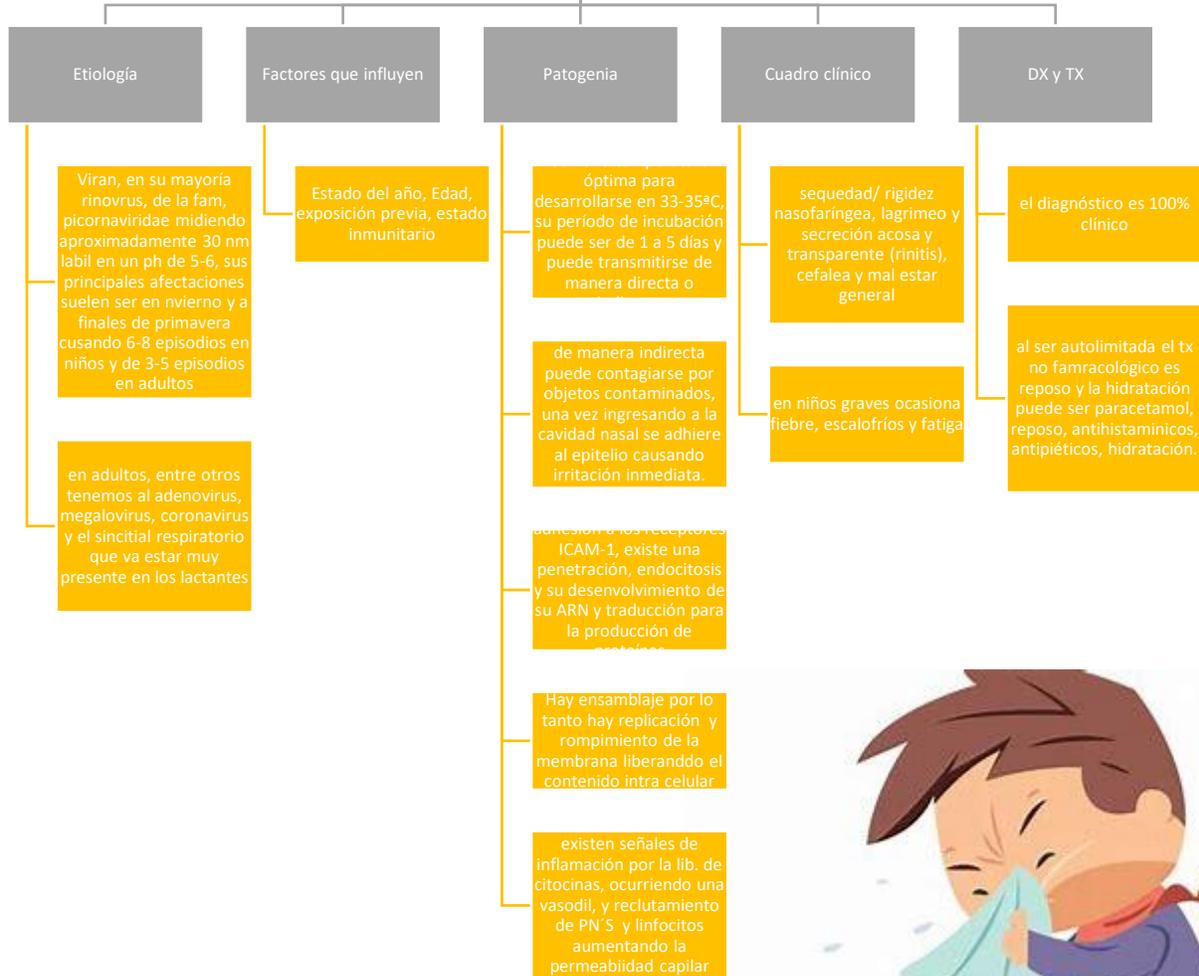

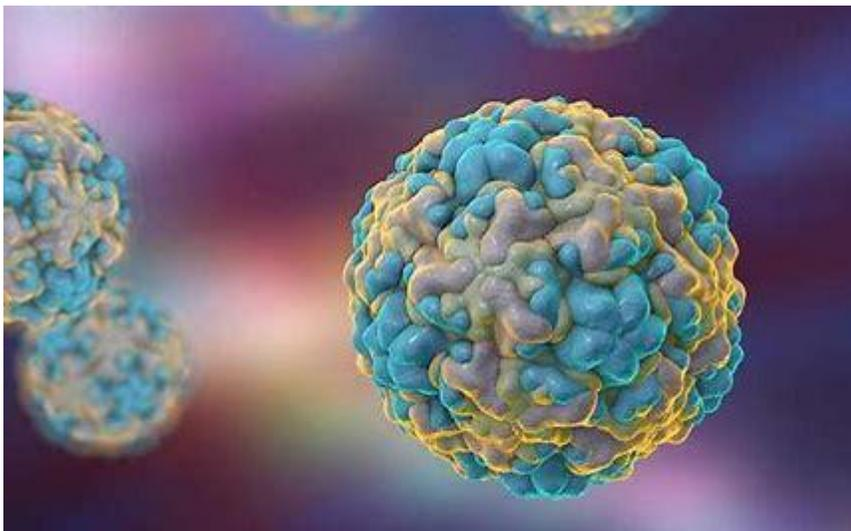

Tuberculosis







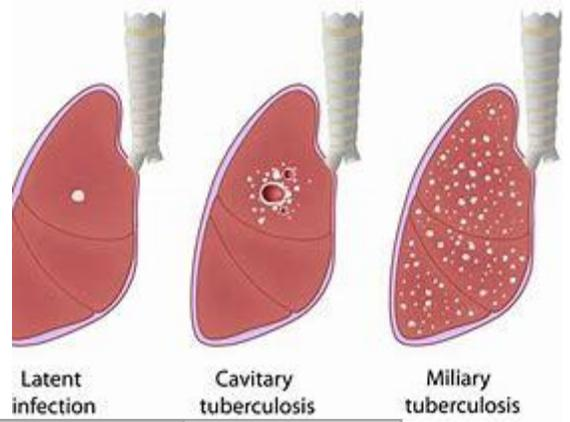

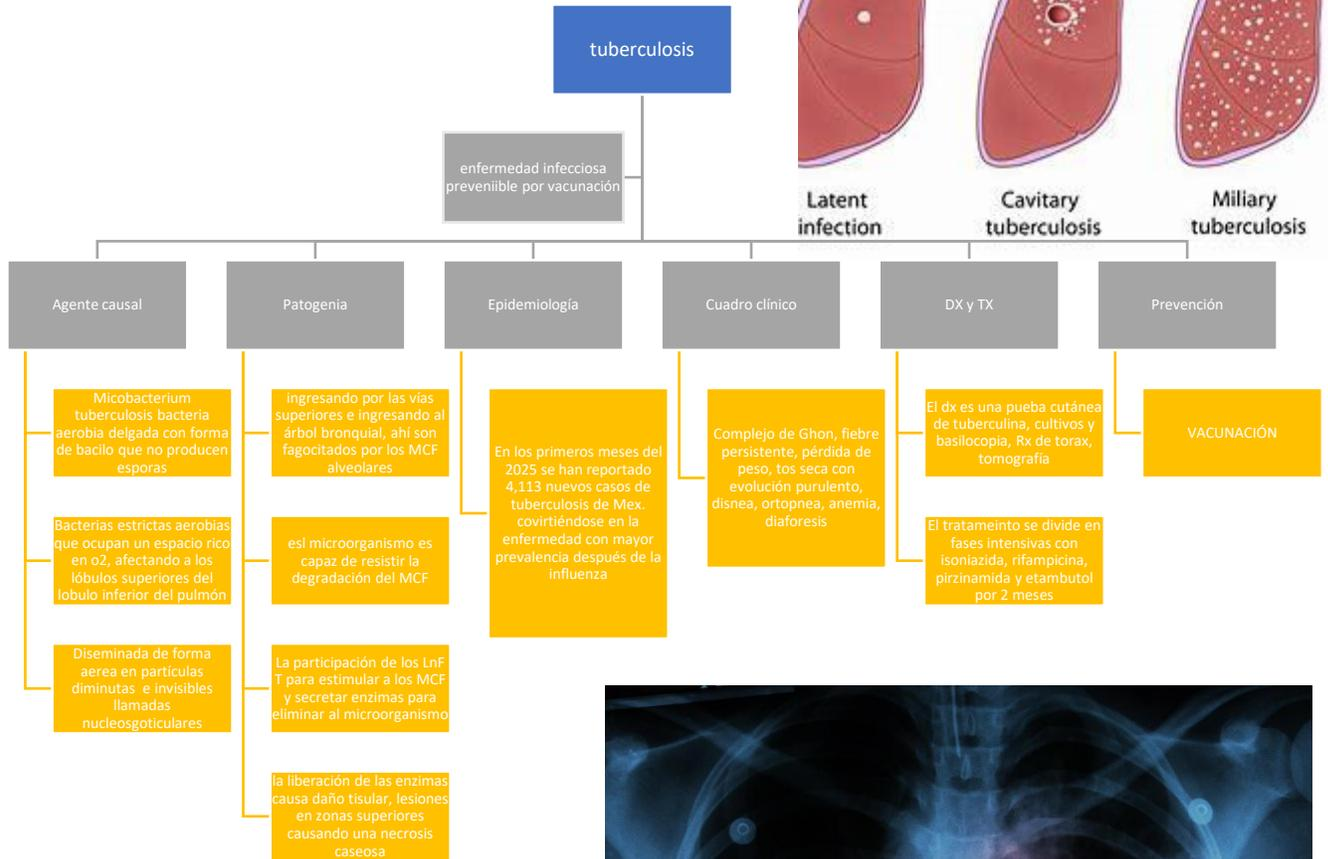

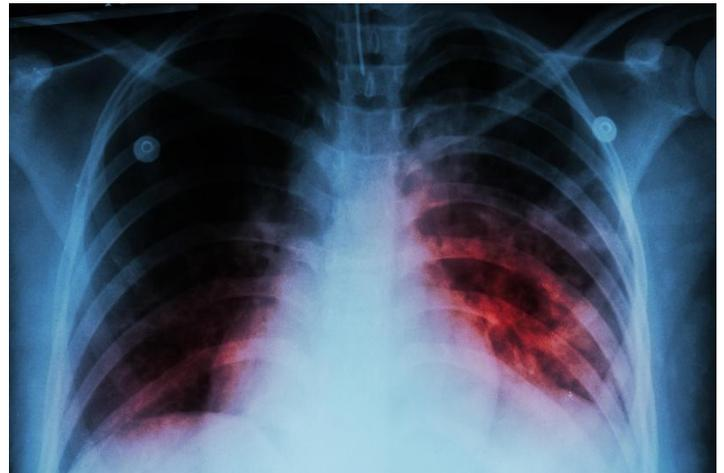

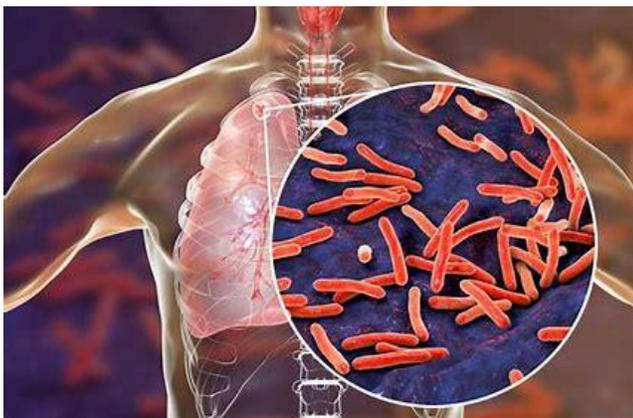

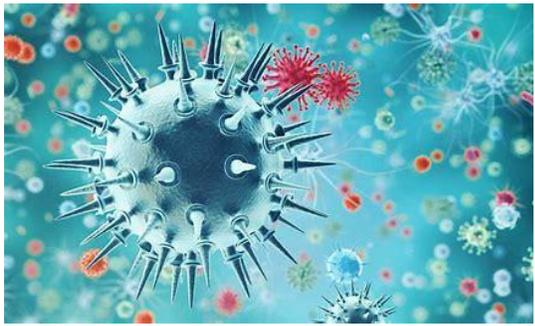

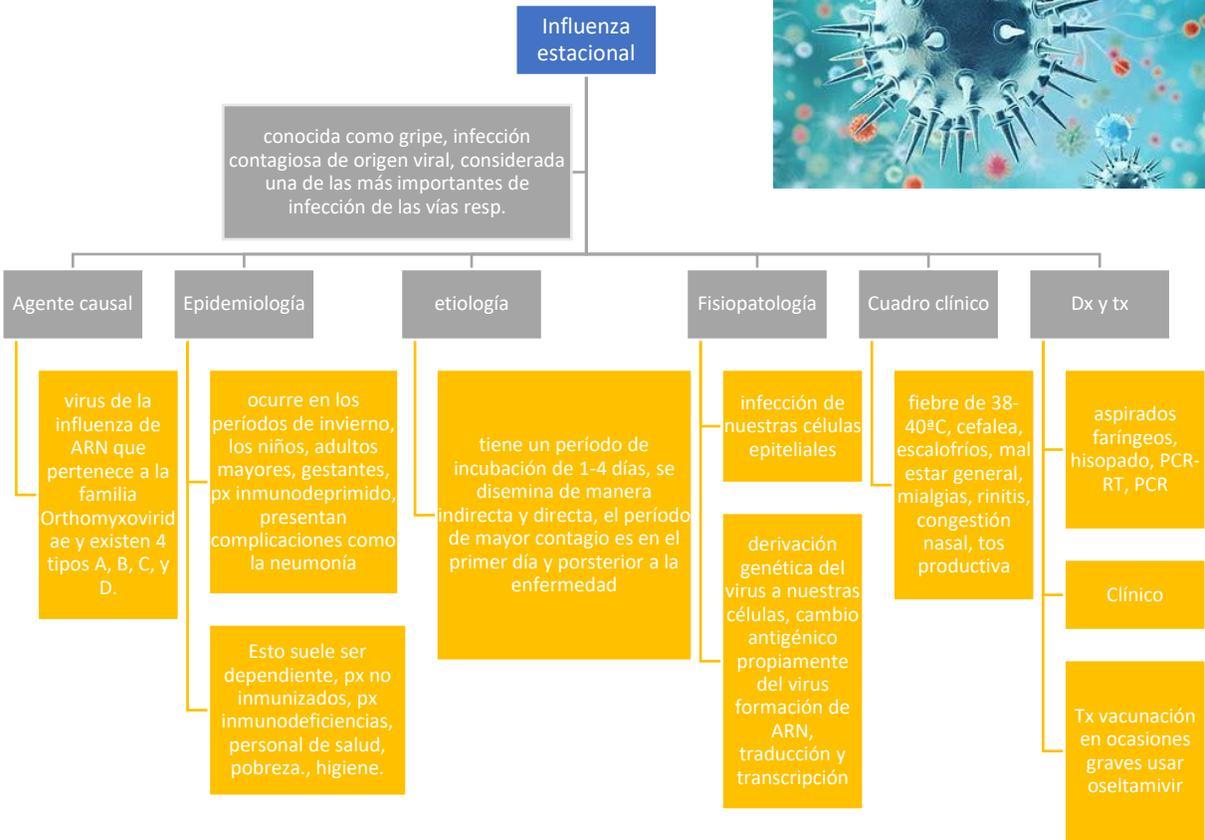

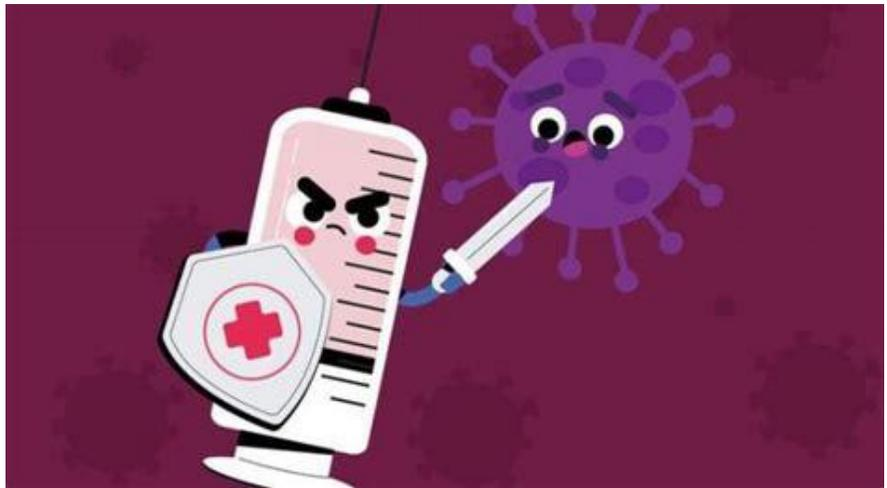

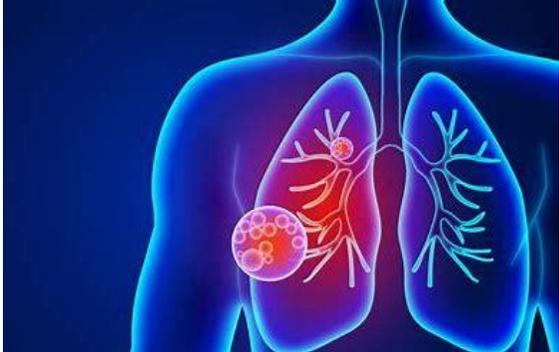

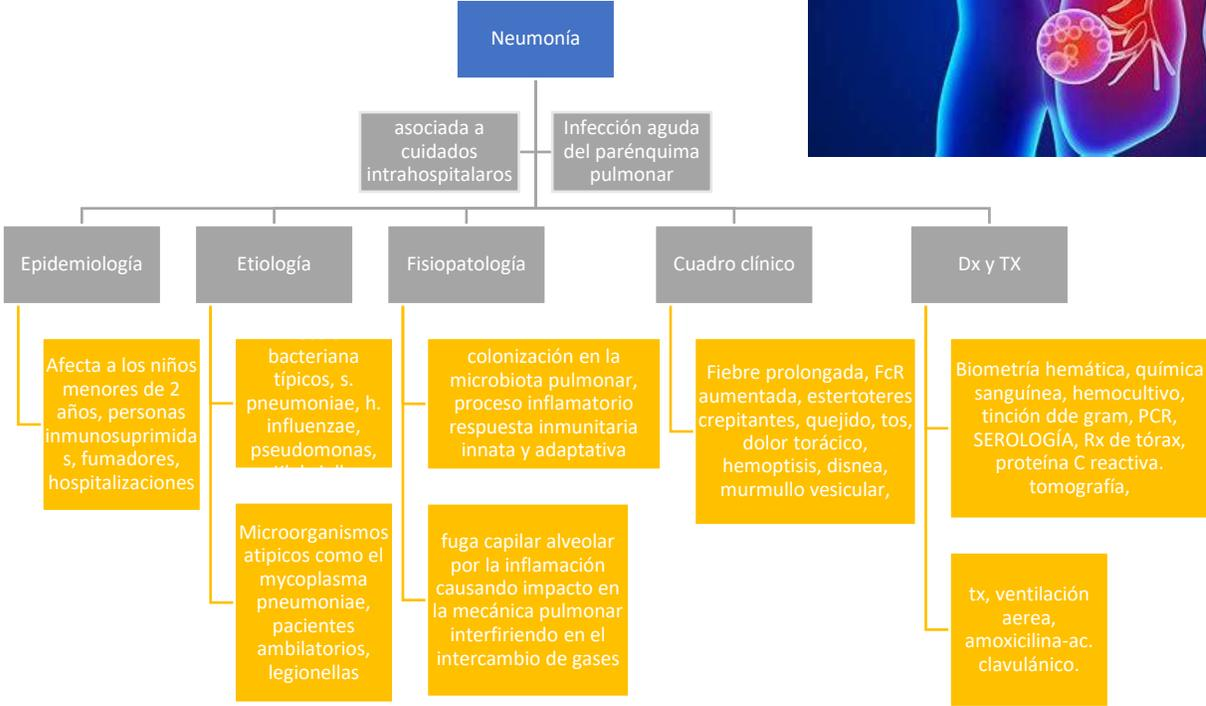

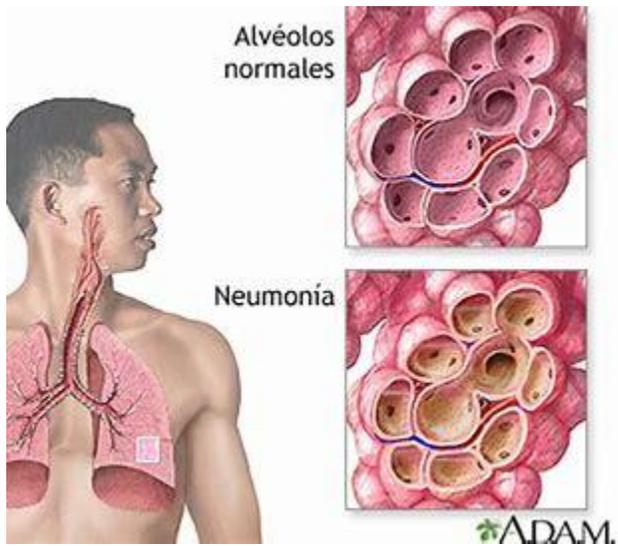

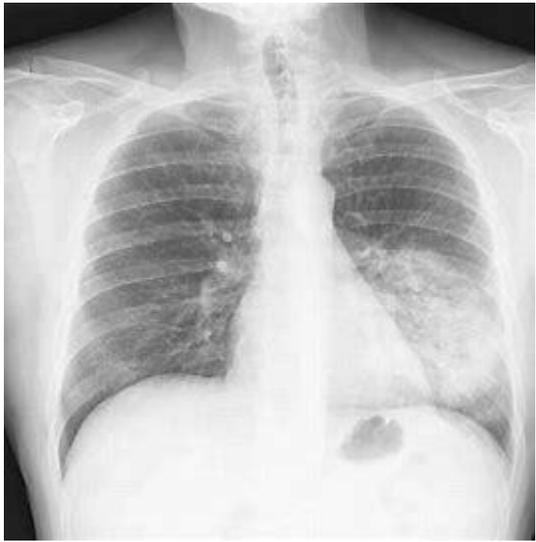

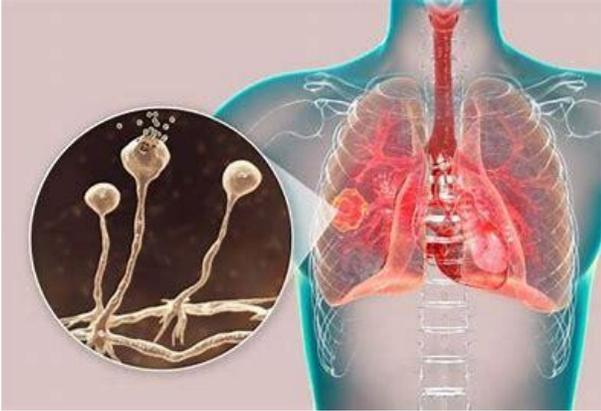

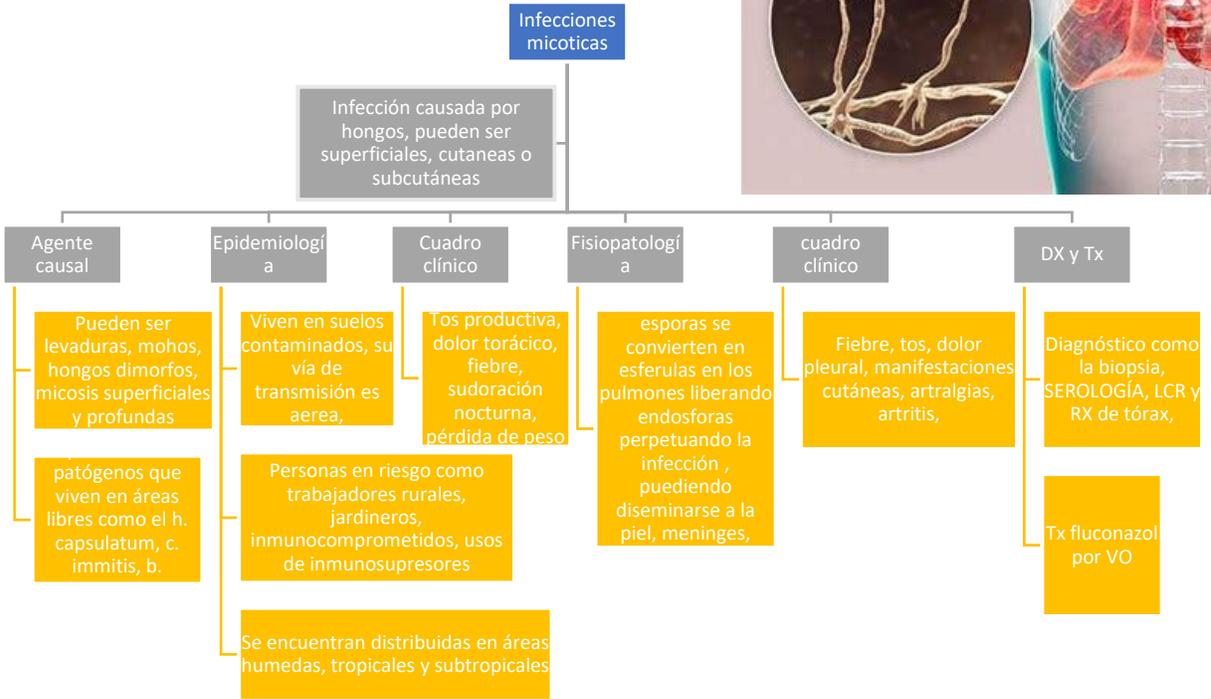

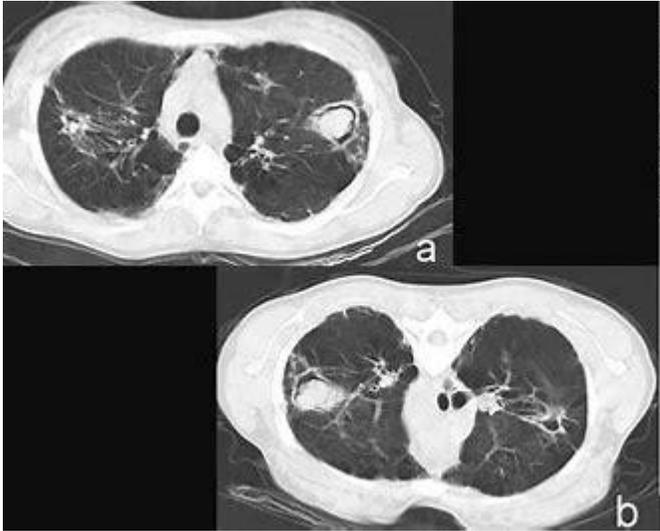

Fig. 8. TC de torax muestra un aspergila móvil dentro de la cavidad pulmonar obtenido en posición supino (a) y prono que muestra un cambio en la posición aspergiloma.





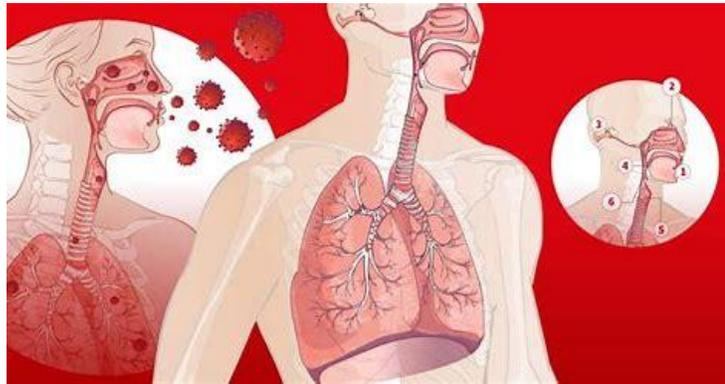

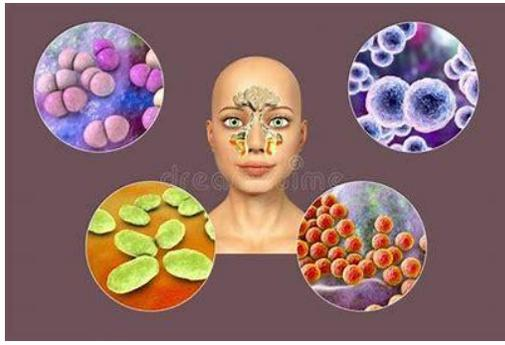

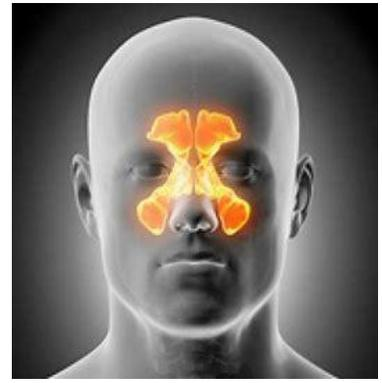

Rinosinusitis

inflam.SPN'S mantienen la comunicación en la cavidad nasal

Frontal 2, maxilar 2, celdillas 3-15, esfenoides 1.

