

FLASHCARDS.

**JOSE ENRIQUE
SANTIAGO LÓPEZ.**

2-D

FISIOPATOLOGIA.

Sw

21/05/2025.

Asma.

BRONQUIOLO
NORMAL



BRONQUIOLO
INFLAMADO



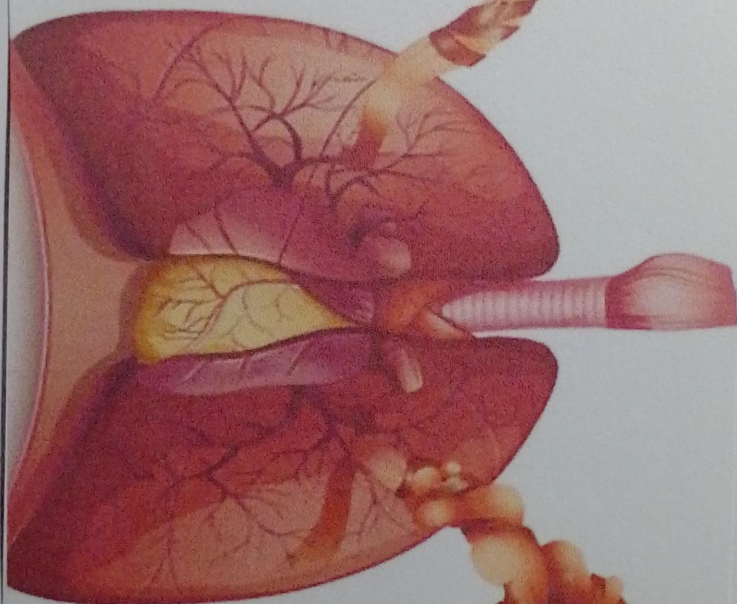

TEP.

Scap

