

ANATOMIA

ESQUEMA DE HUESOS

María Fernanda Miranda López
1-D
Dra. Lizbeth Anahi ruiz cordova

Femur



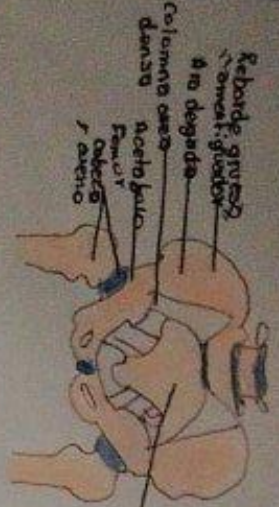

Hueso coxal



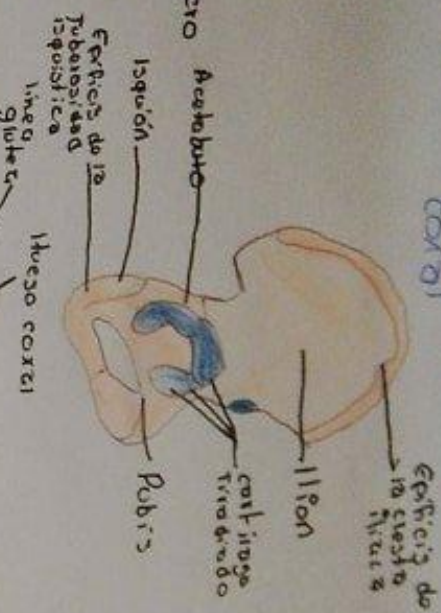

2 Fases



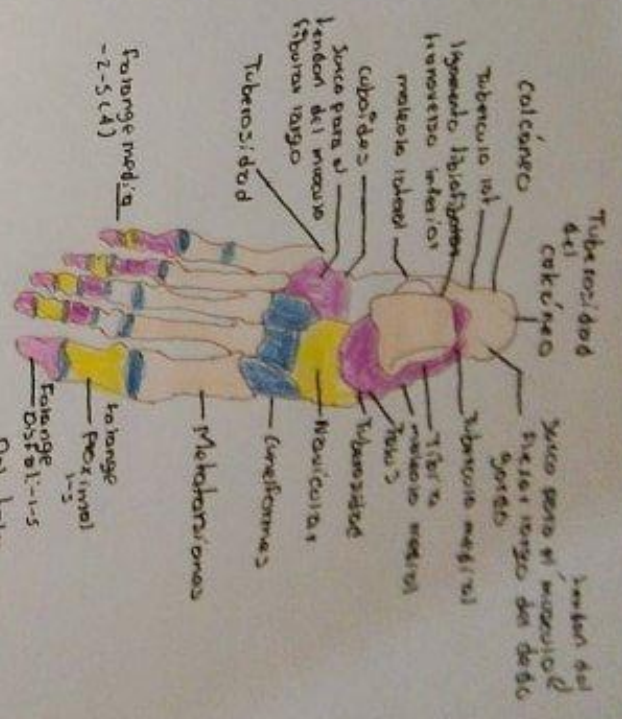

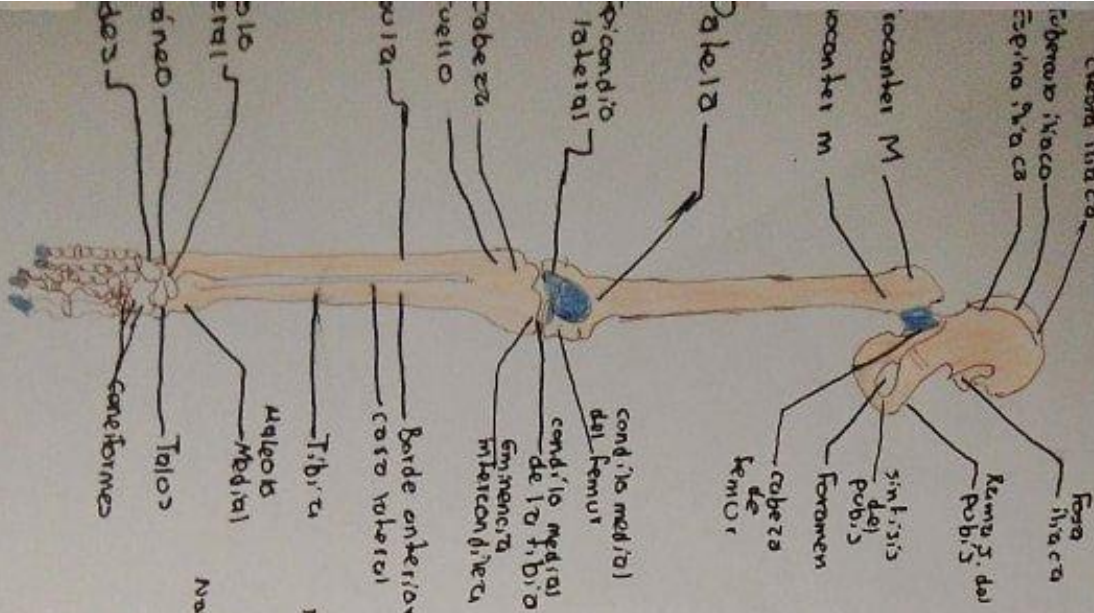

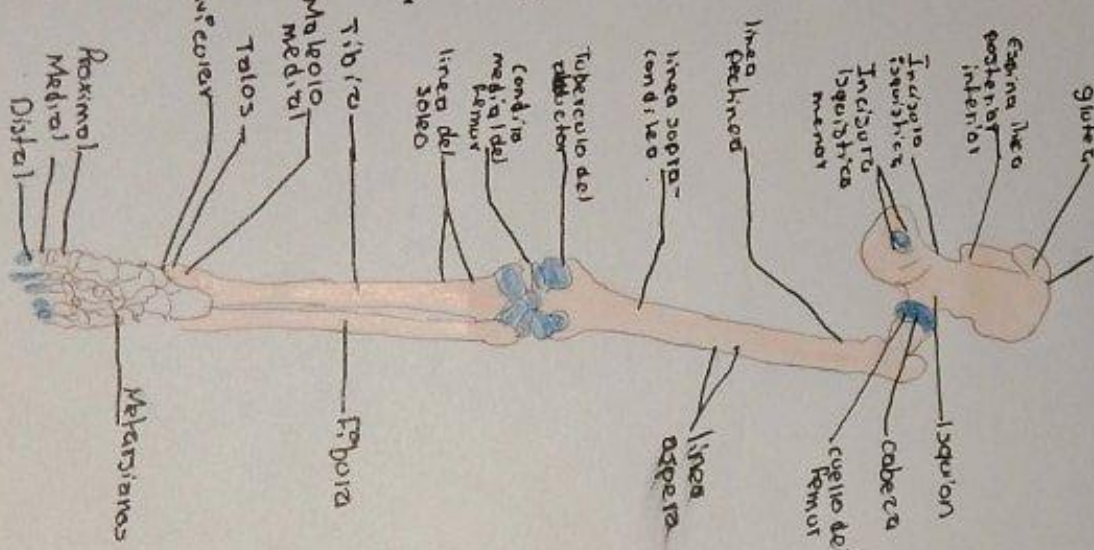

Miembro inferior

