



Mi Universidad

Dulce María Hernández Espinosa

Parcial 3

Morfología

Rosvani Margine Morales Irecta

Medicina

I semestre grupo B

Comitán de Domínguez, Chiapas a 16 de noviembre del 2023

Aparato digestivo ALTO

Boca



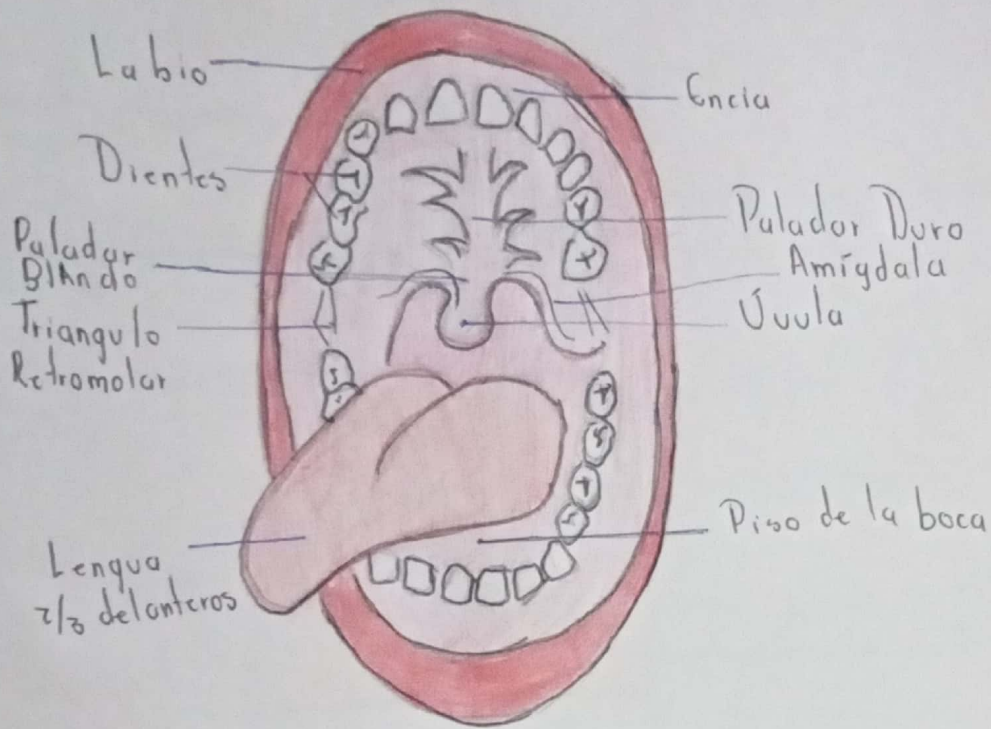

Faringe

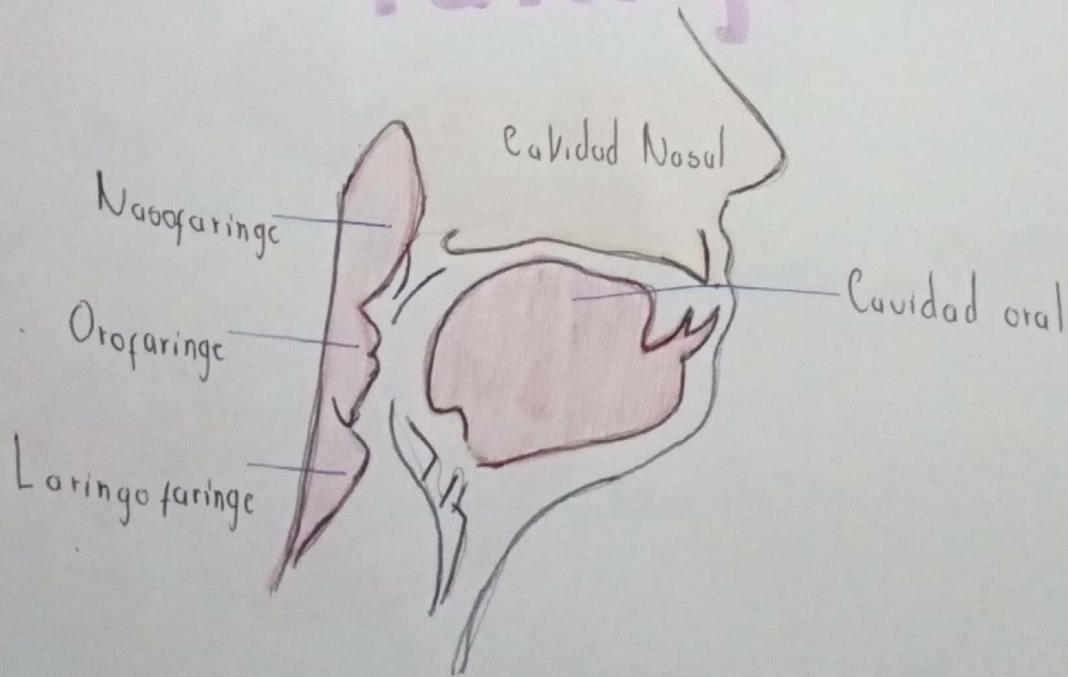

Esófago

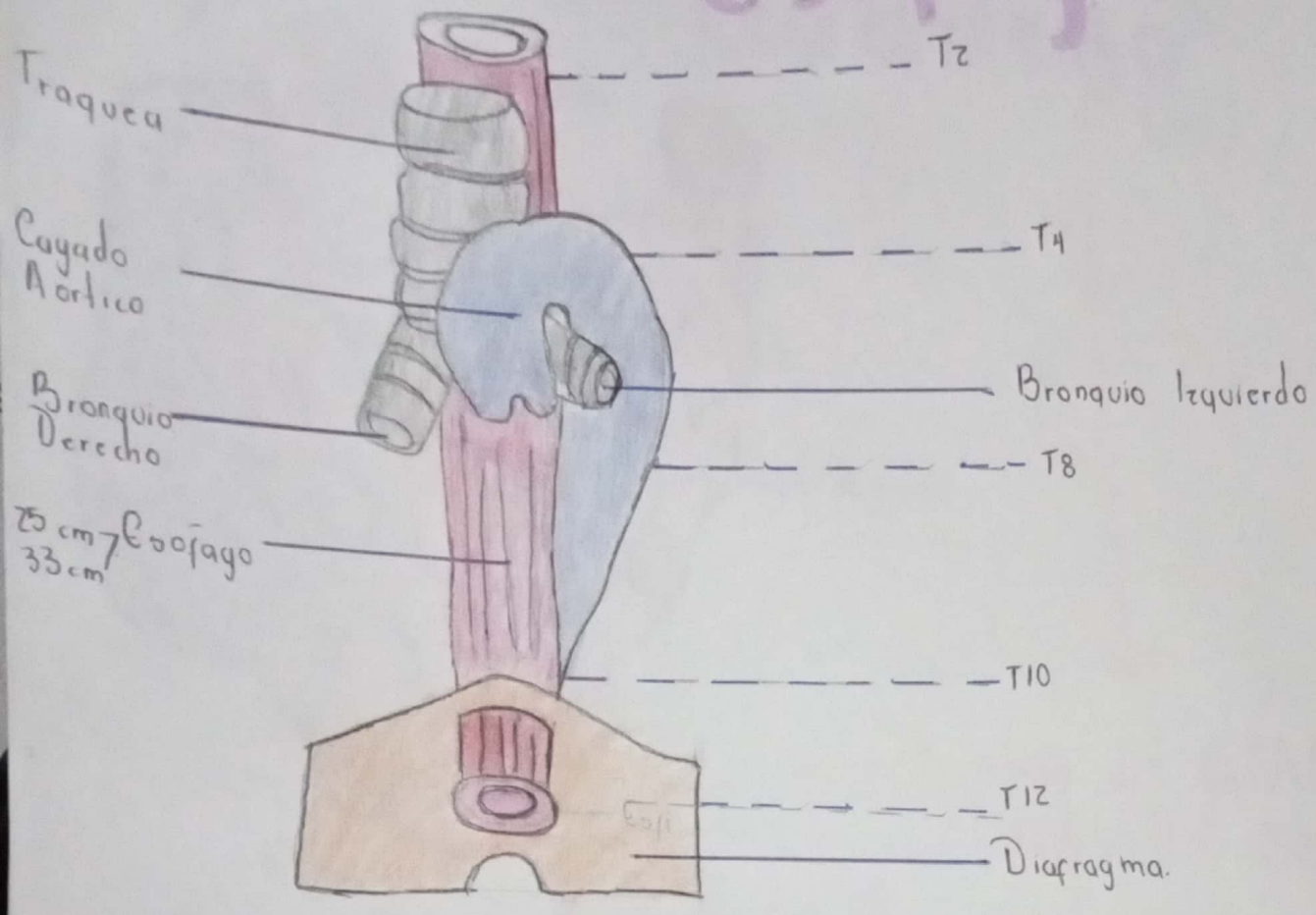

Estómago

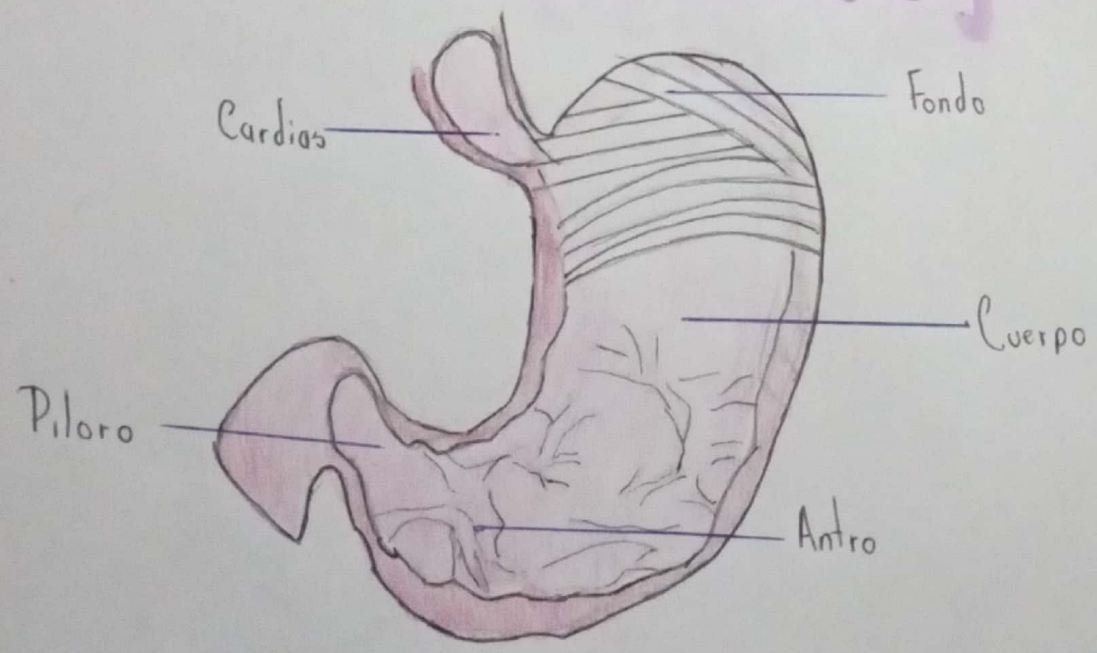

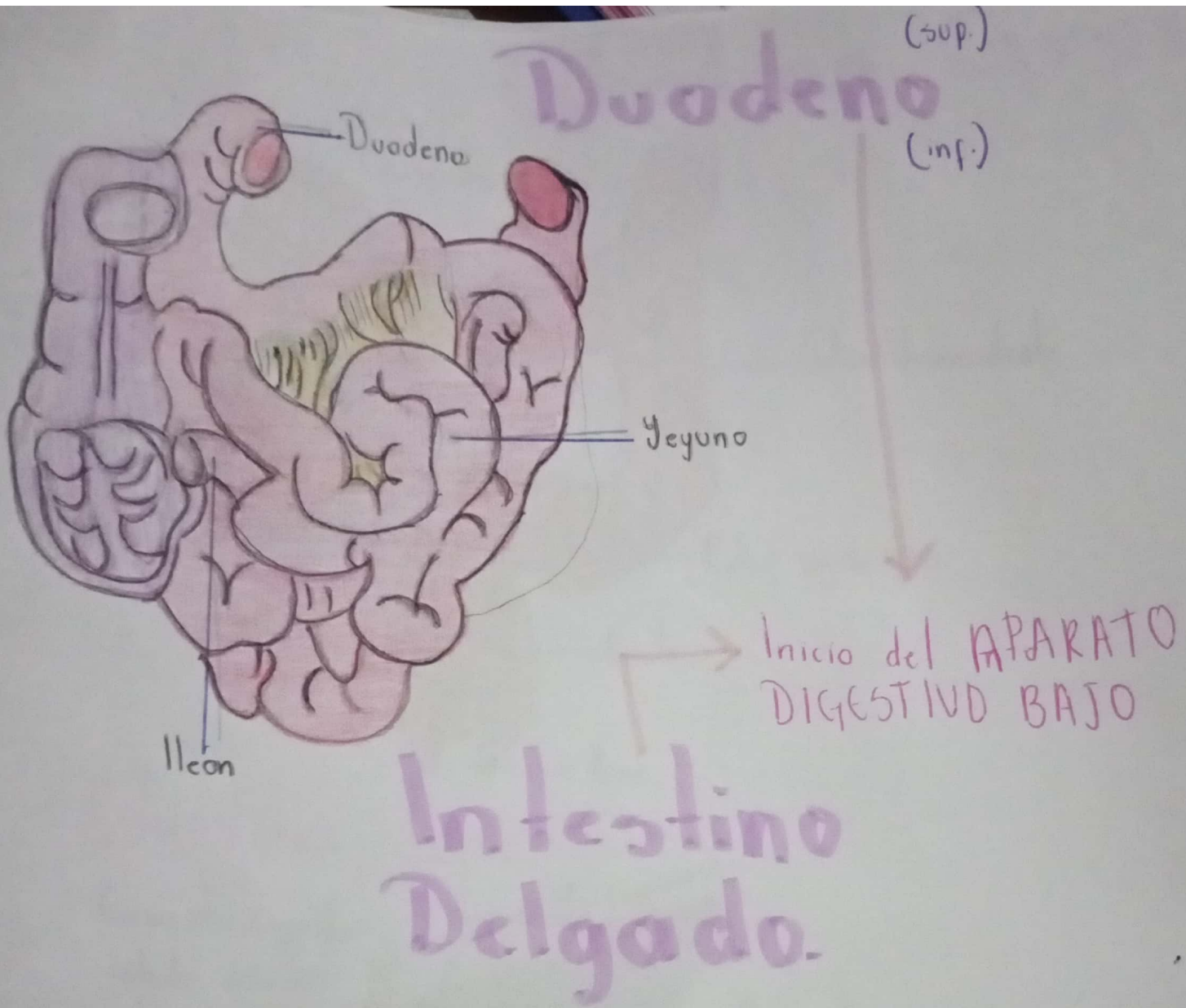

Intestino Grueso

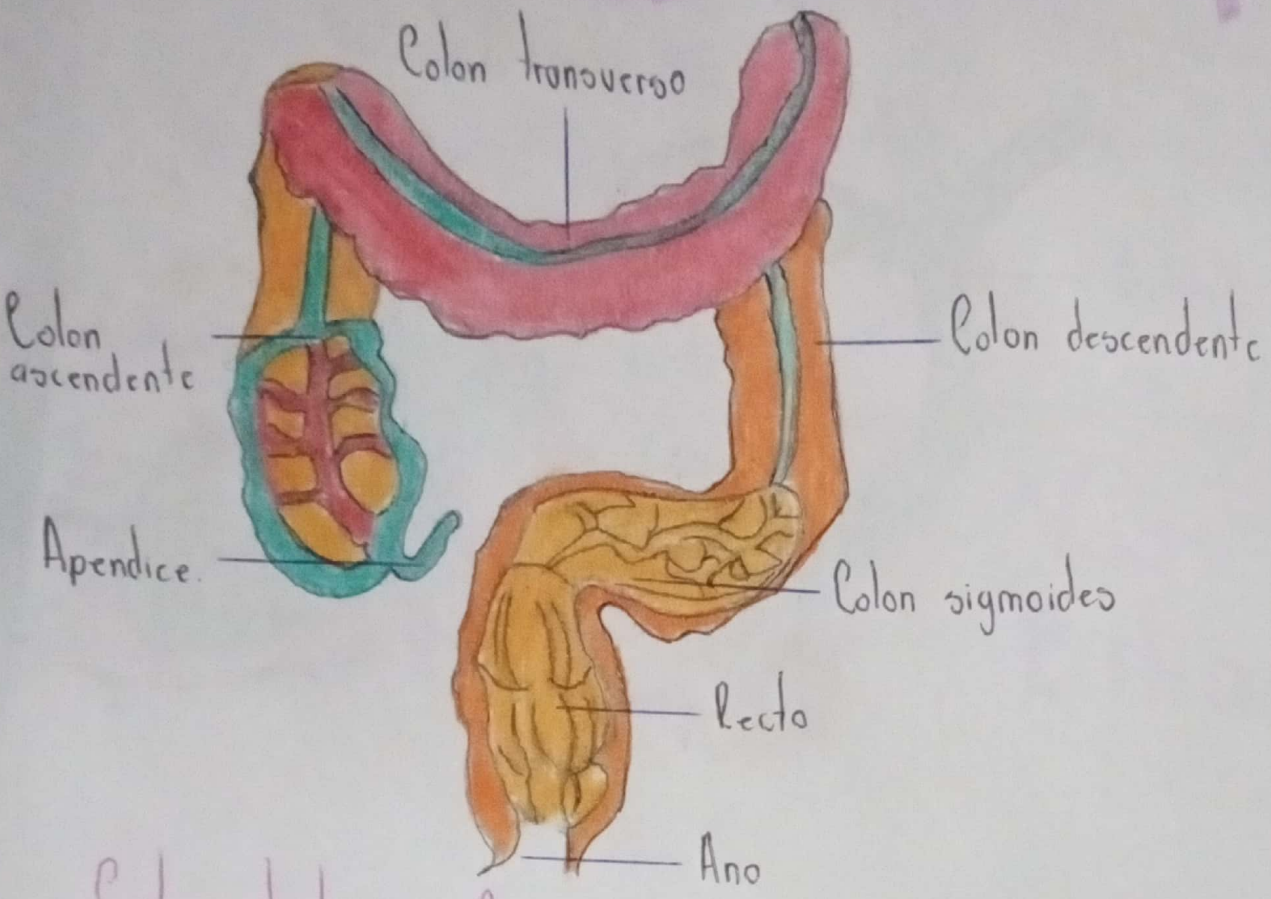

Glandulas Anexas



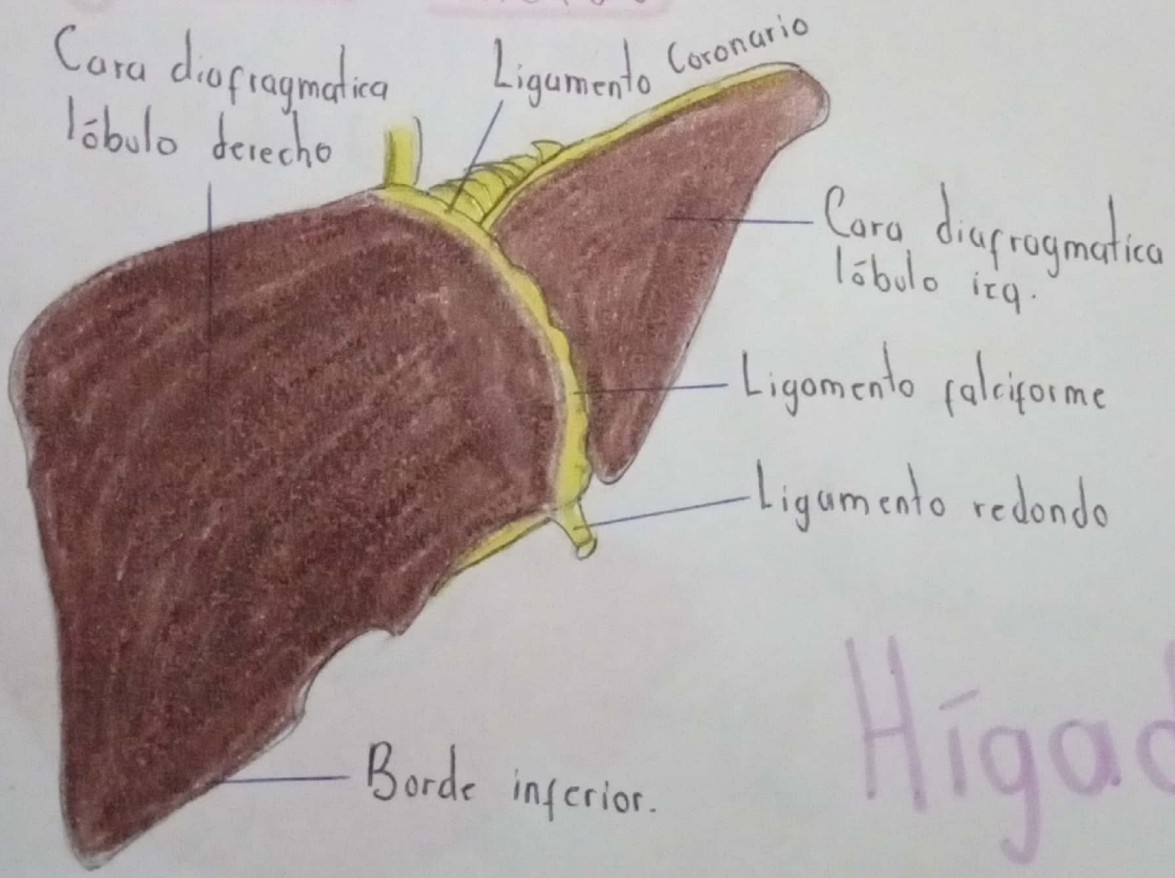

Higado

Vesícula Biliar



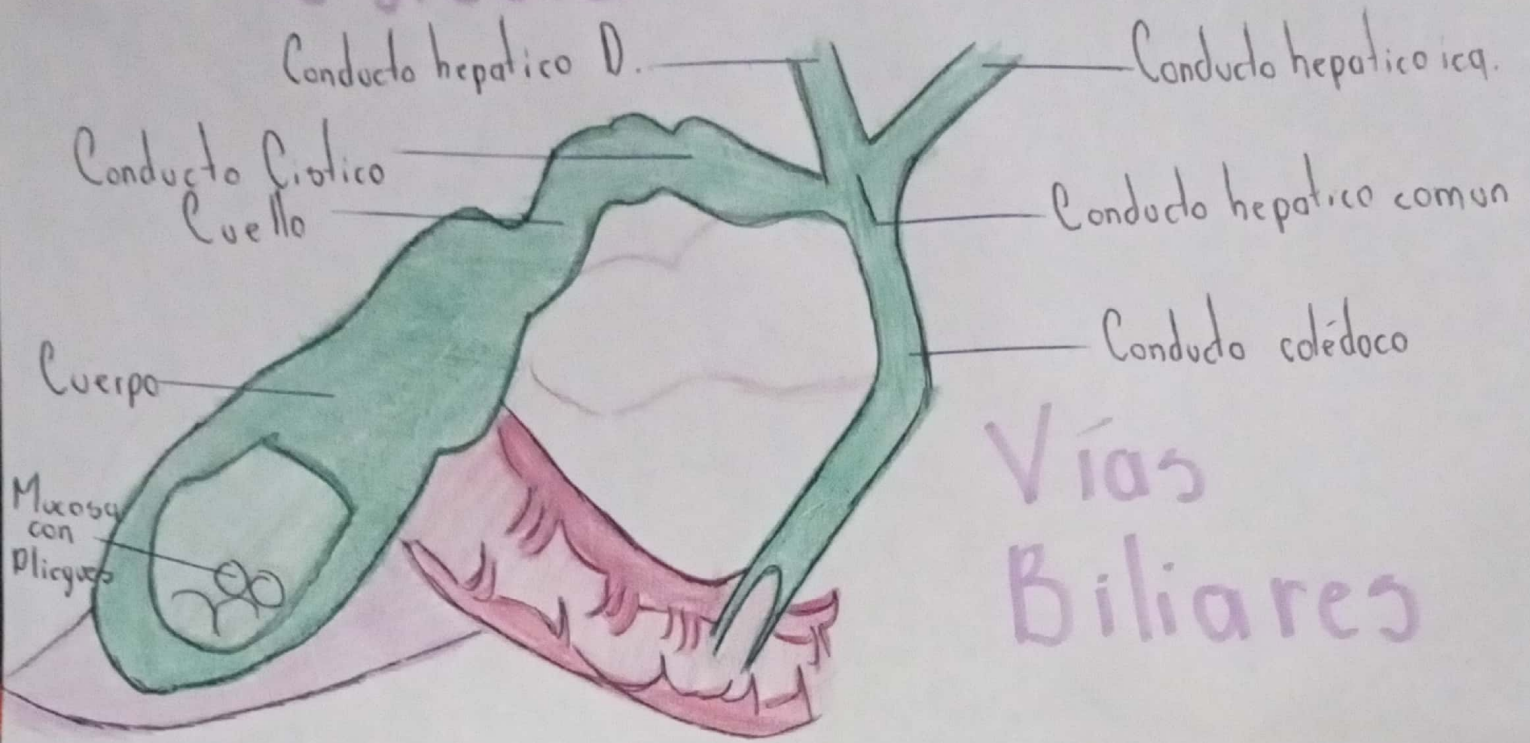

Vías Biliares

Páncreas.

