



# UDRS

## Mi Universidad

*Mariana Sarahi Espinosa Pérez*

*Primer parcial*

*Morfología.*

*Dr. Rosvani Margine Morales Irecta.*

*Medicina Humana*

*Primer semestre*

*Comitán de Domínguez, Chiapas a 17 de noviembre de 2023*

# CAVIDAD ORAL.



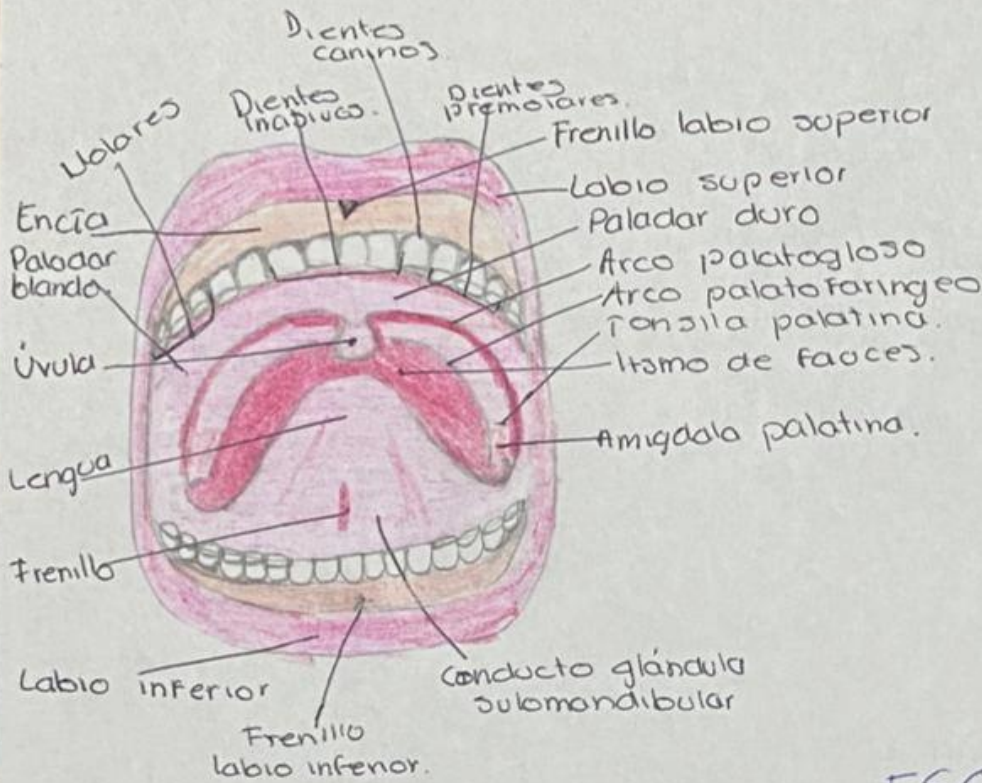

## ESOFAGO.



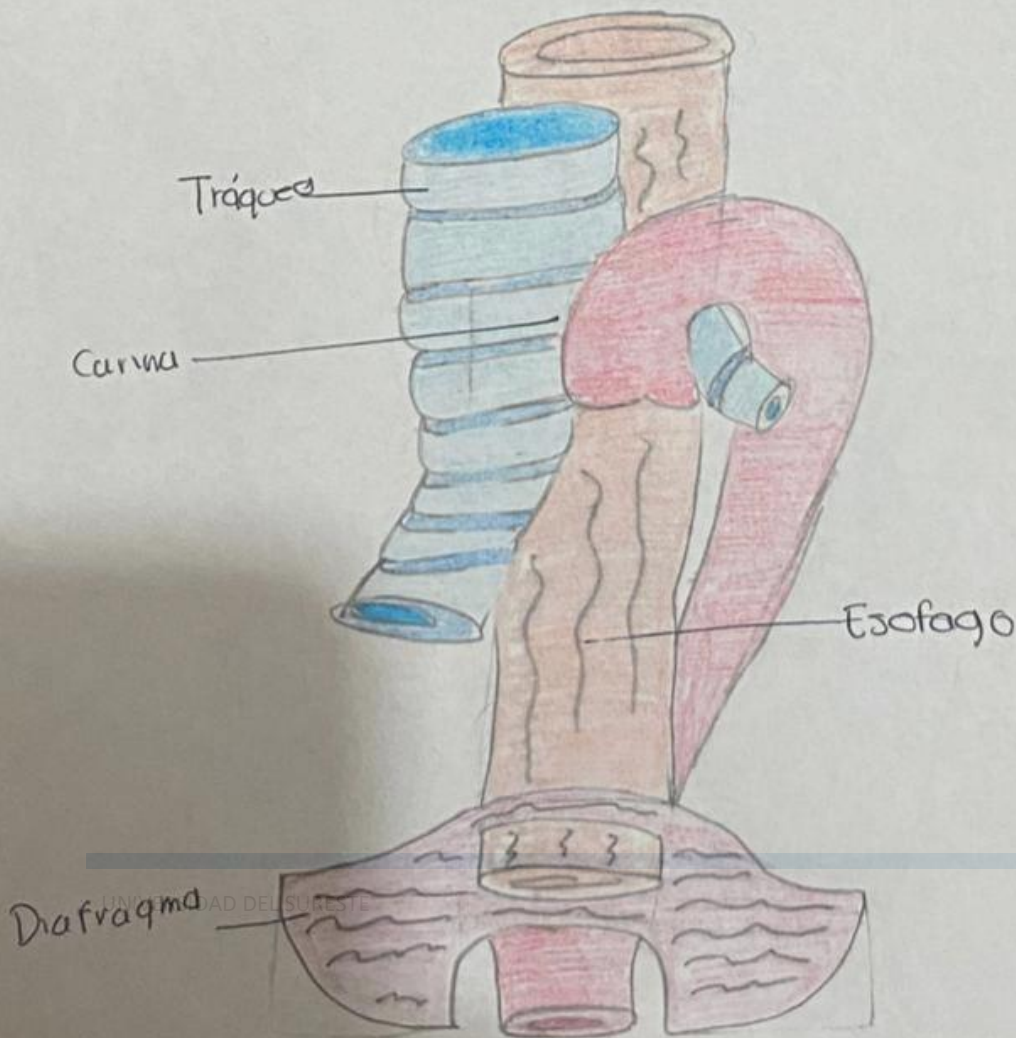

# OROFARINGE

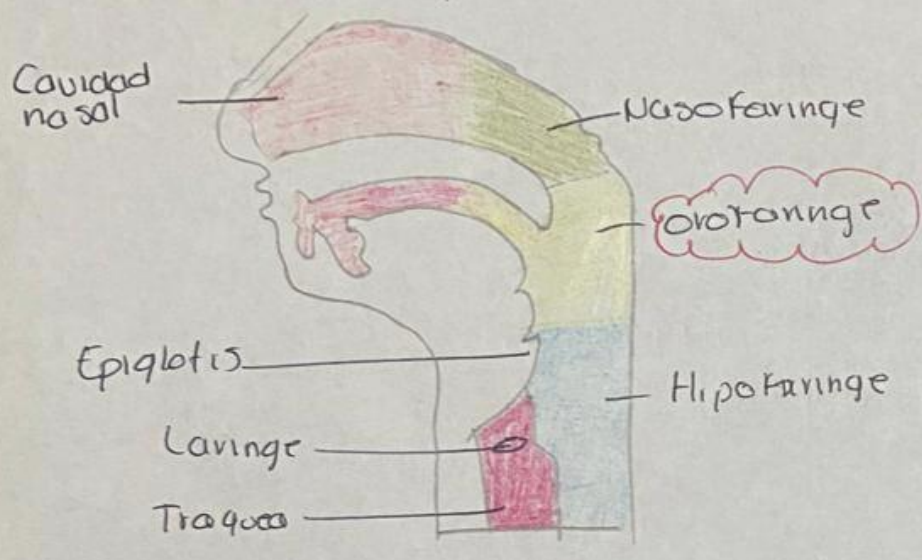

# ESTOMAGO.

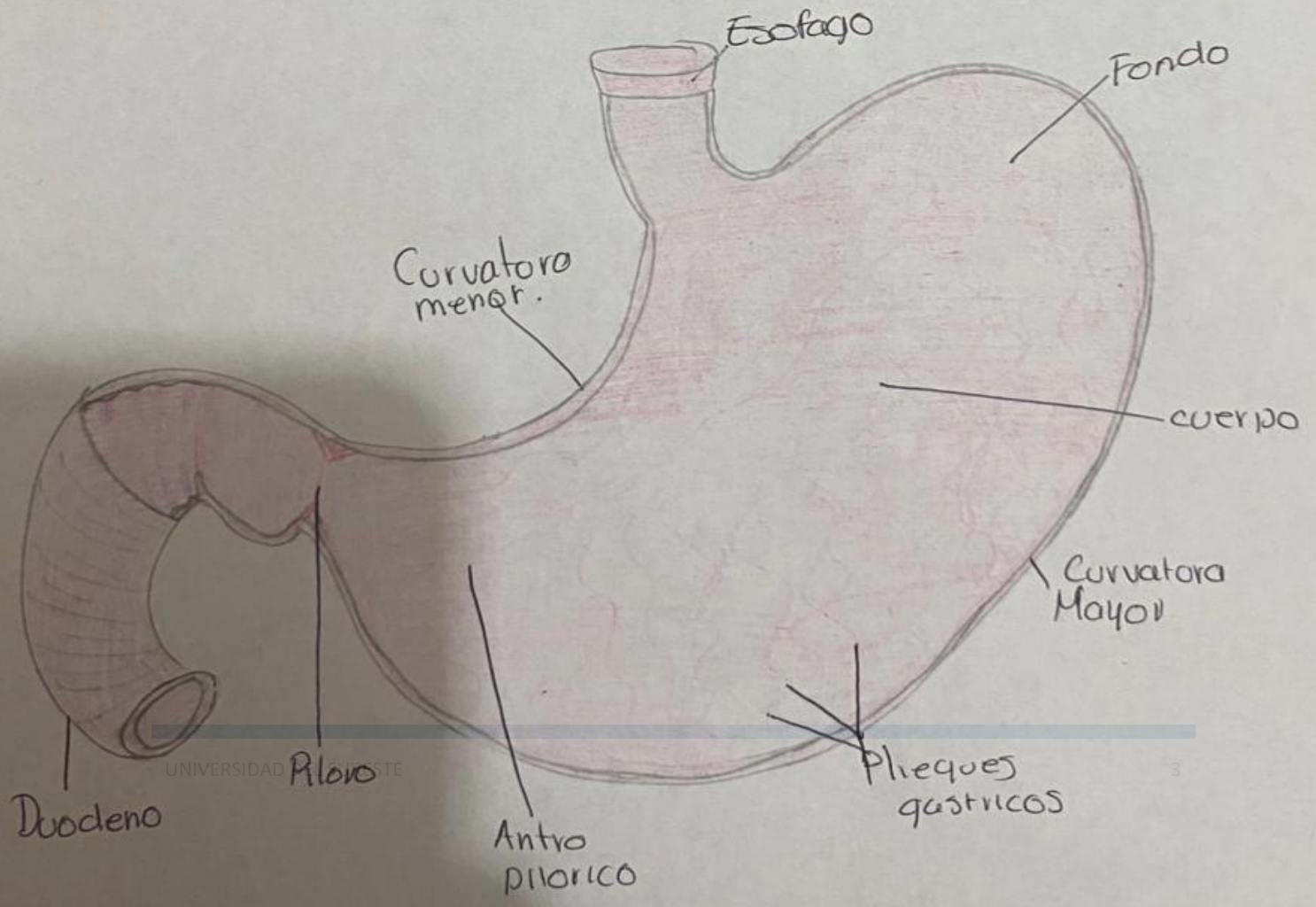

# Intestino Delgado.



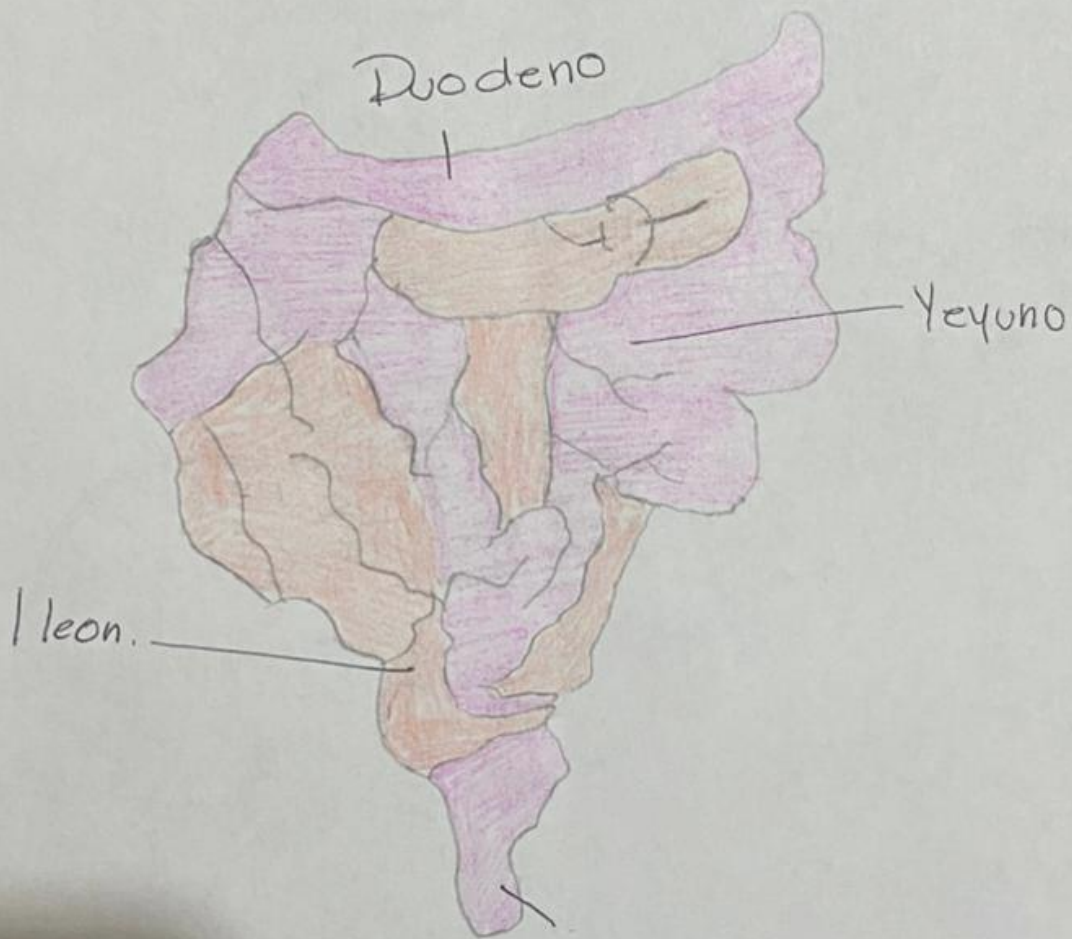

# Duodeno, Yeyuno e Íleon.

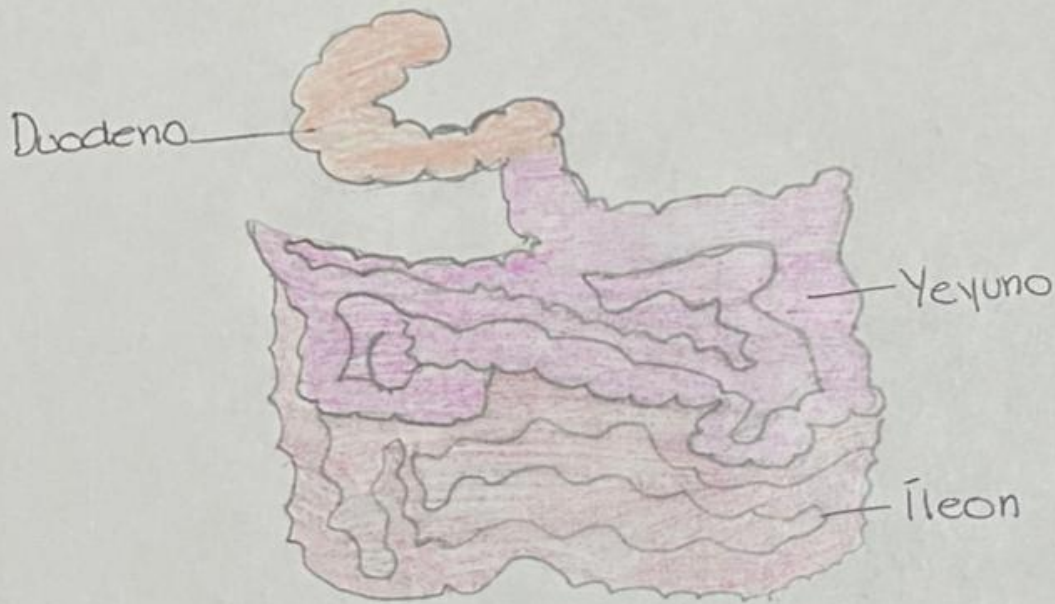

# Intestino grueso.





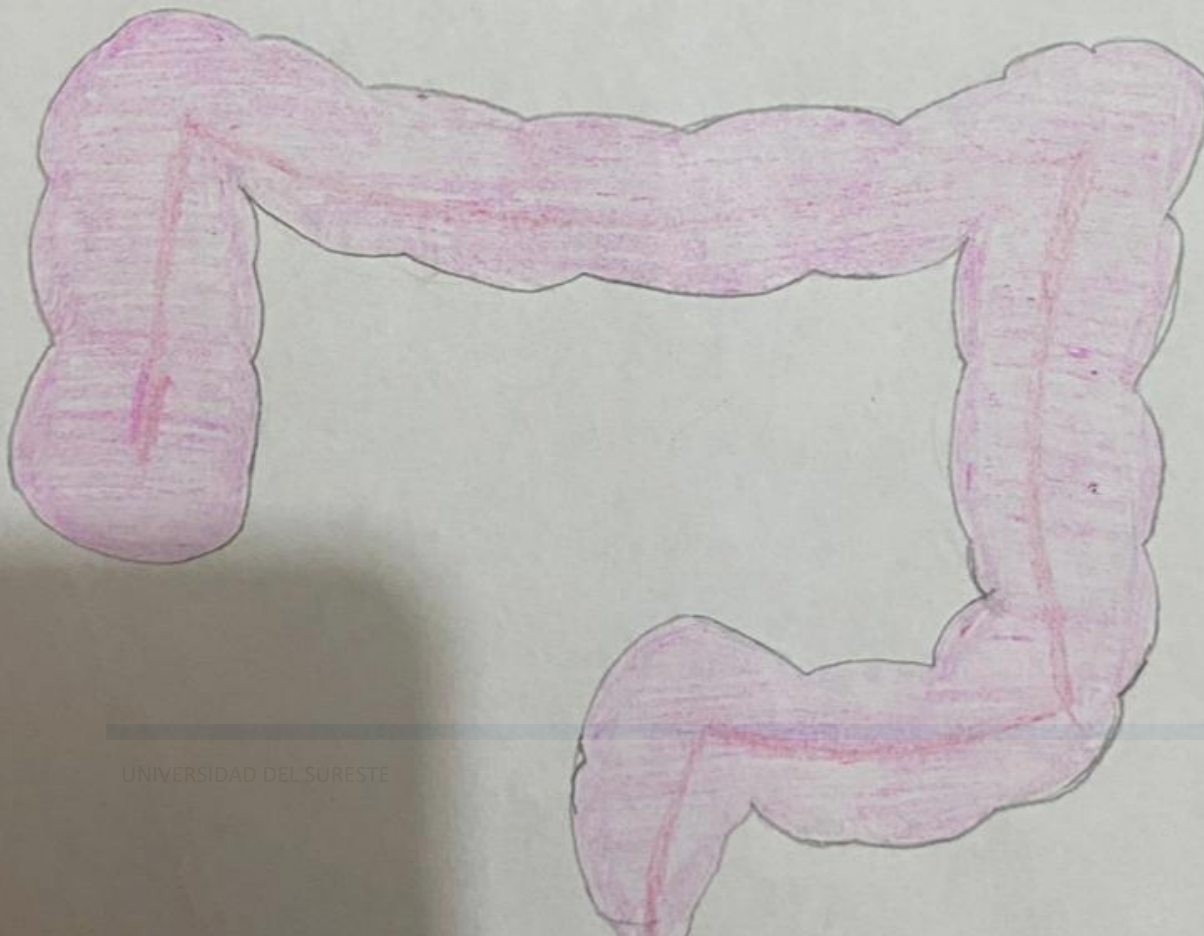

# Colon ascendente, transversal, descendente y sigmoides.



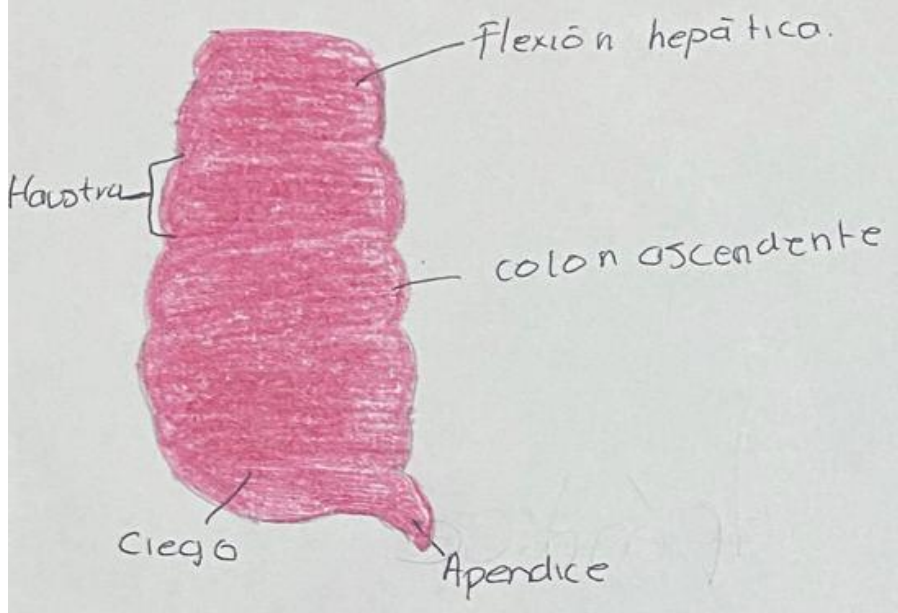

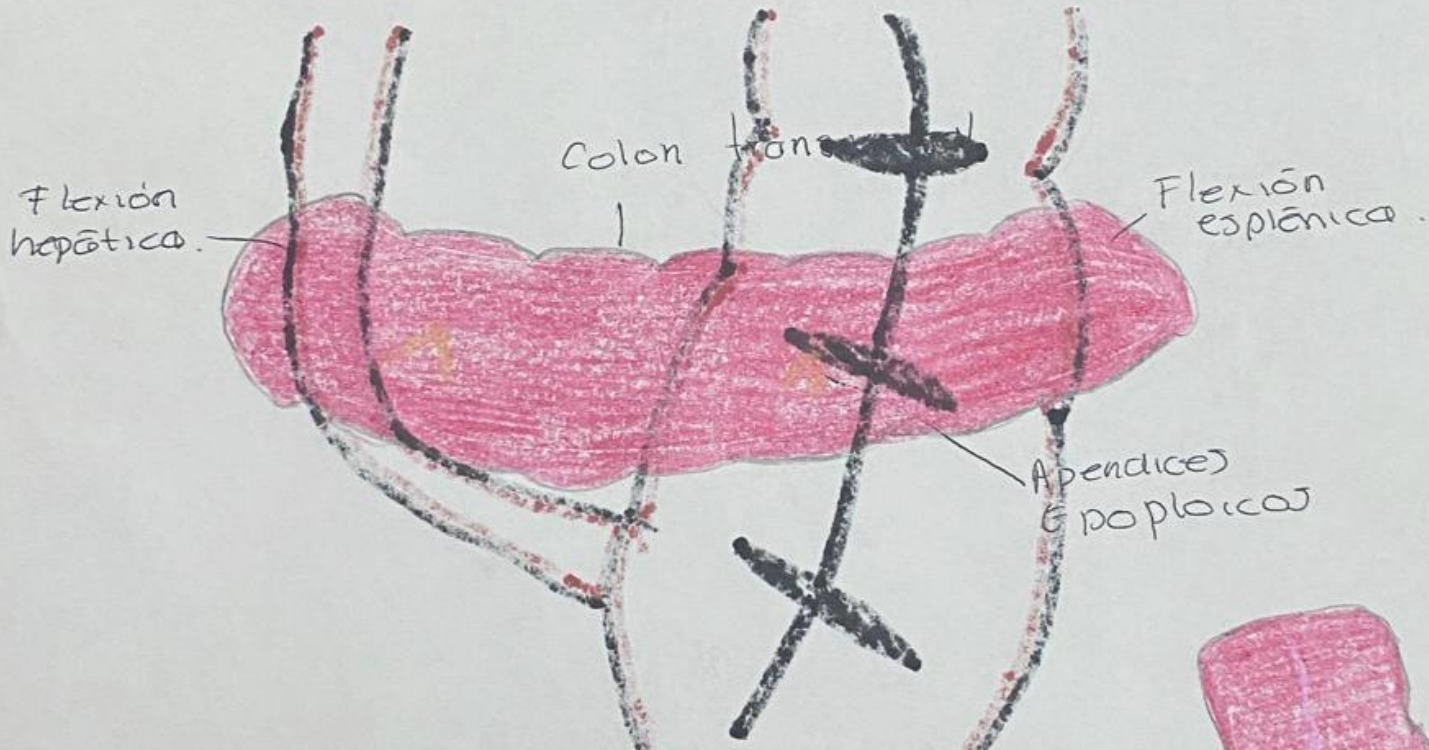

Recto.

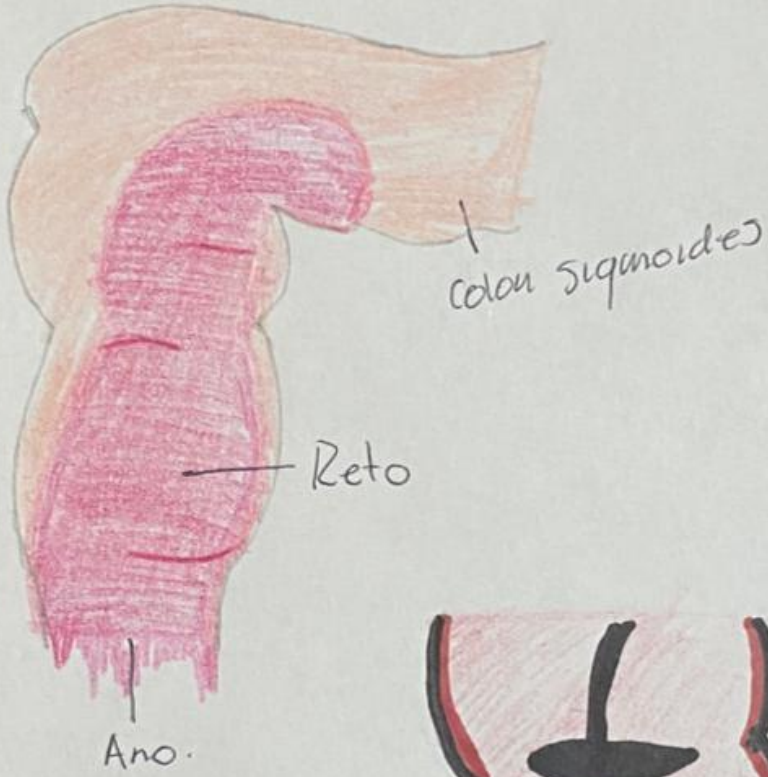

Apéndice

# HIGADO.



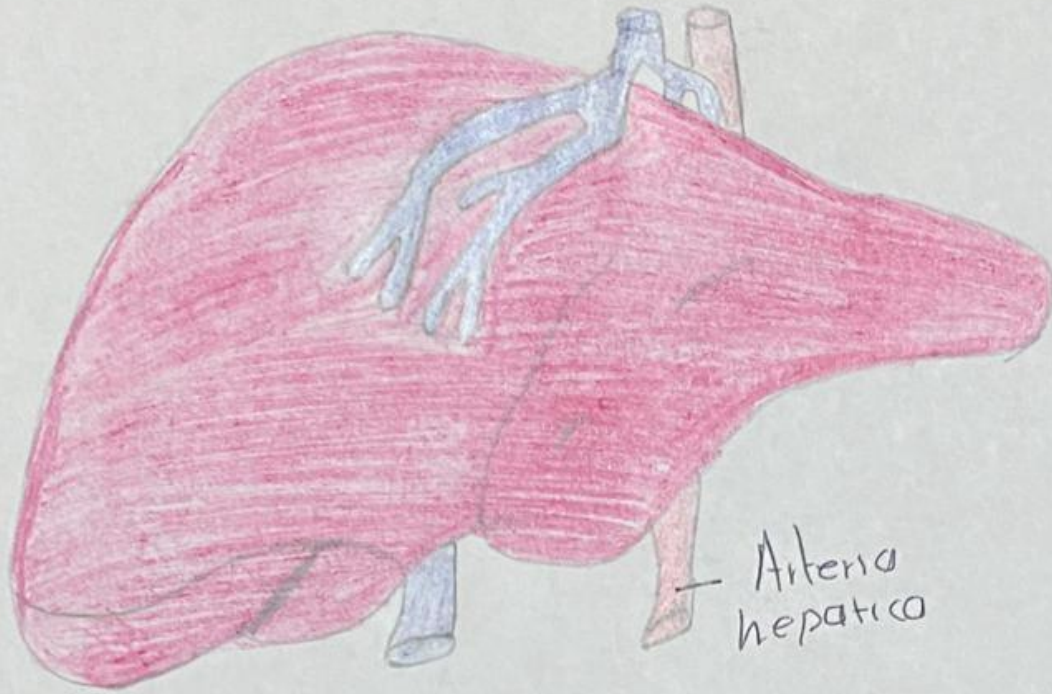

# PANCREAS.





- Diccionario de Cáncer del NCI. (s. f.). Instituto Nacional del Cáncer.  
<https://www.cancer.gov/espanol/publicaciones/diccionarios/diccionario-cancer/def/intestino-delgado>
- Intestino grueso: MedlinePlus Enciclopedia Médica Ilustración. (s. f.).  
[https://medlineplus.gov/spanish/ency/esp\\_imagepages/19220.htm](https://medlineplus.gov/spanish/ency/esp_imagepages/19220.htm)
- Rosell Puig, W. Dovale Bojas, C. Alvarez Torres, I.(2002). Morfología Humana 2, sistemas viscerales, circulatorio y nervioso.