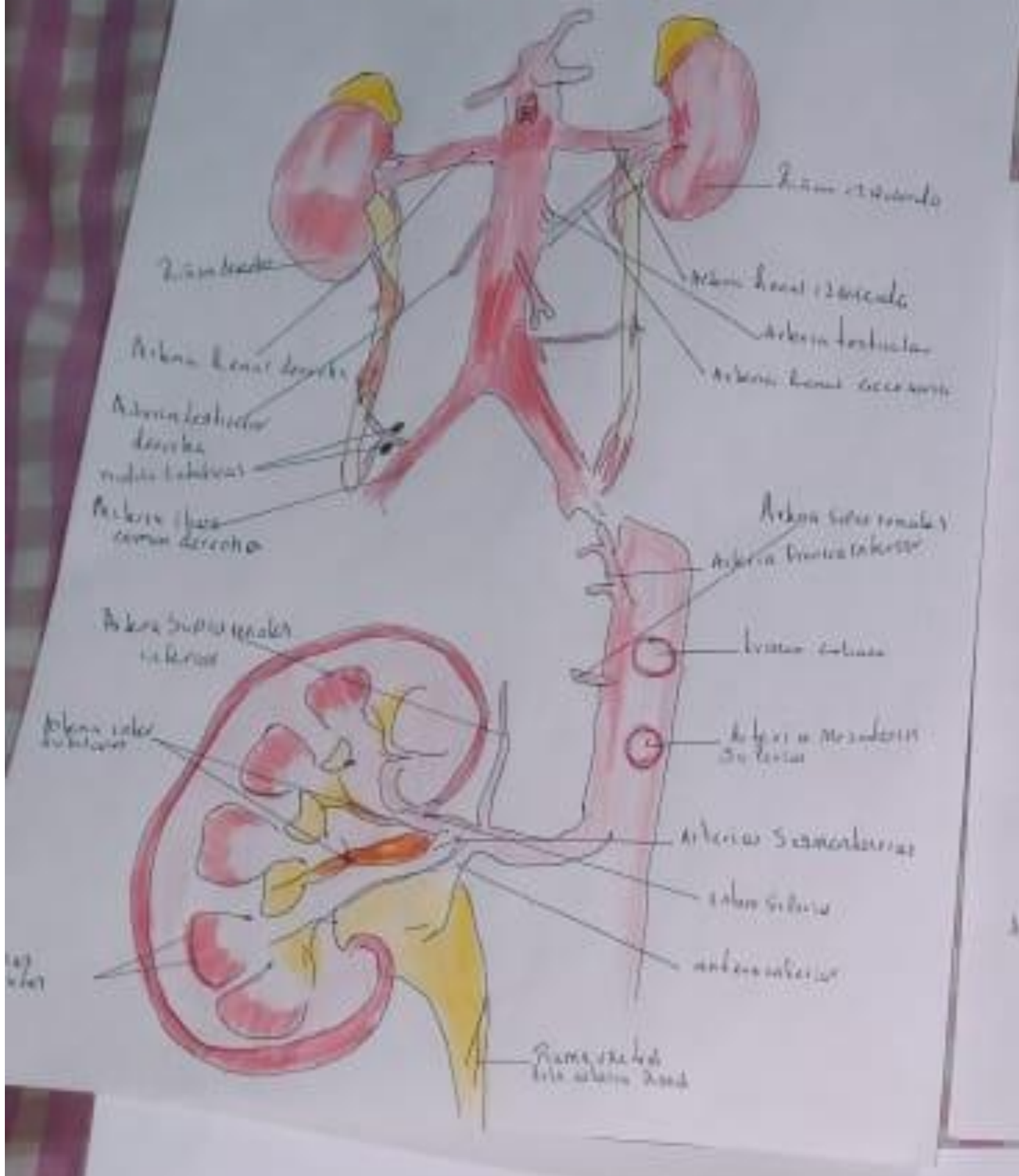
Arteria testicular
Arterias Segmentarias

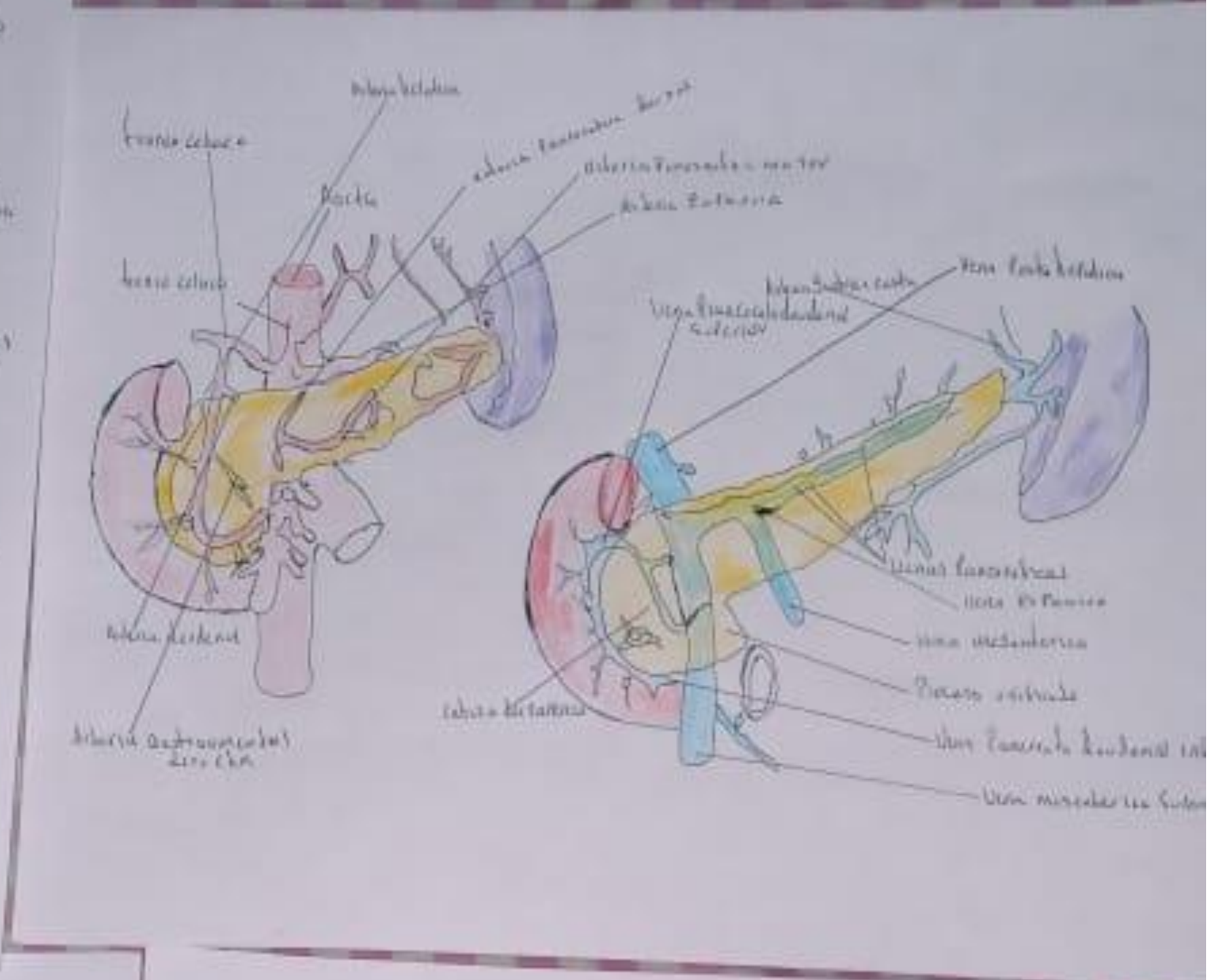
Tronco celiaco
Aorta
Vena Porta hepatica
Proceso uncinado

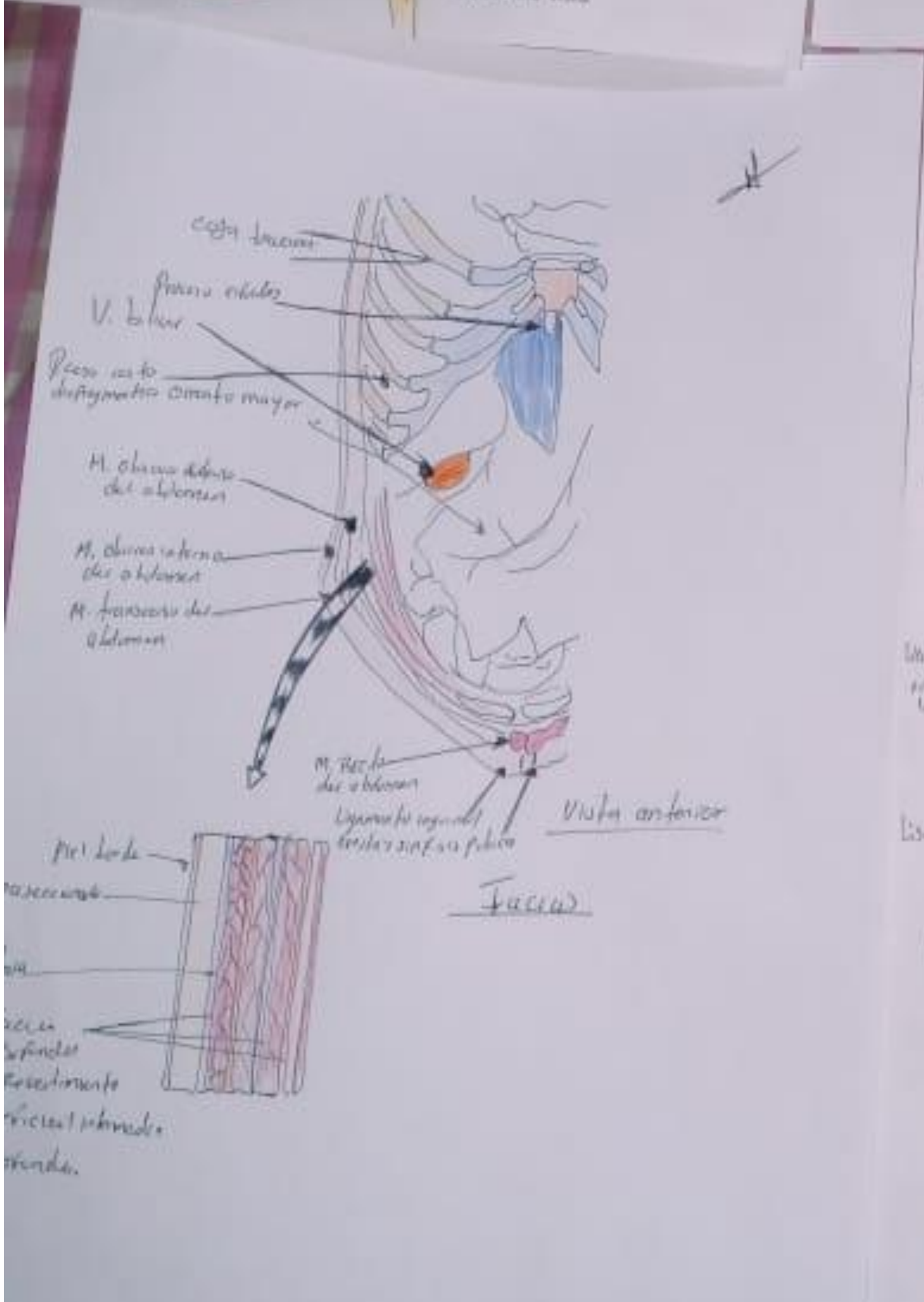
M. oblicuo externo del abdomen
M. oblicuo interno del abdomen
M. transverso del abdomen
M. Recto del abdomen
Vista anterior

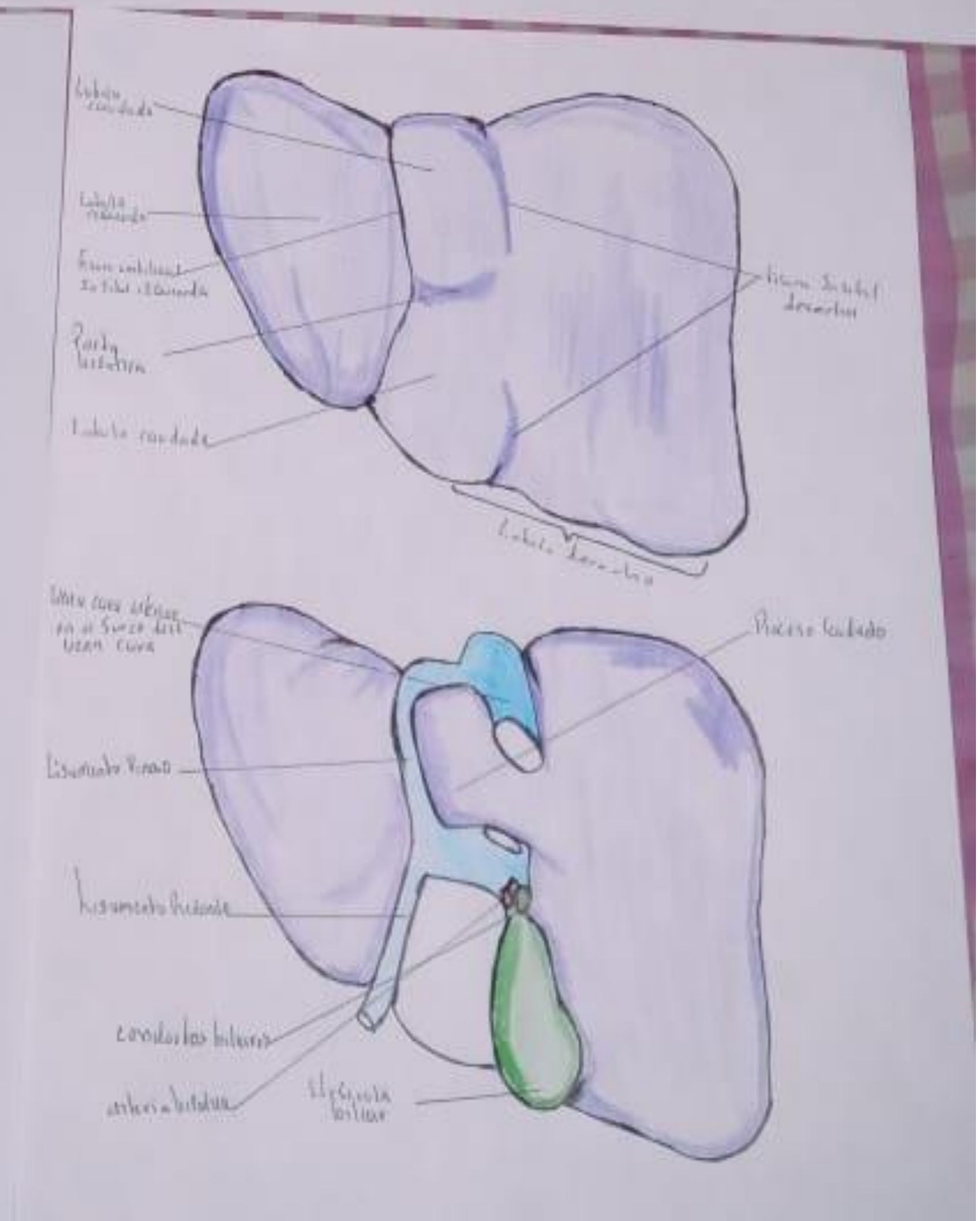
Lobulo caudado
Lobulo cuadrado
Lobulo derecho
Ligamento Redondo
Proceso Caudado
conductos biliares
arteria hepatica
Vesicula biliar