ANATOMIA NORMAL DEL TÓRAX



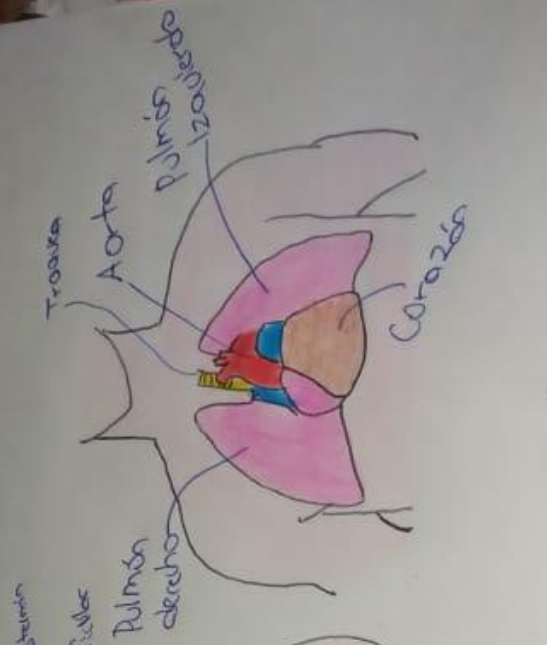

- Lucia Guadalupe Zaida Montefor
- Dr. Samuel Esai Forgas Feiro
- Imagenología



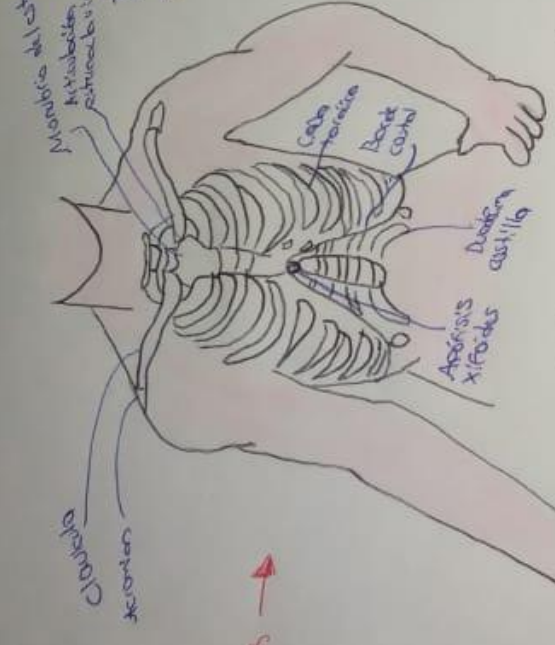

CAPA ANTERIOR →



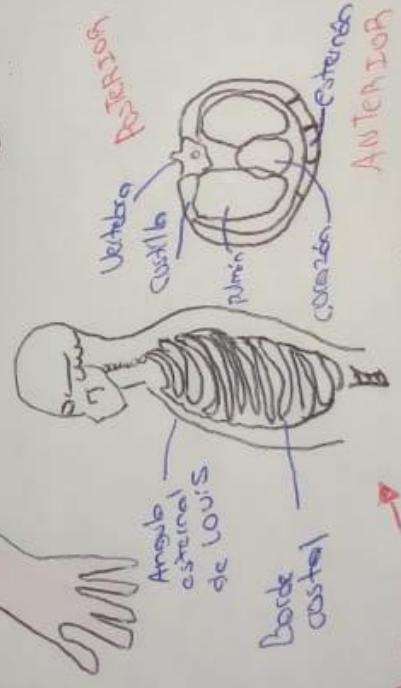

→ CAPA EXTERNA