Boca



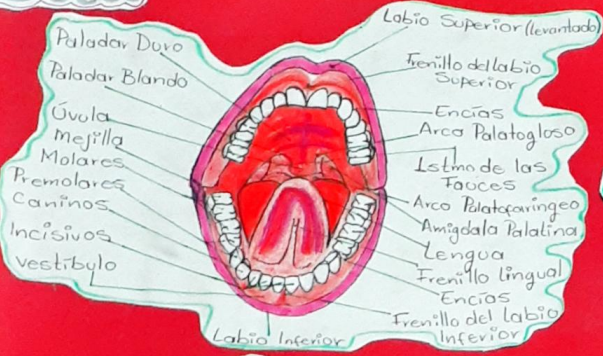

Glándulas Salivales



Faringe



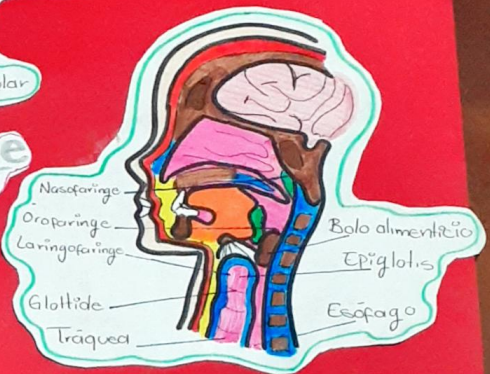

Estómago



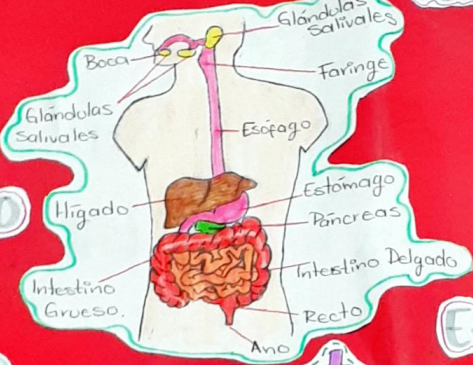

Esófago



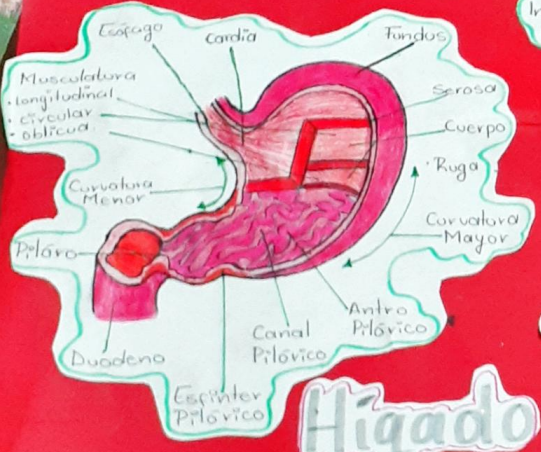

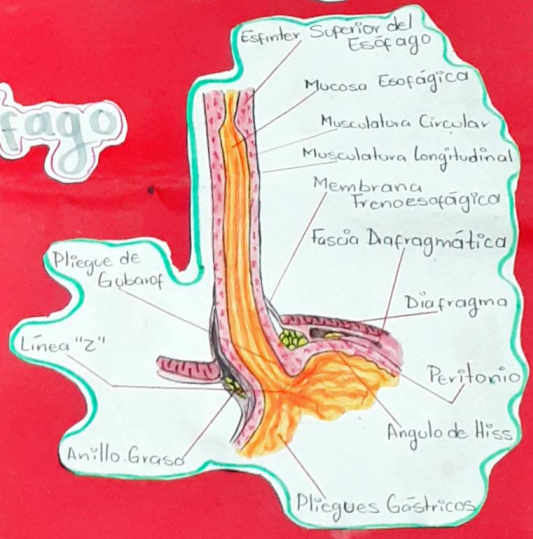

aparato digestivo



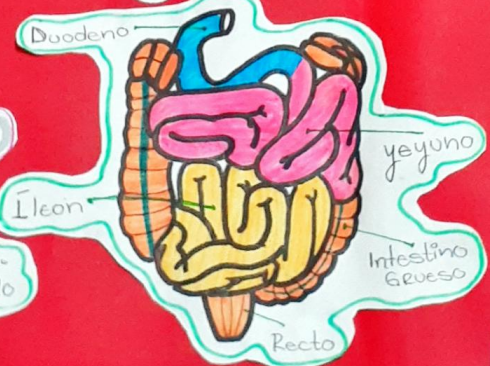

Hígado

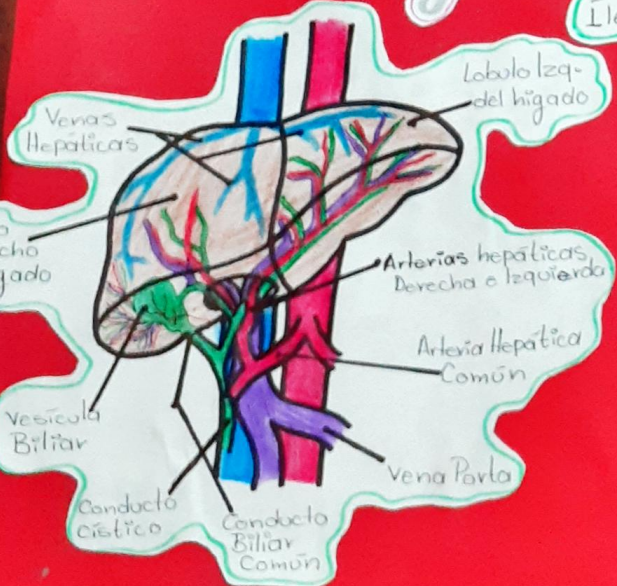

Intestino delgado

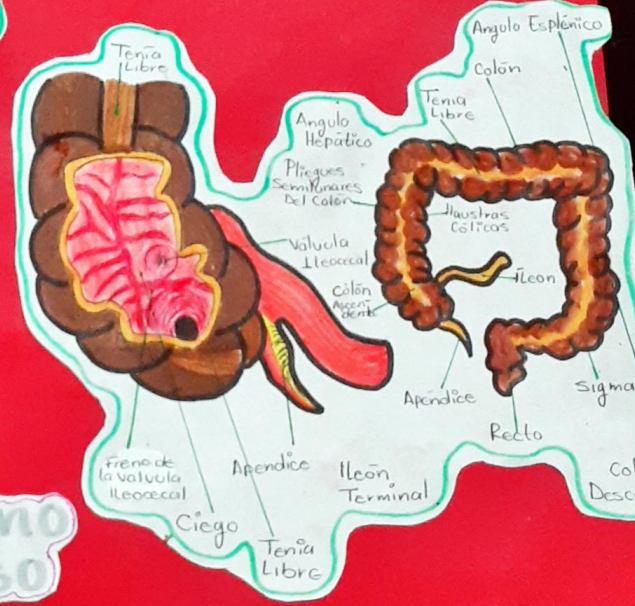

Intestino Grueso

Boca



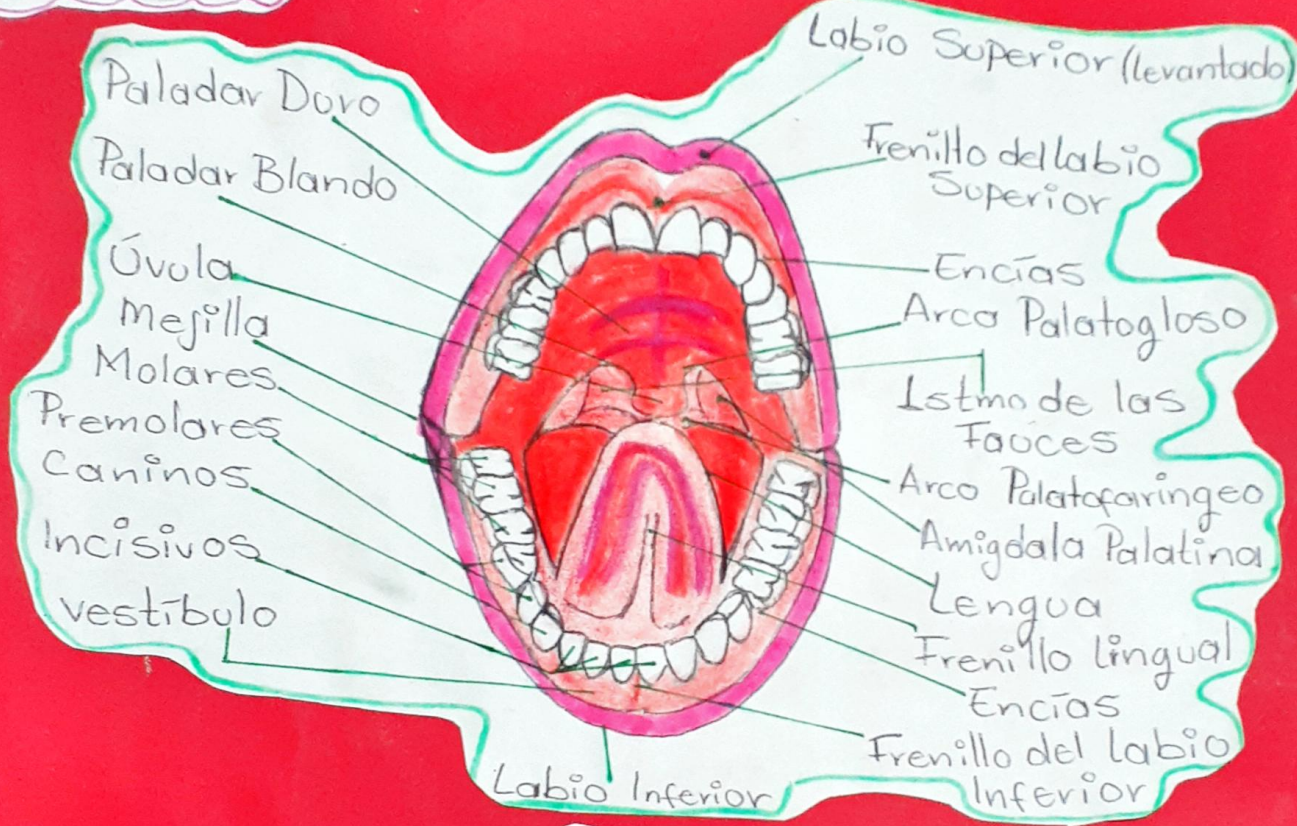

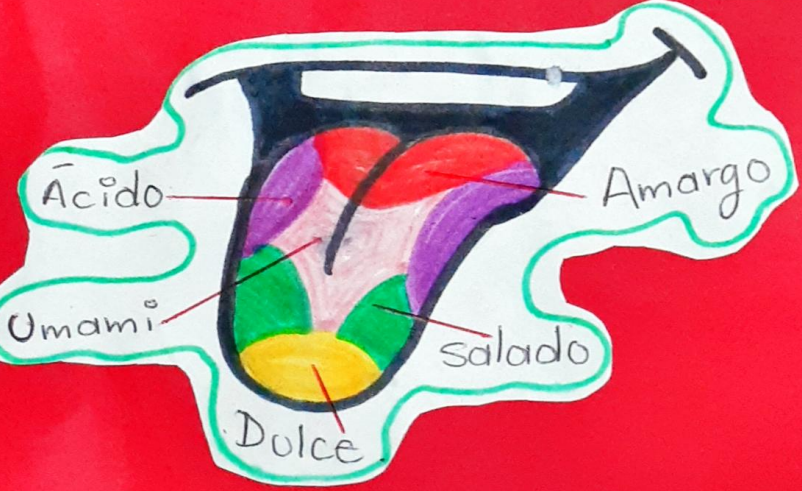

Estómago



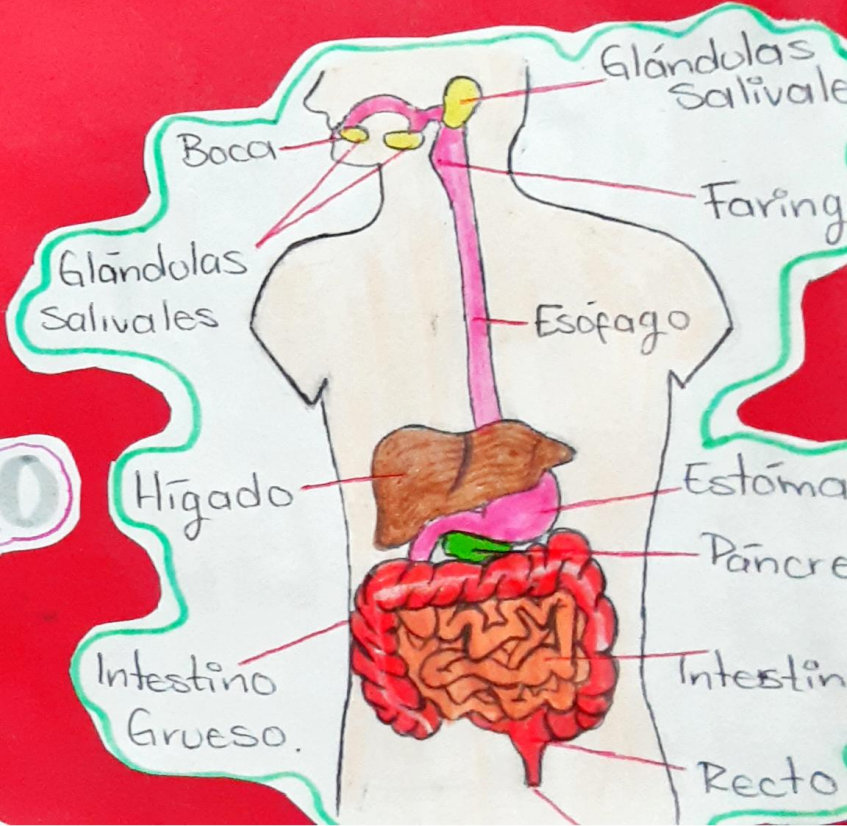

Glándulas Salivales



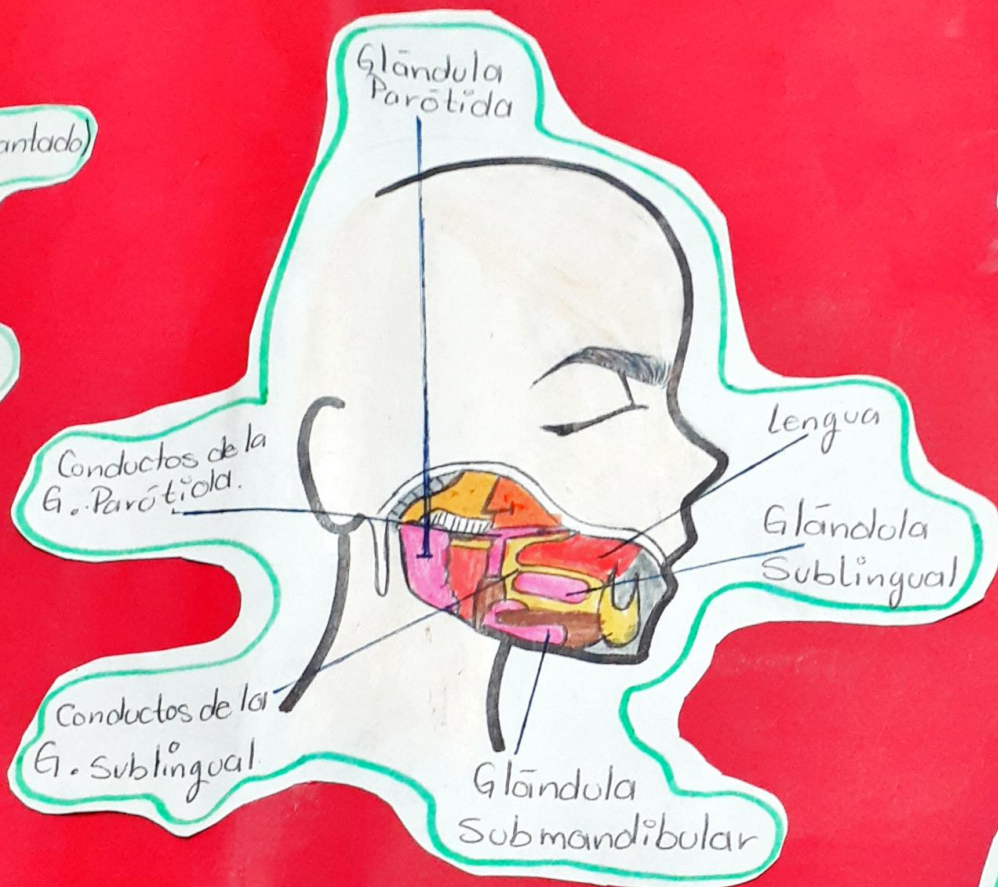

Faringe



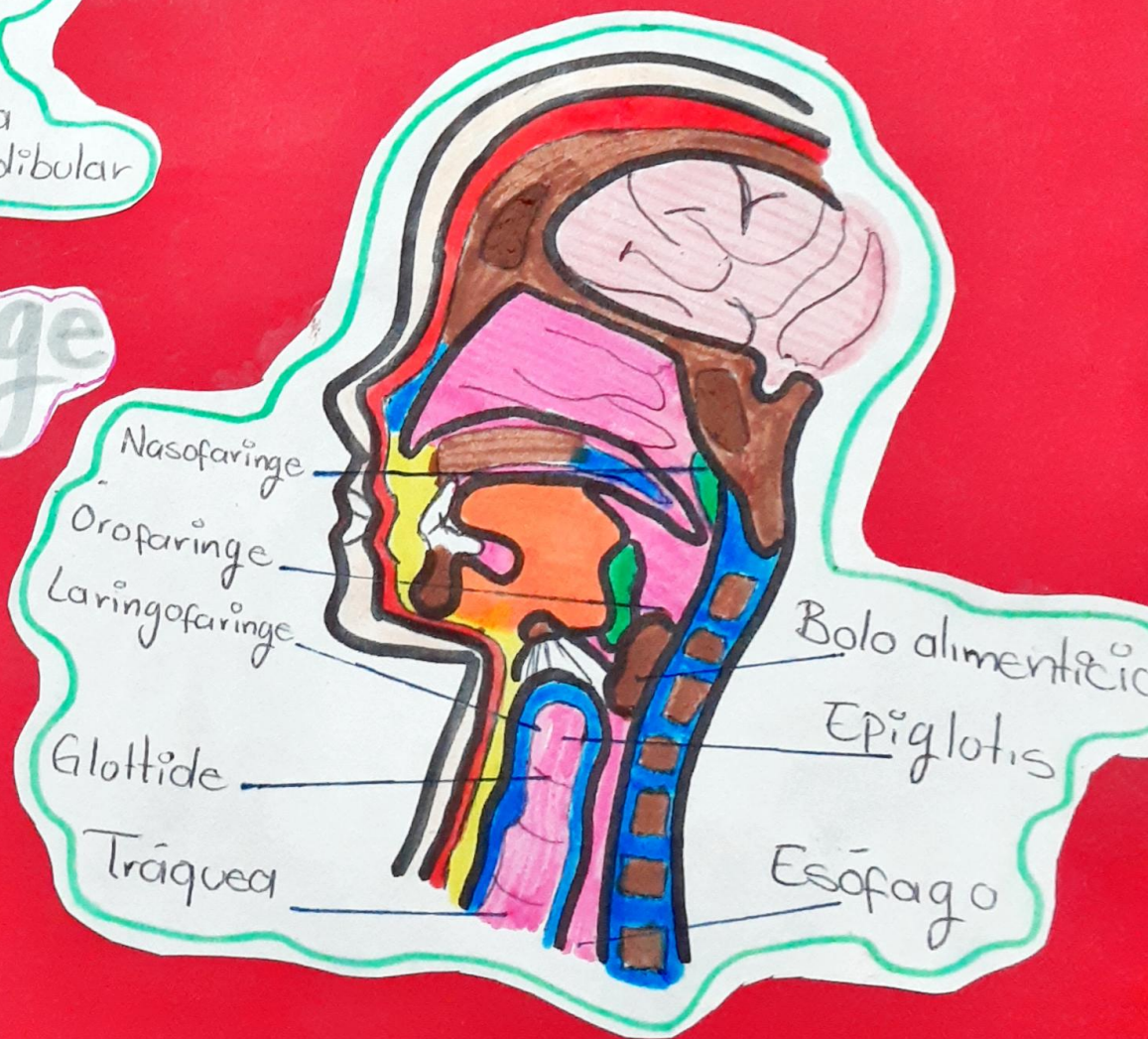

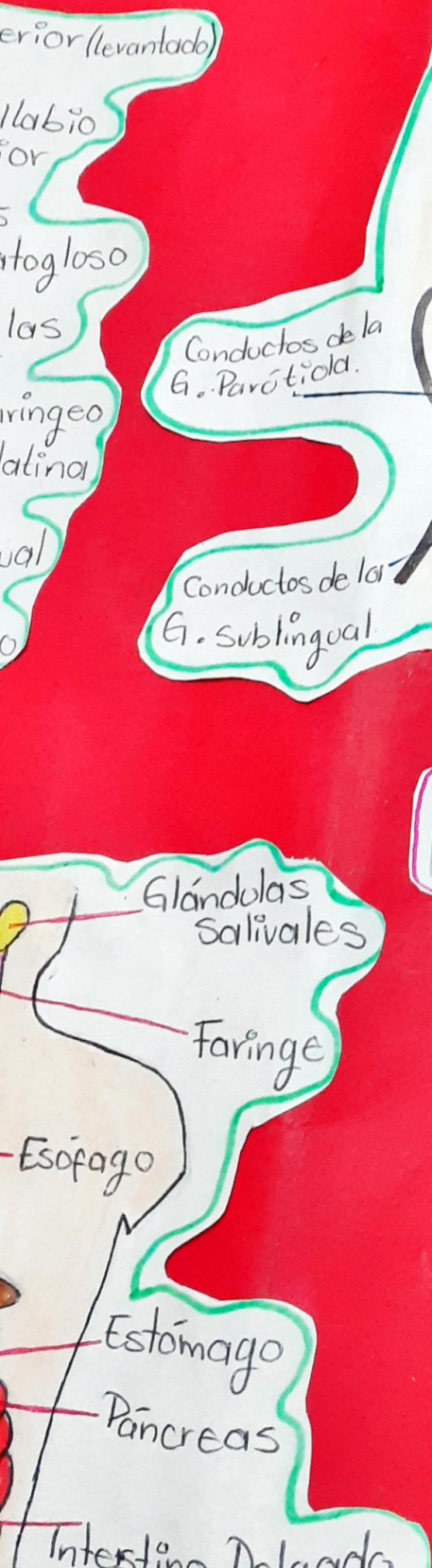

Faringe



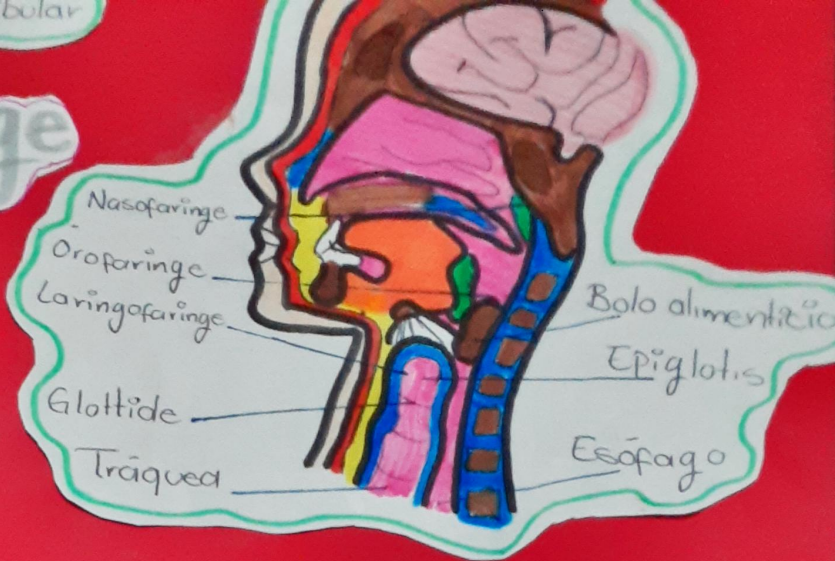

Esófago



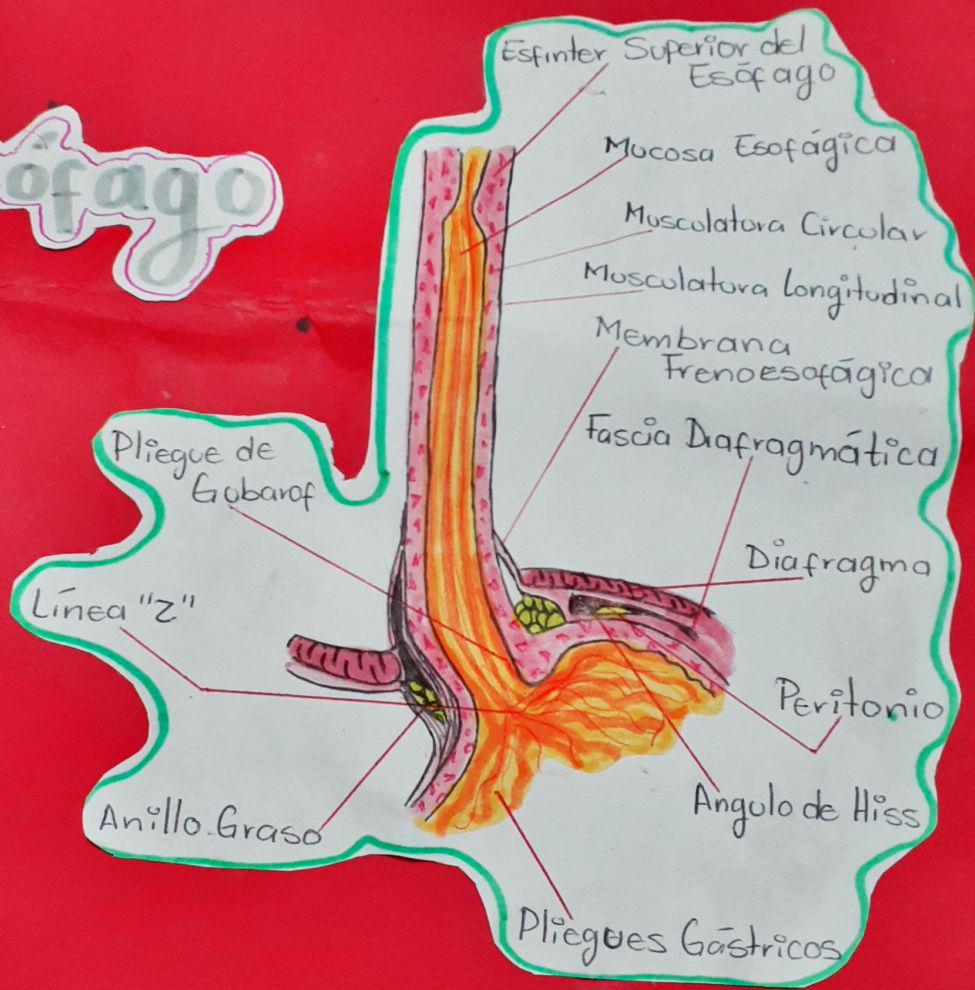

Glándulas salivales

Faringe

Estómago

Páncreas

estino Delgado

cto

0

0

yeyuno

estino grueso

Tenia Libre

Angulo Esplénico

Colón

Tenia Libre

Angulo



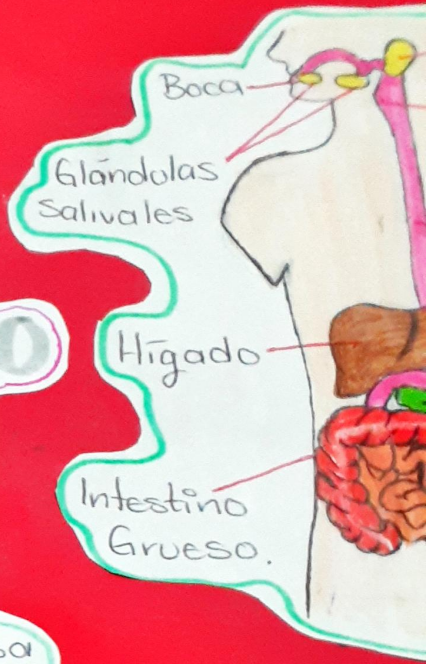

Estómago



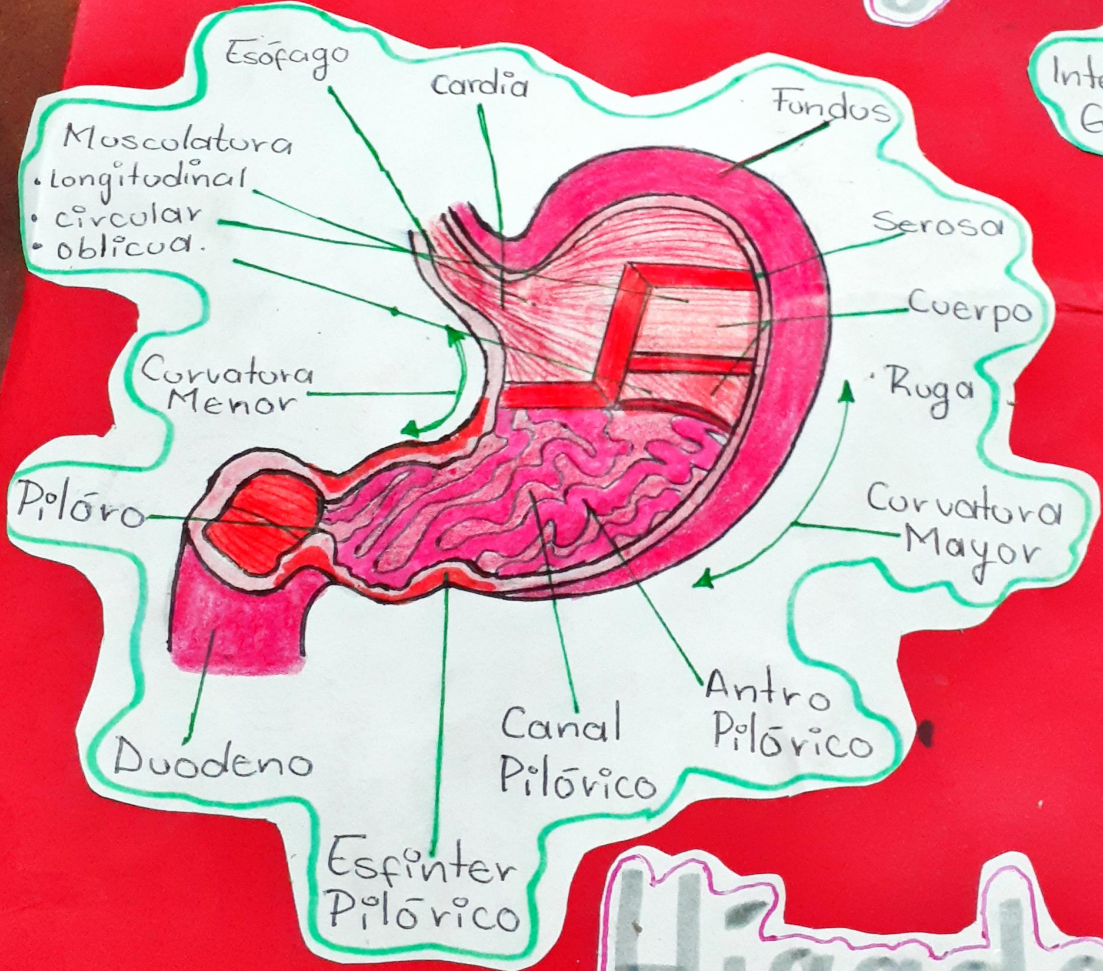

ap
dic

Duodeno

Hígado



Íleon



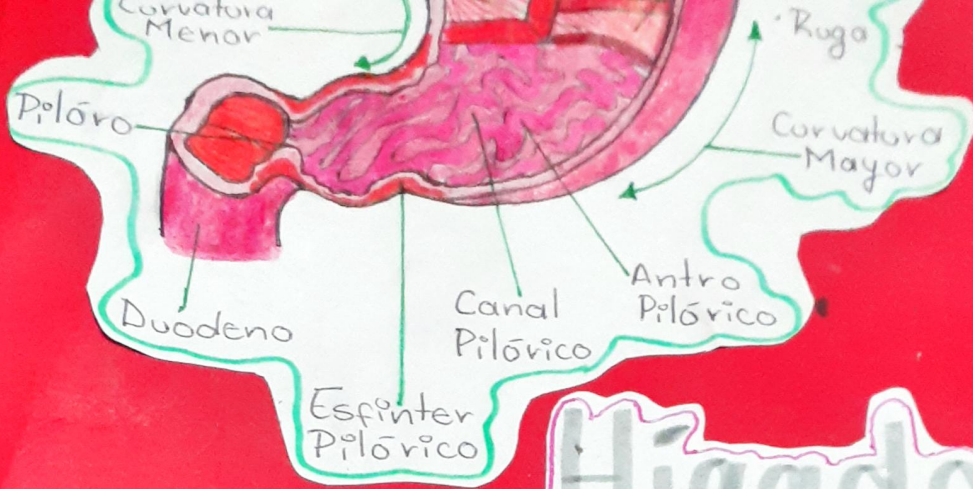

Hígado



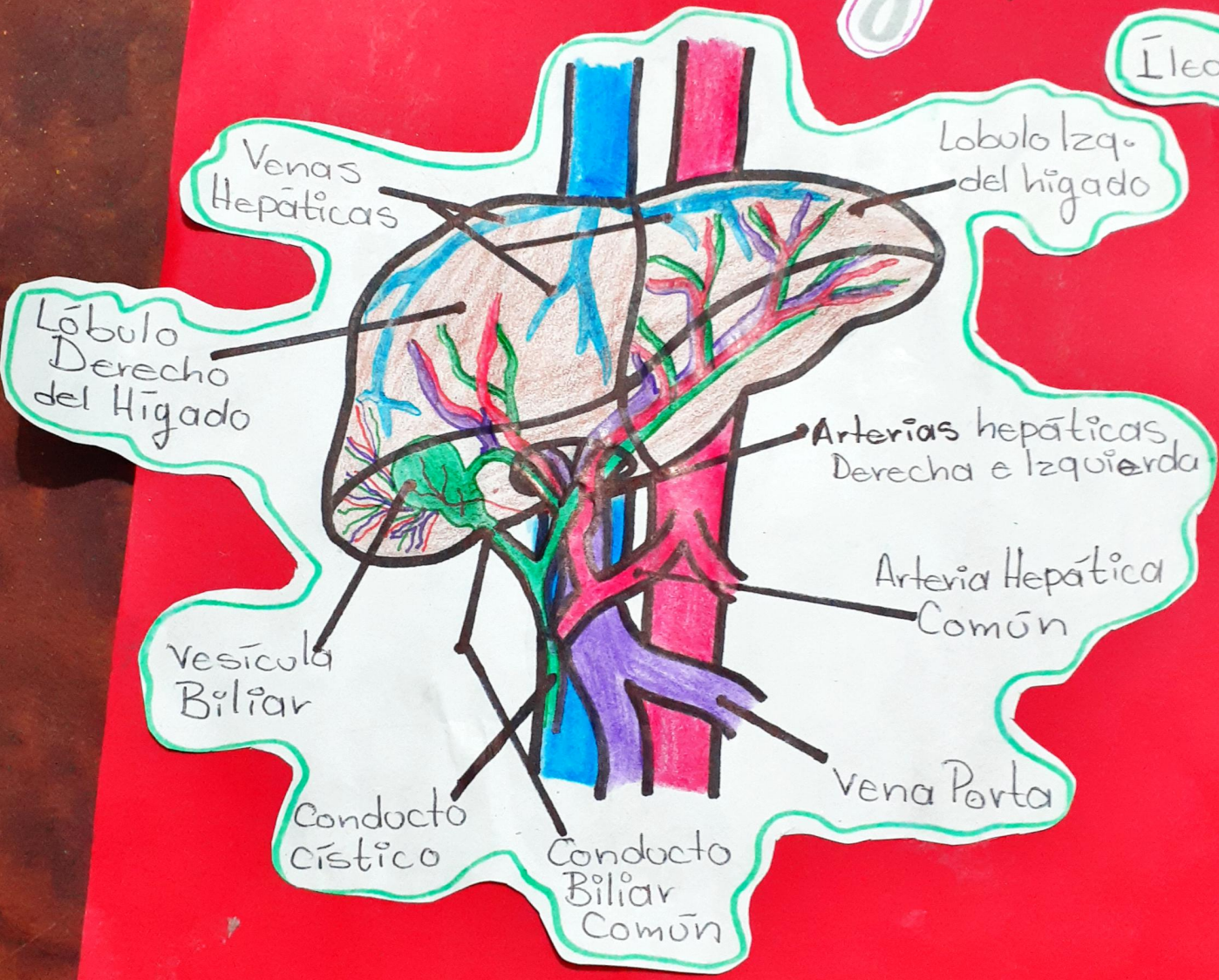

Estómago

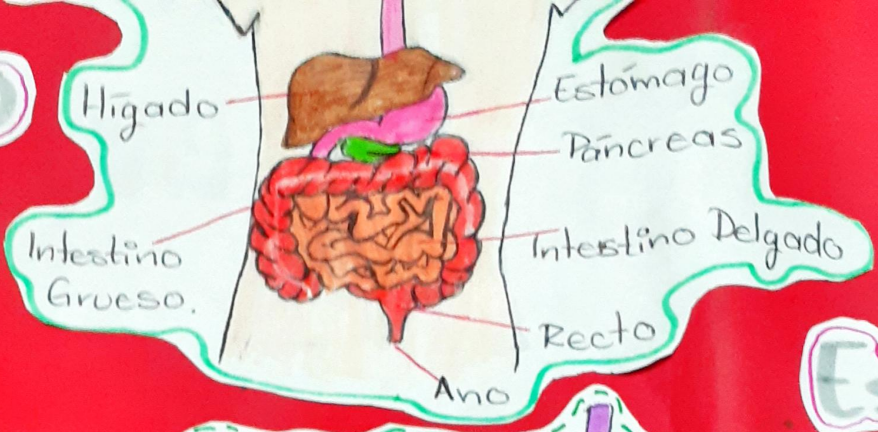

Esófago



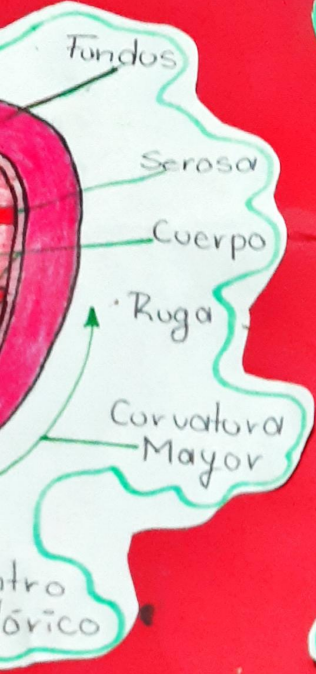

aparato digestivo

Hígado



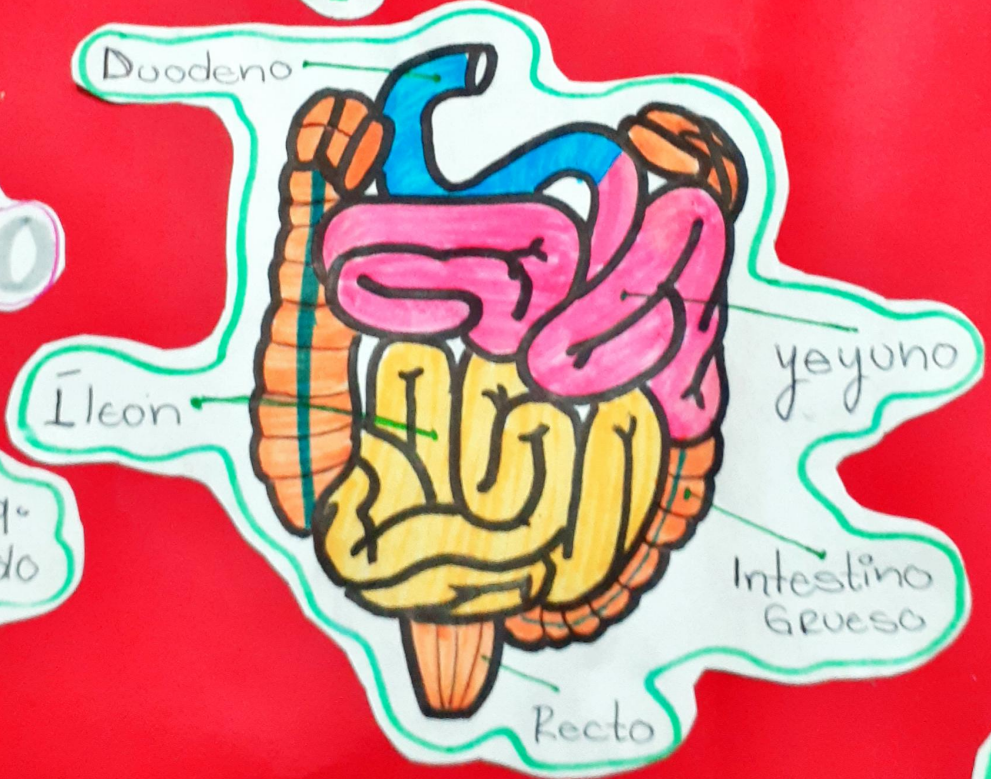

Lobulo Izq. del hígado

vas hepáticas
vena e izquierda
Vena Hepática
común

Intestino delgado



Esti



Intestino Delgado

Intestino Grueso

