



**Nombre de alumno:** Ana Belén Domínguez Santiz.

**Nombre del profesor:** Claudia Guadalupe Figueroa

**Nombre del trabajo:** Mapa conceptual

**Materia:** Anatomía y fisiología 1

**Grado:** 1er cuatrimestre (segundo parcial)

**Grupo:** LEN10EMC0120-B

# Esqueleto Axial

los  
↓  
HUESOS  
se  
↓  
CLASIFICAN  
en

## LARGOS

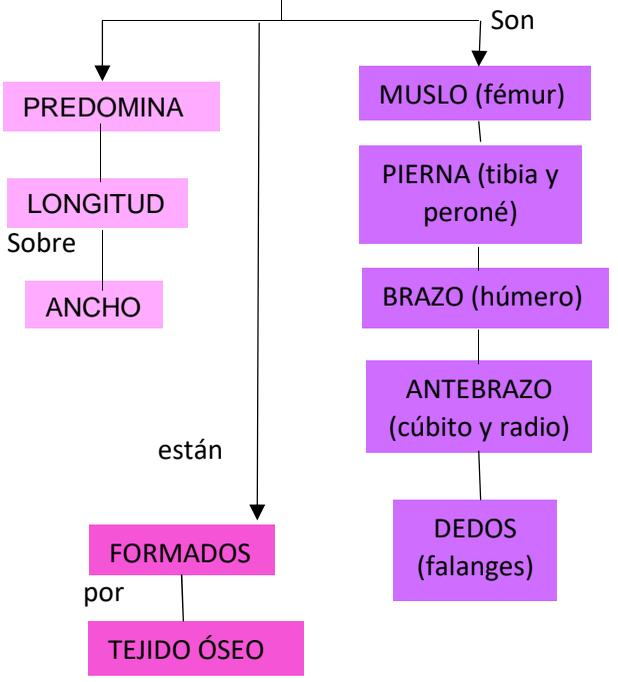

COMPACTO    ESPONJOSO

## CORTOS



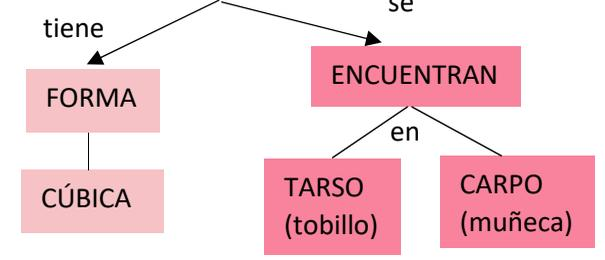

## PLANOS



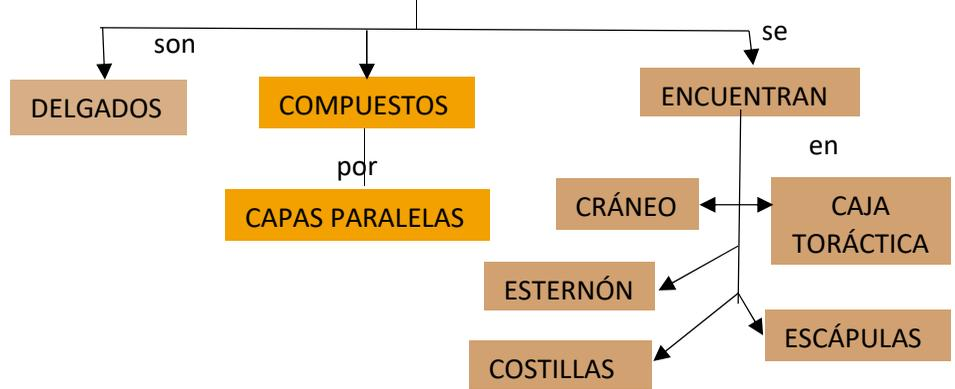

## IRREGULARES



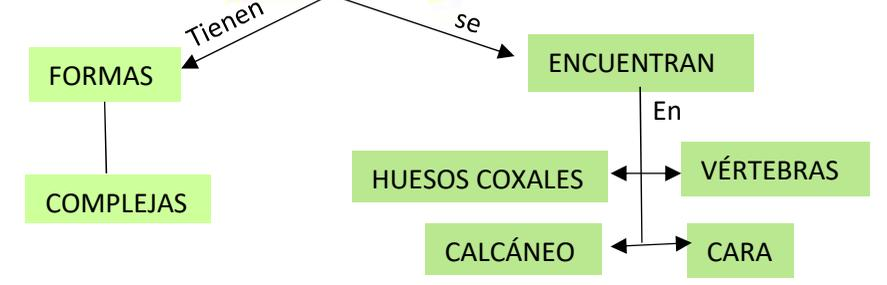

## SESAMOÍDES



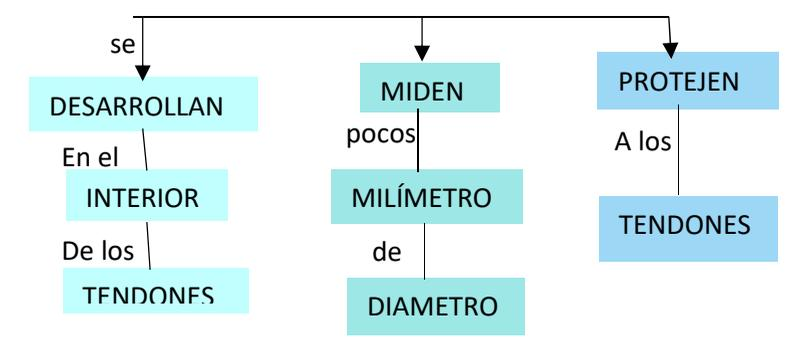

El esqueleto axial se divide en

CRÁNEO

HUESO HIOIDES

COLUMNA VERTEBRAL

TÓRAX

COSTILLAS

# Cráneo

se  
↓  
DIVIDE  
↓  
en

## HUESOS DEL CRÁNEO

## HUESOS DE LA CARA



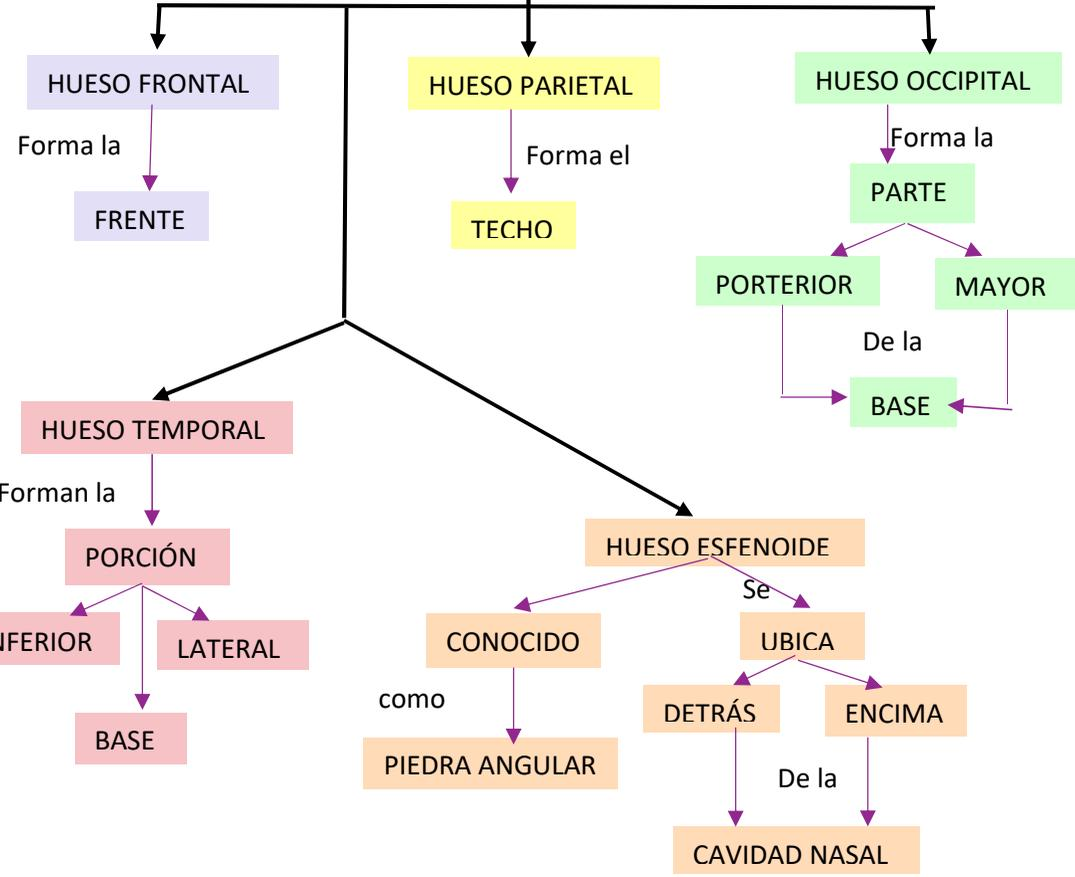

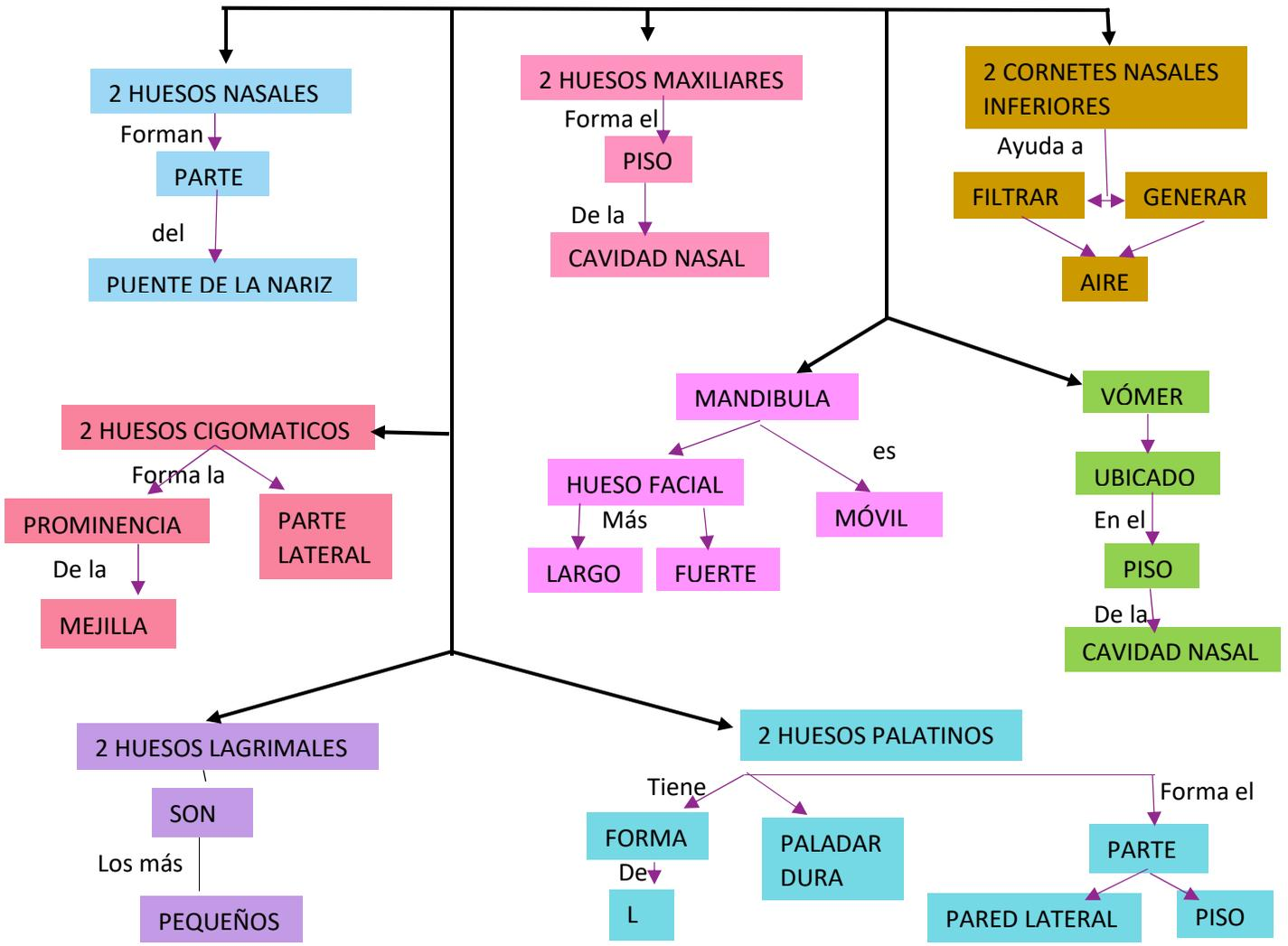

# Hueso Hioides



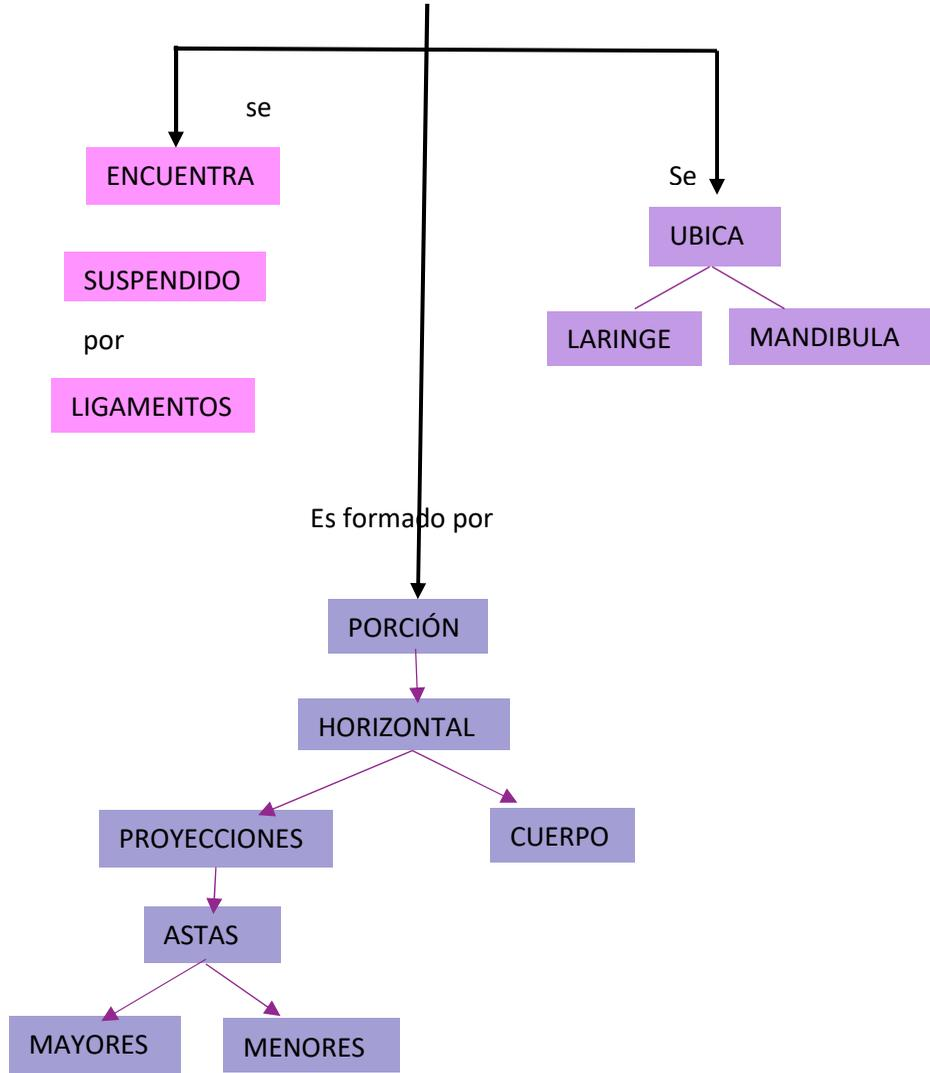

# Columna Vertebral



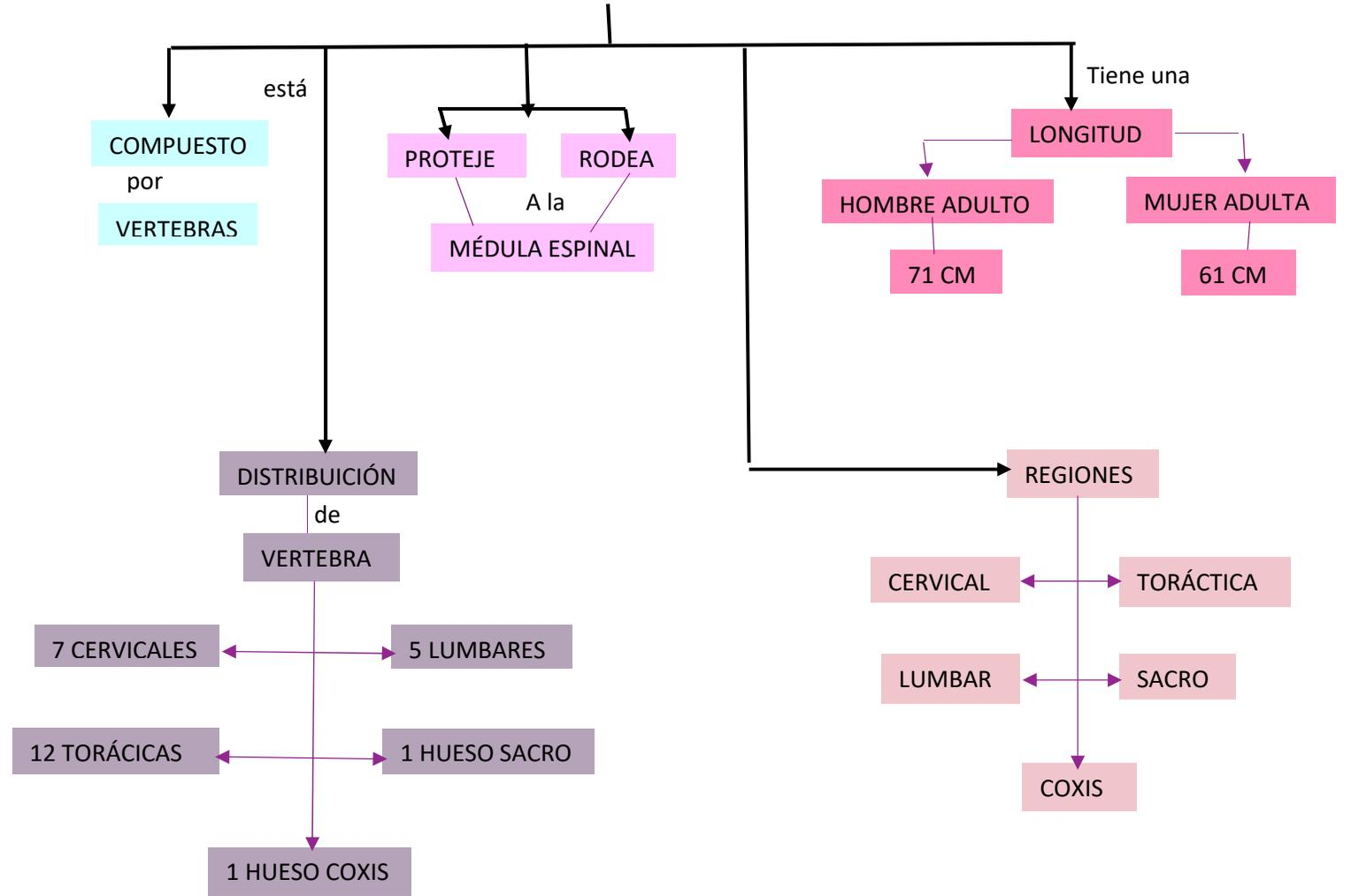

# Torax



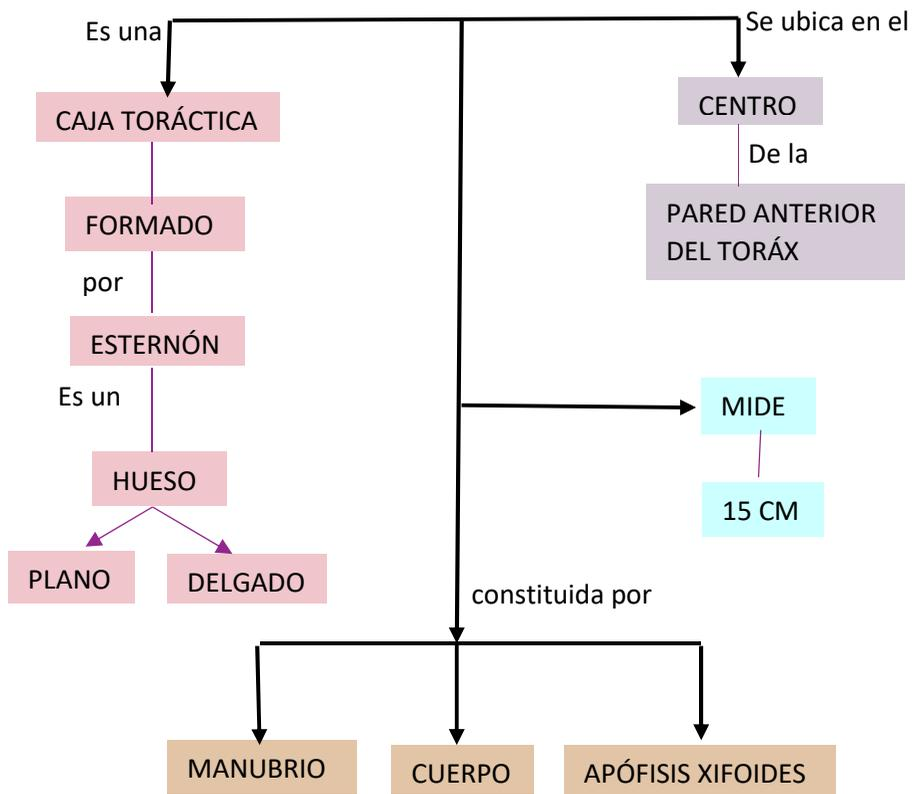

# Costillas



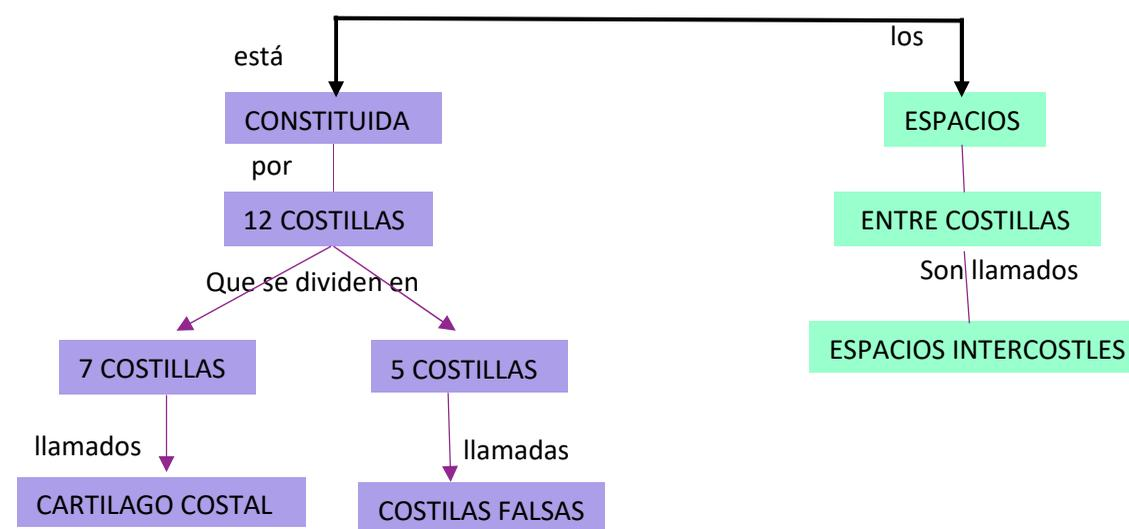

# Orbitas

