

Alumno: Orlando Morales Domínguez

Profesor: Mahonrry de Jesús Ruiz Guillen

**SUPER NOTA “Huesos y músculos del
cuerpo humano (Adulto)”**

Materia: Patología del adulto

Grado: 6° Cuatrimestre

Grupo: “B”

SISTEMA ESQUELÉTICO: EL ESQUELETO AXIAL

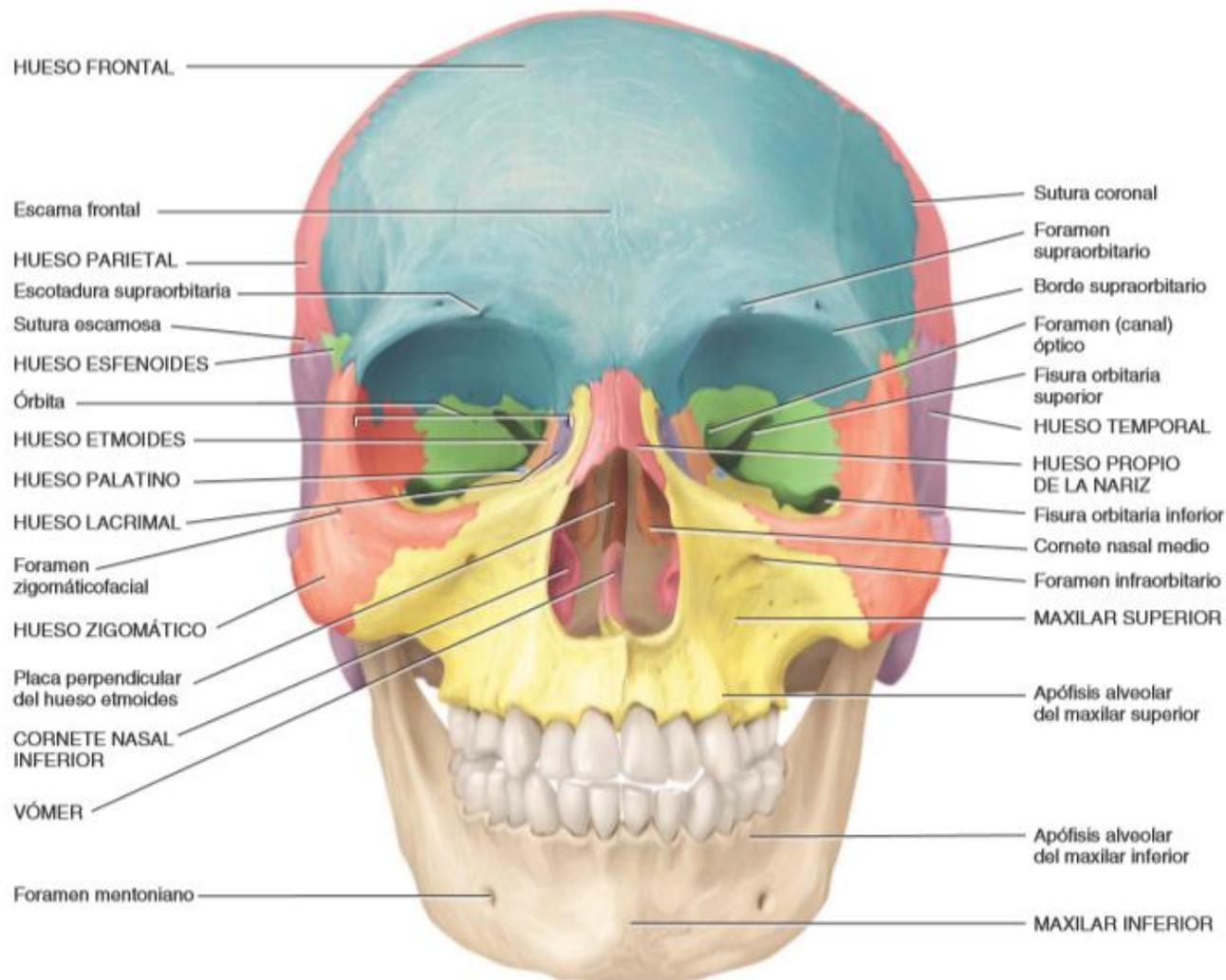

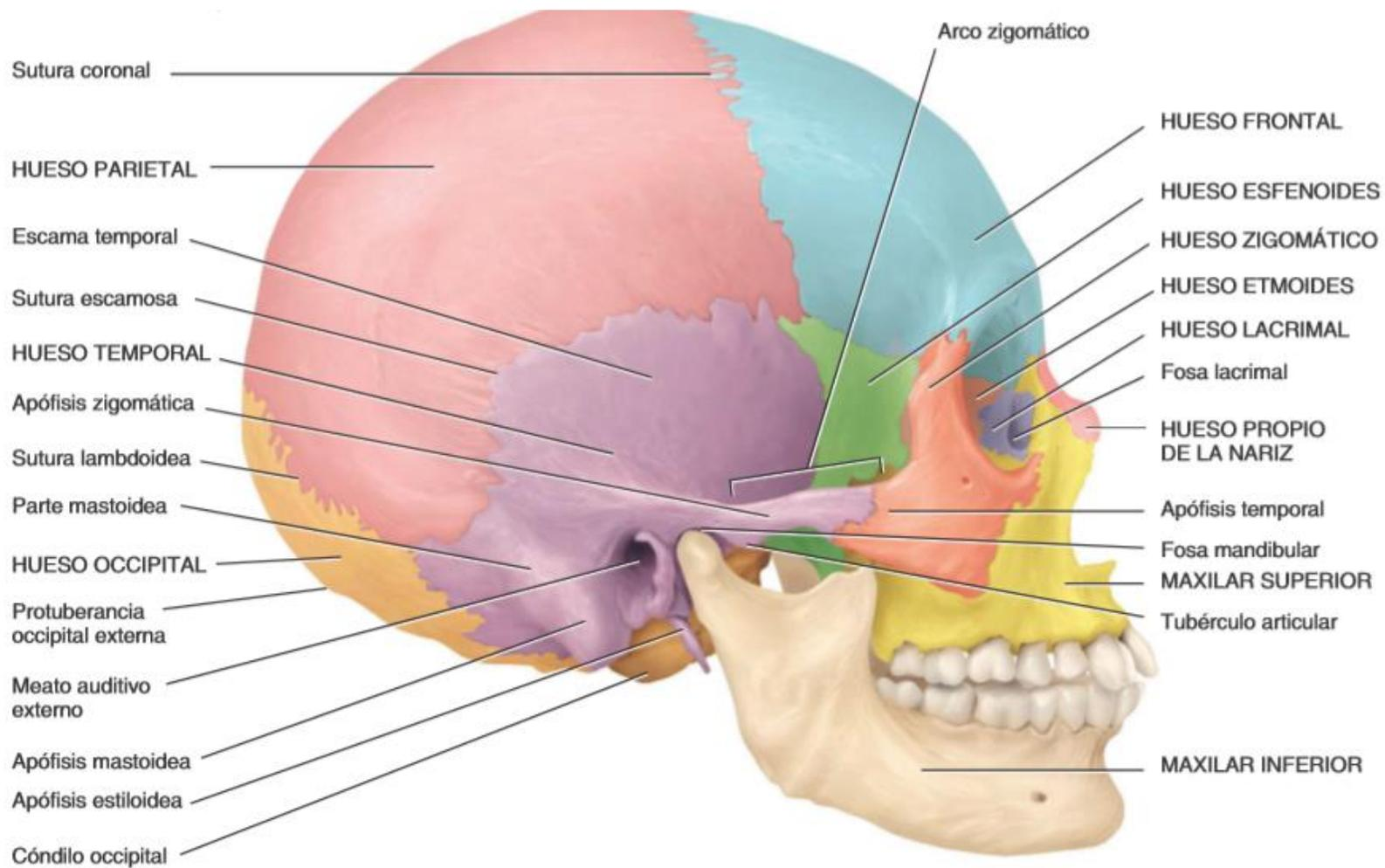

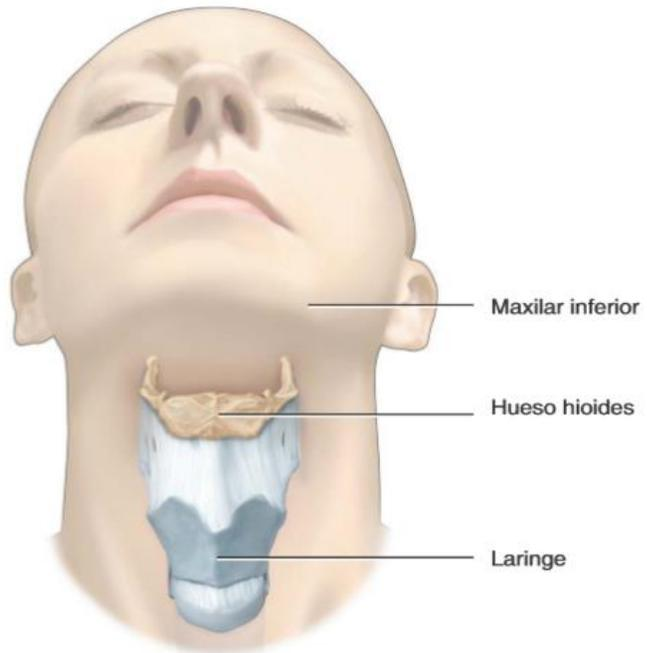

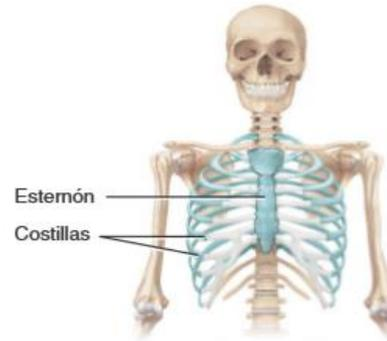

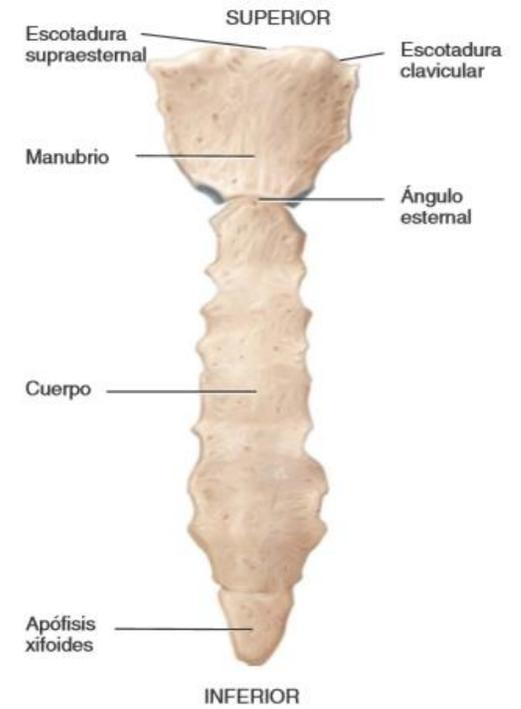

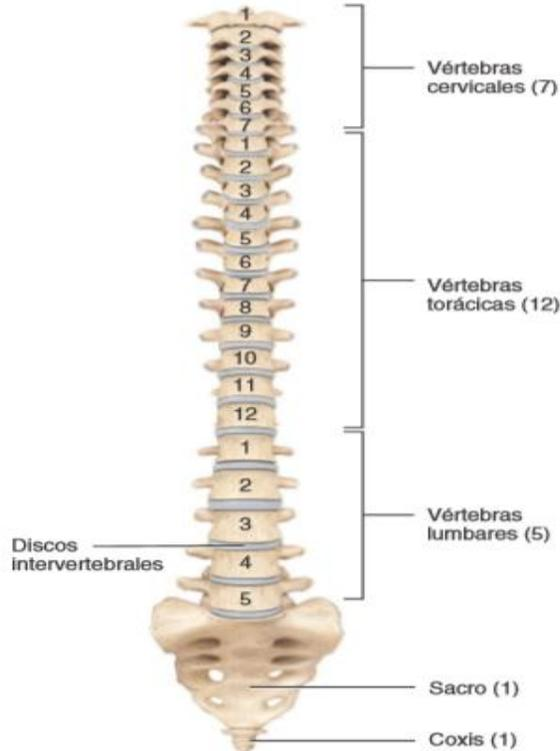

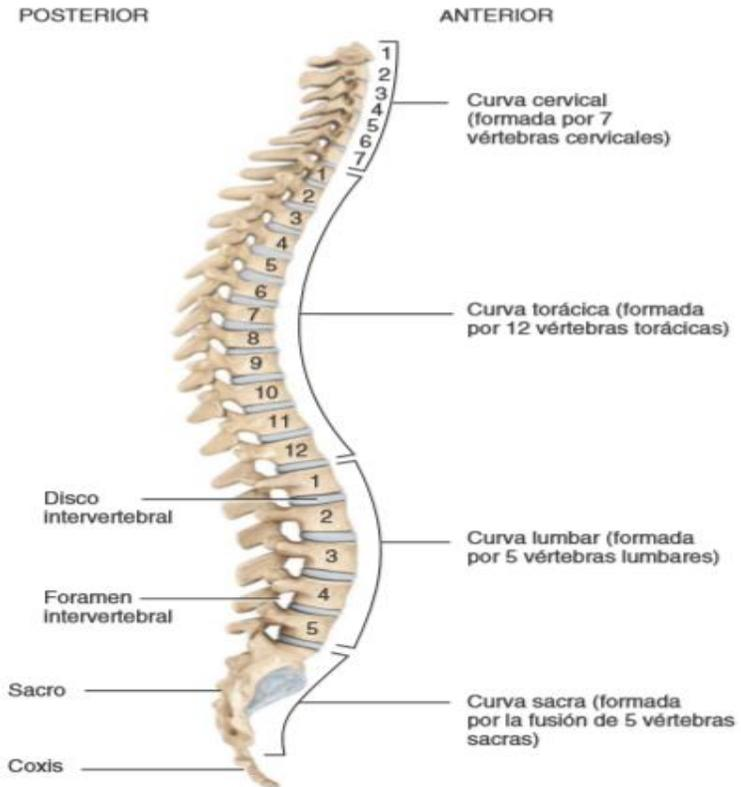

SISTEMA ESQUELÉTICO: ESQUELETO APENDICULAR

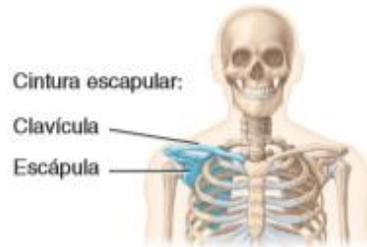

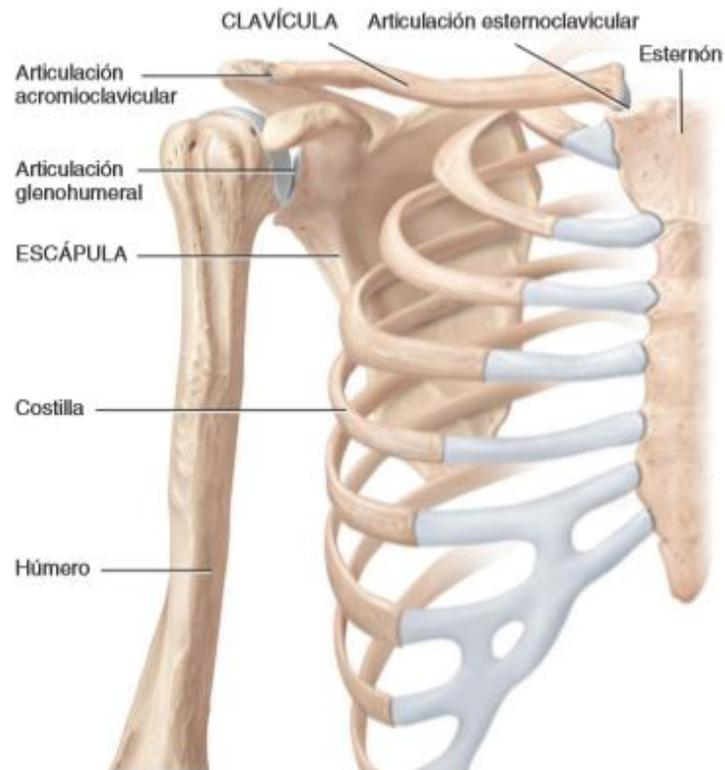

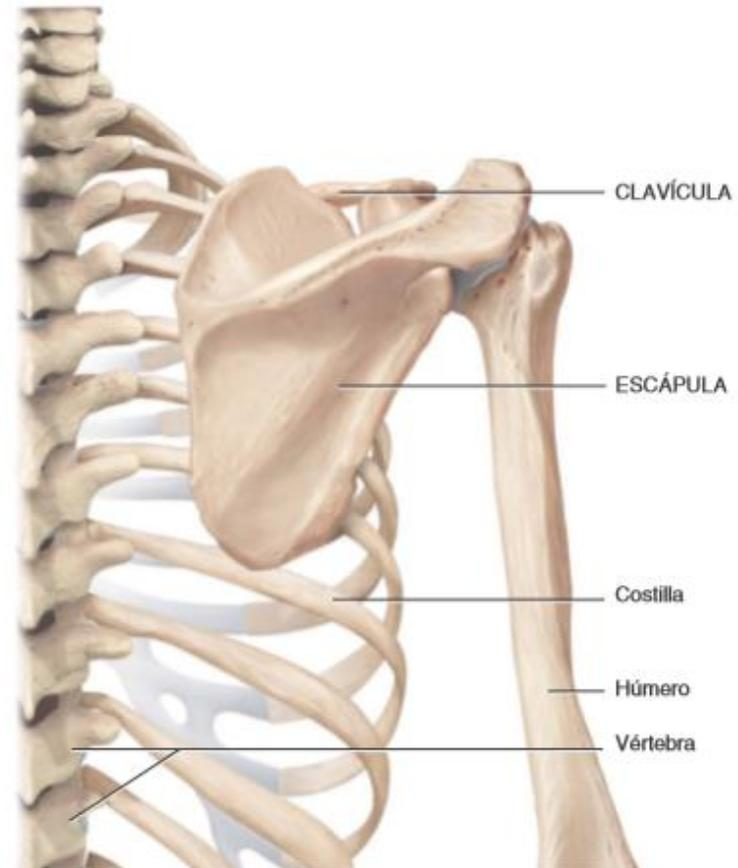

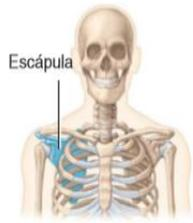

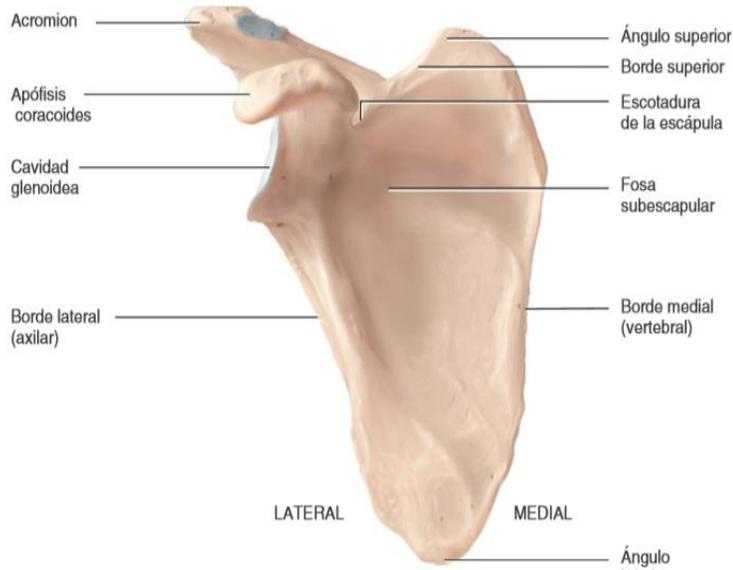

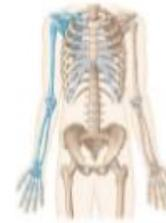

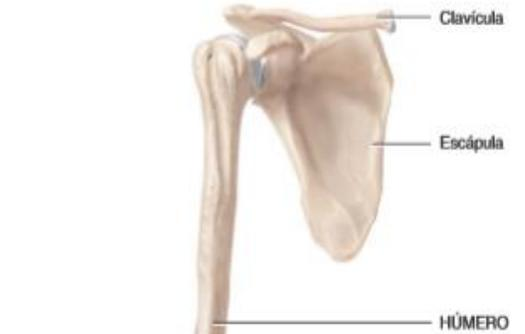

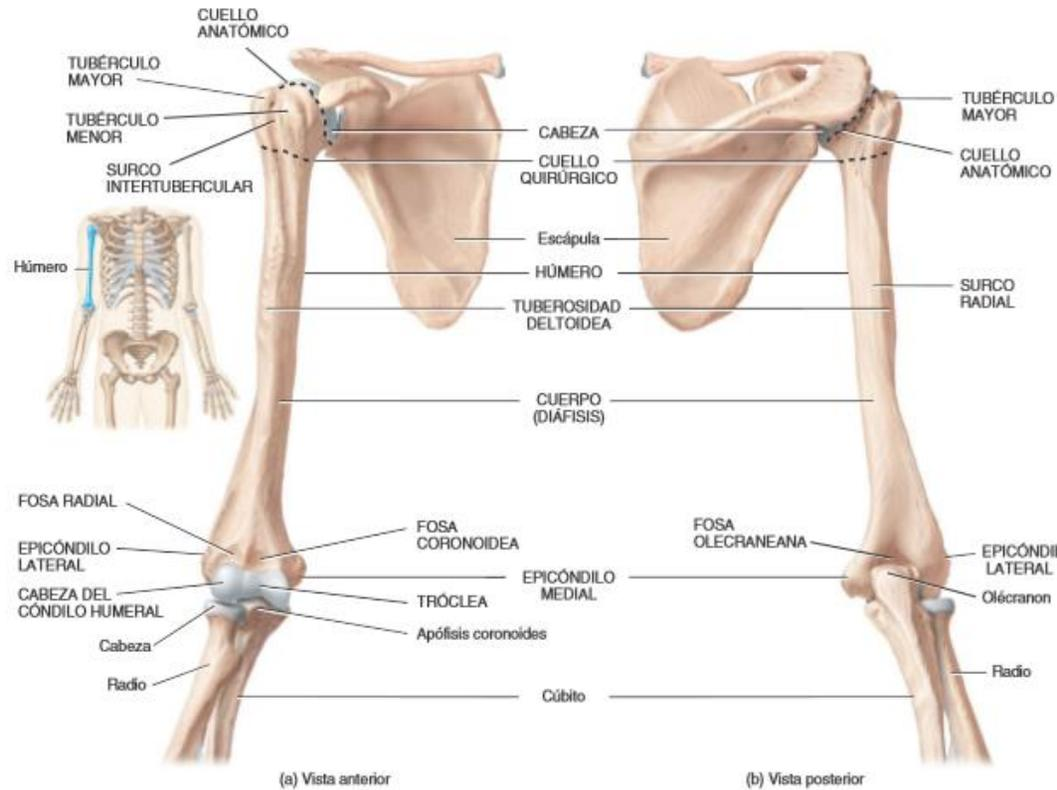

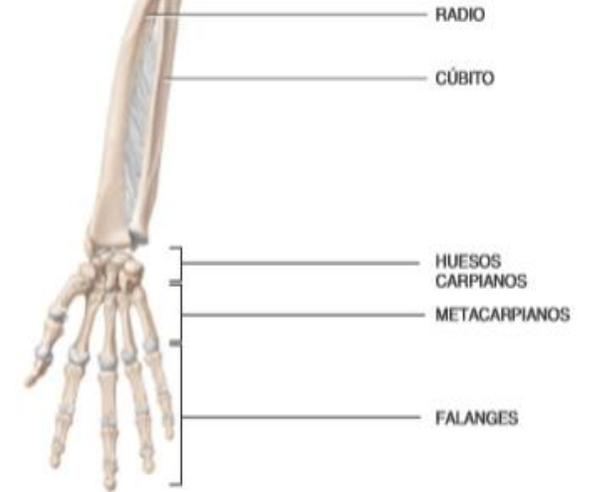

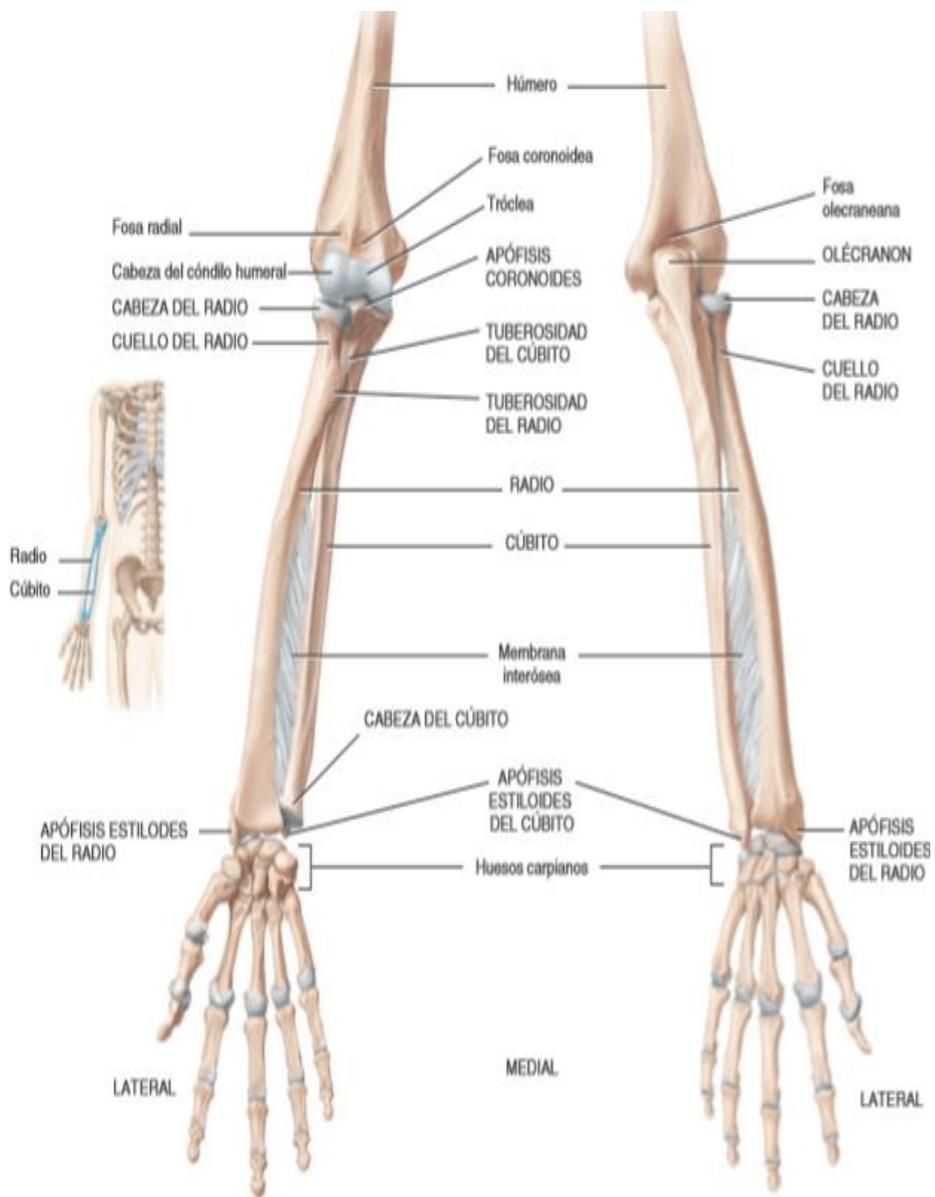

(a) Vista anterior

(b) Vista posterior

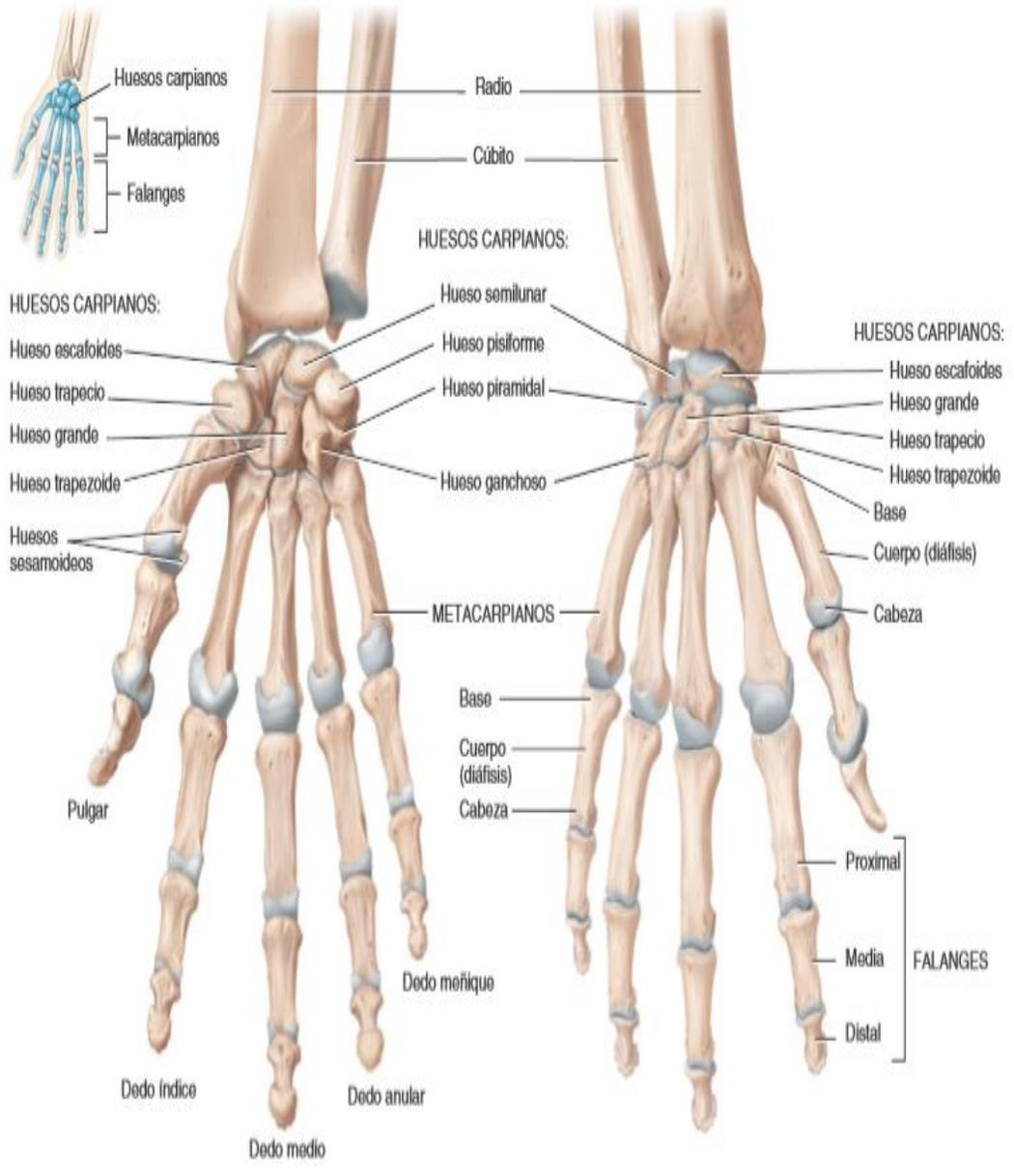

(a) Vista anterior

(b) Vista posterior

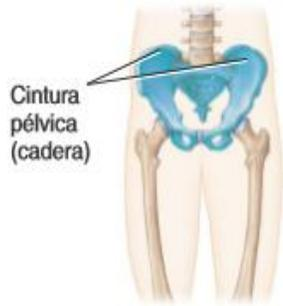

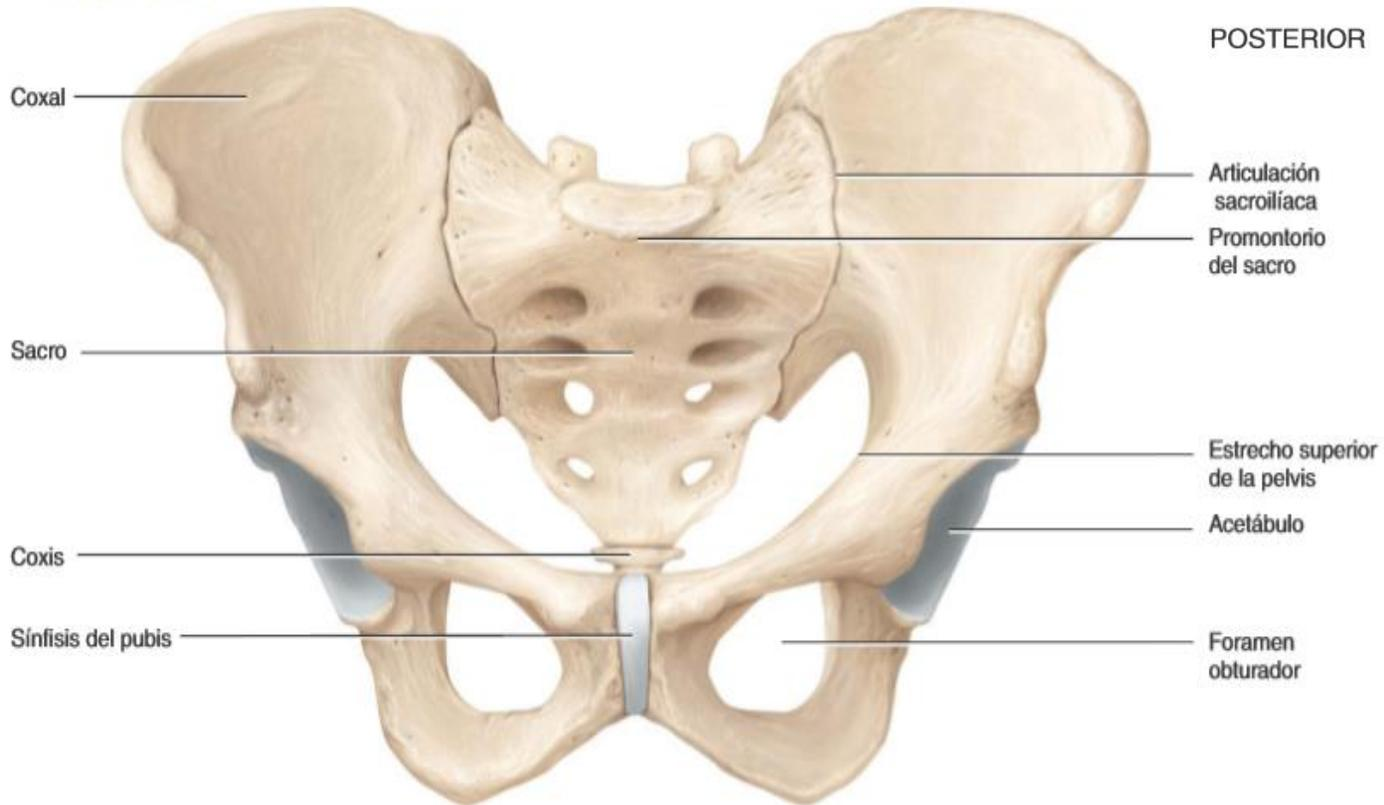

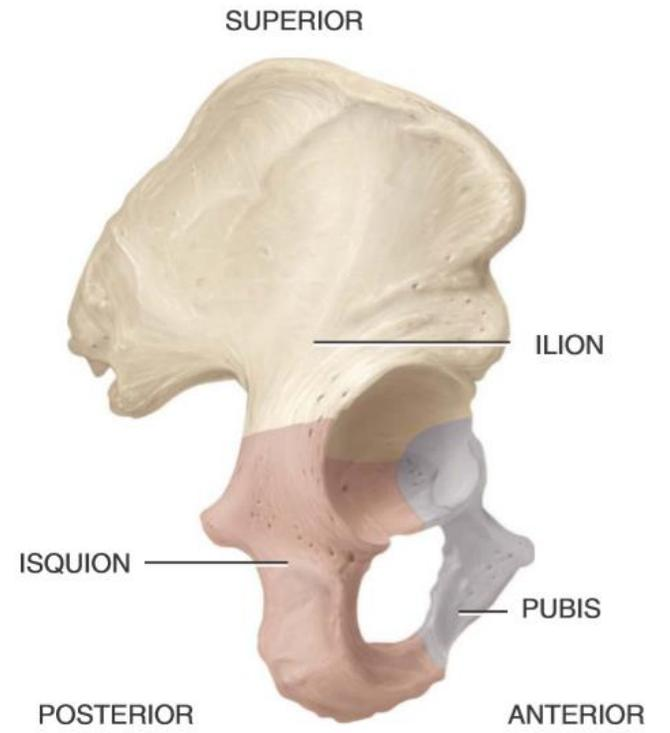

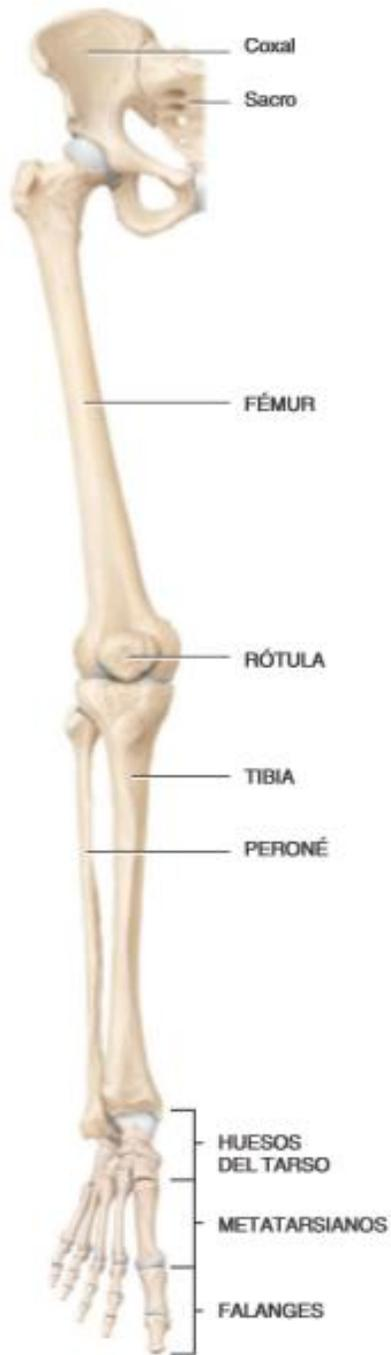

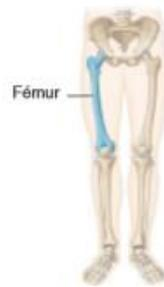

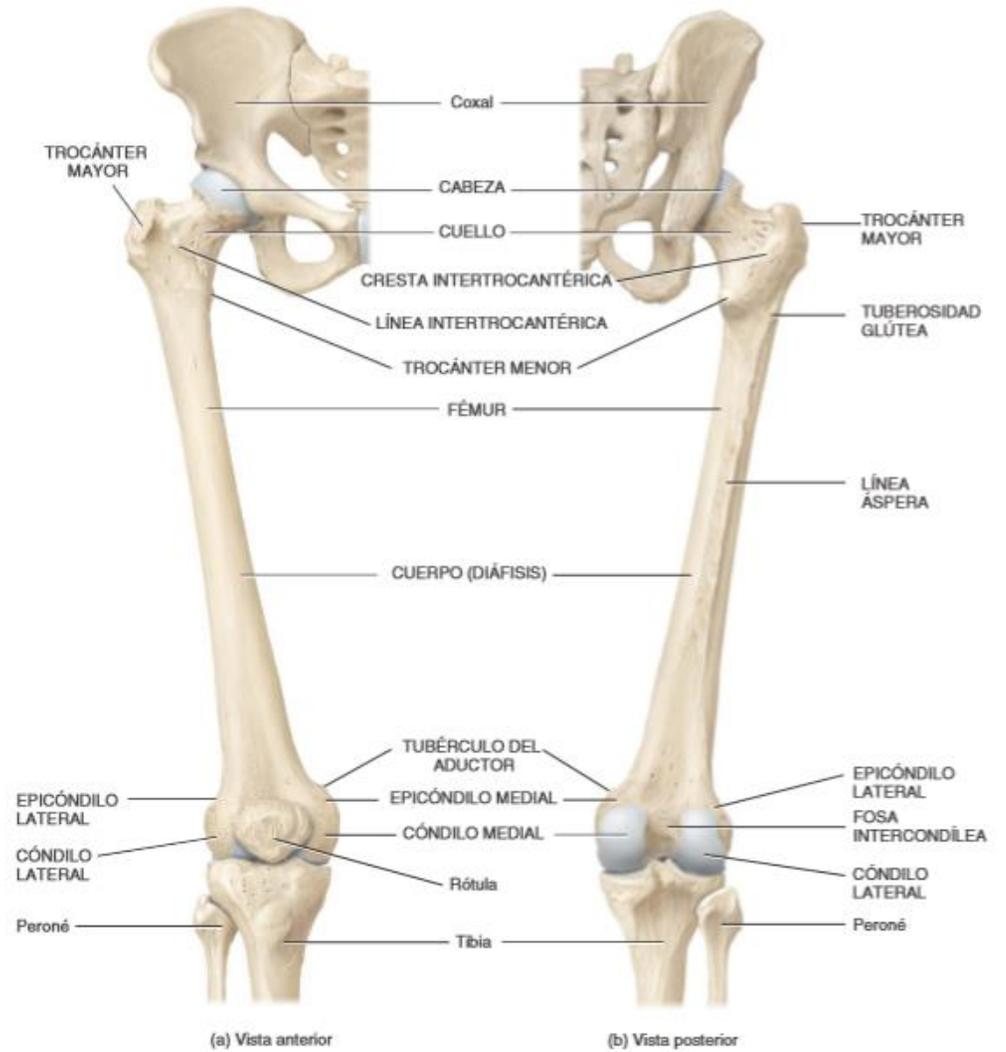

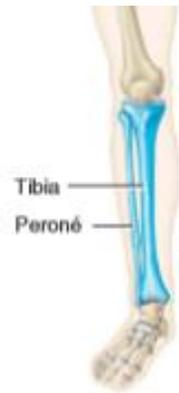

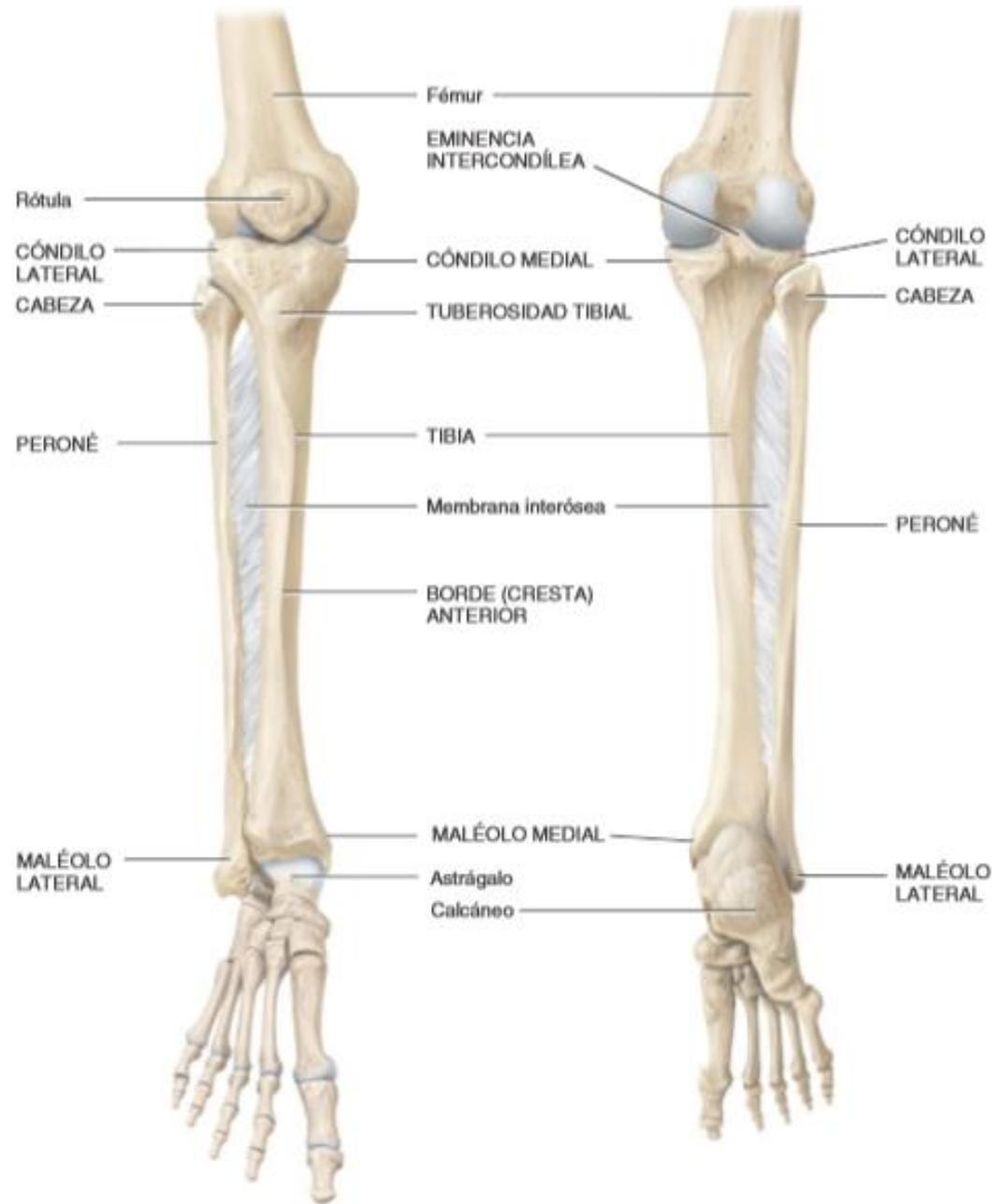

(a) Vista anterior

(b) Vista posterior



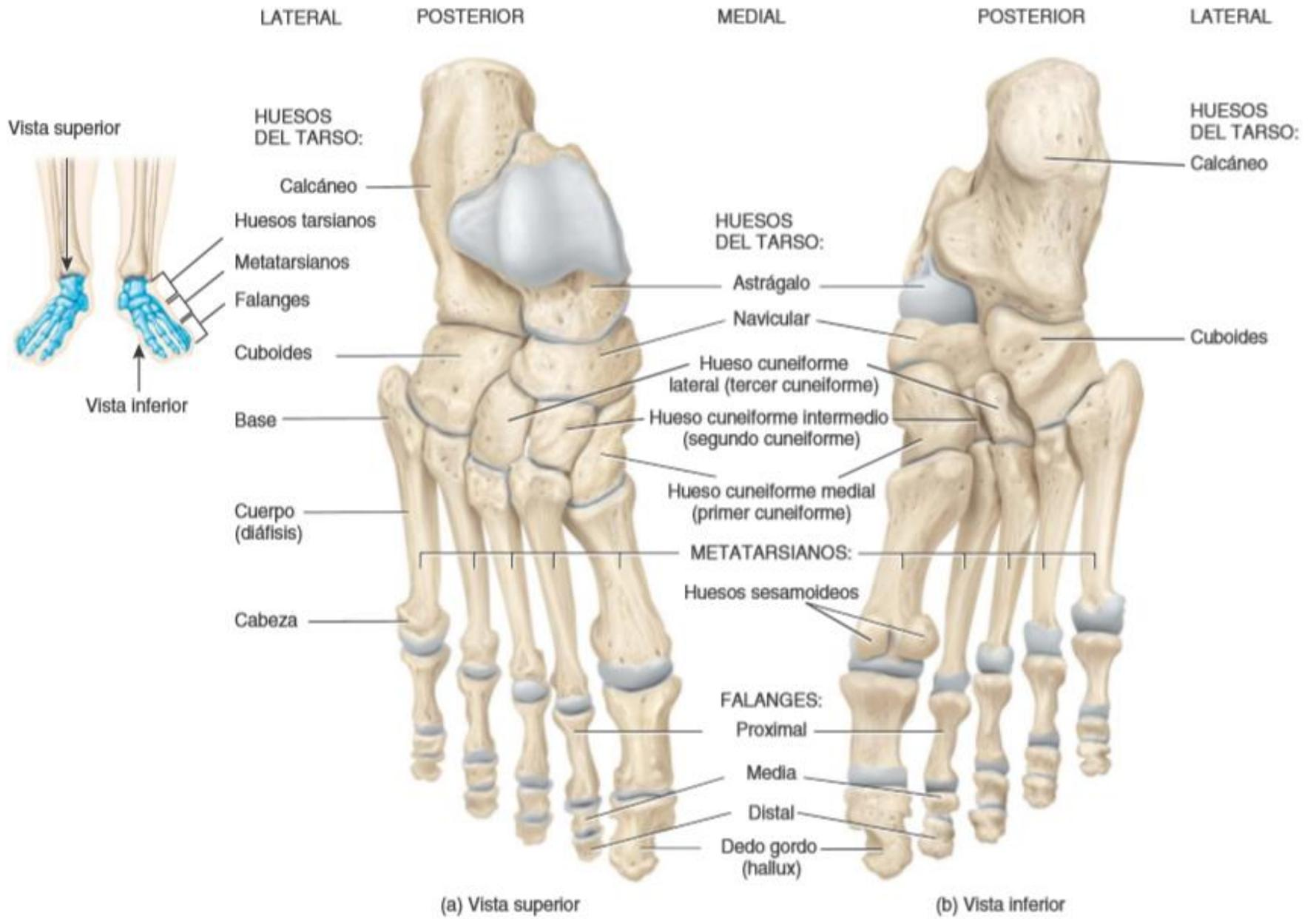

SISTEMA MUSCULAR





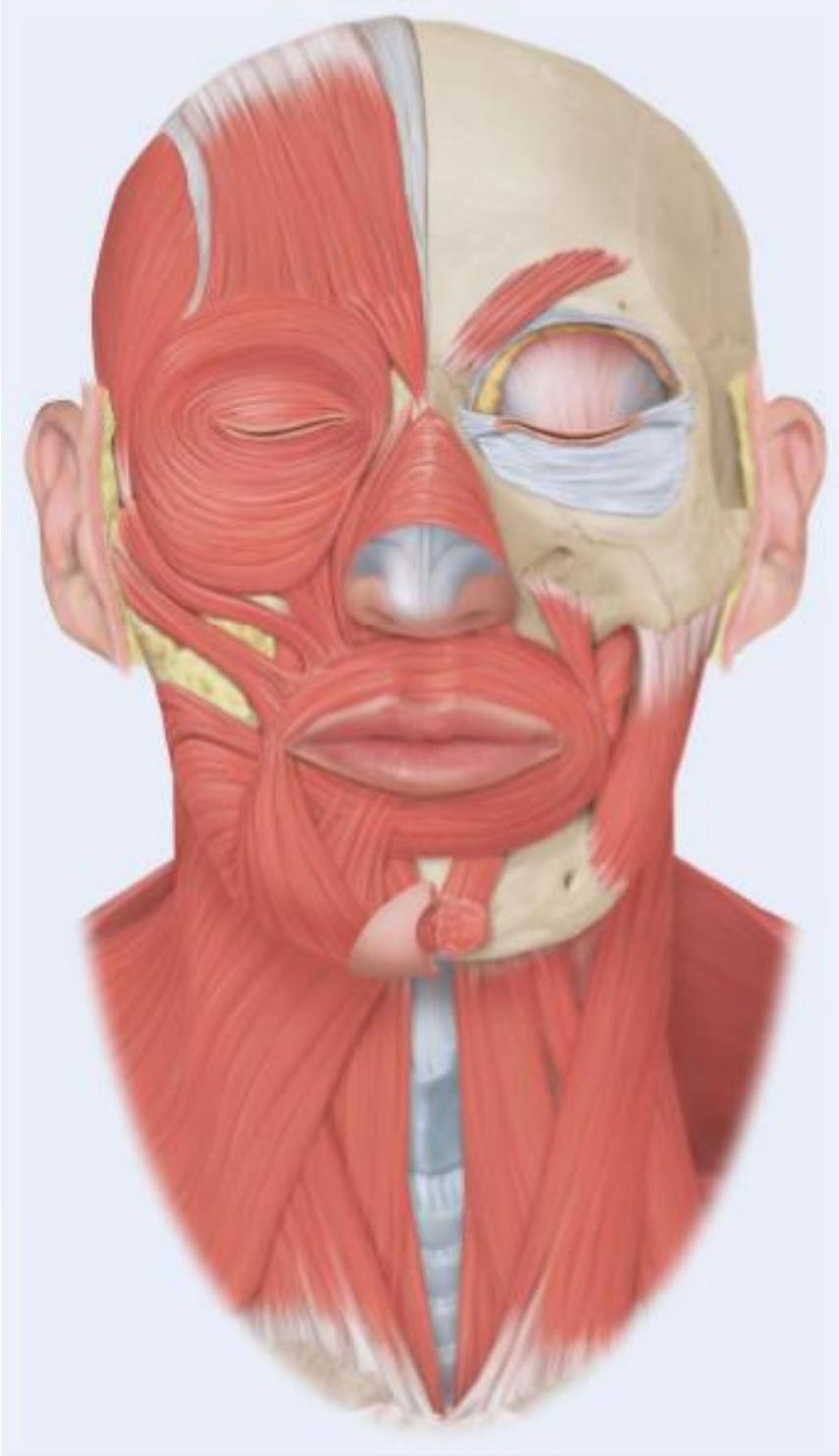

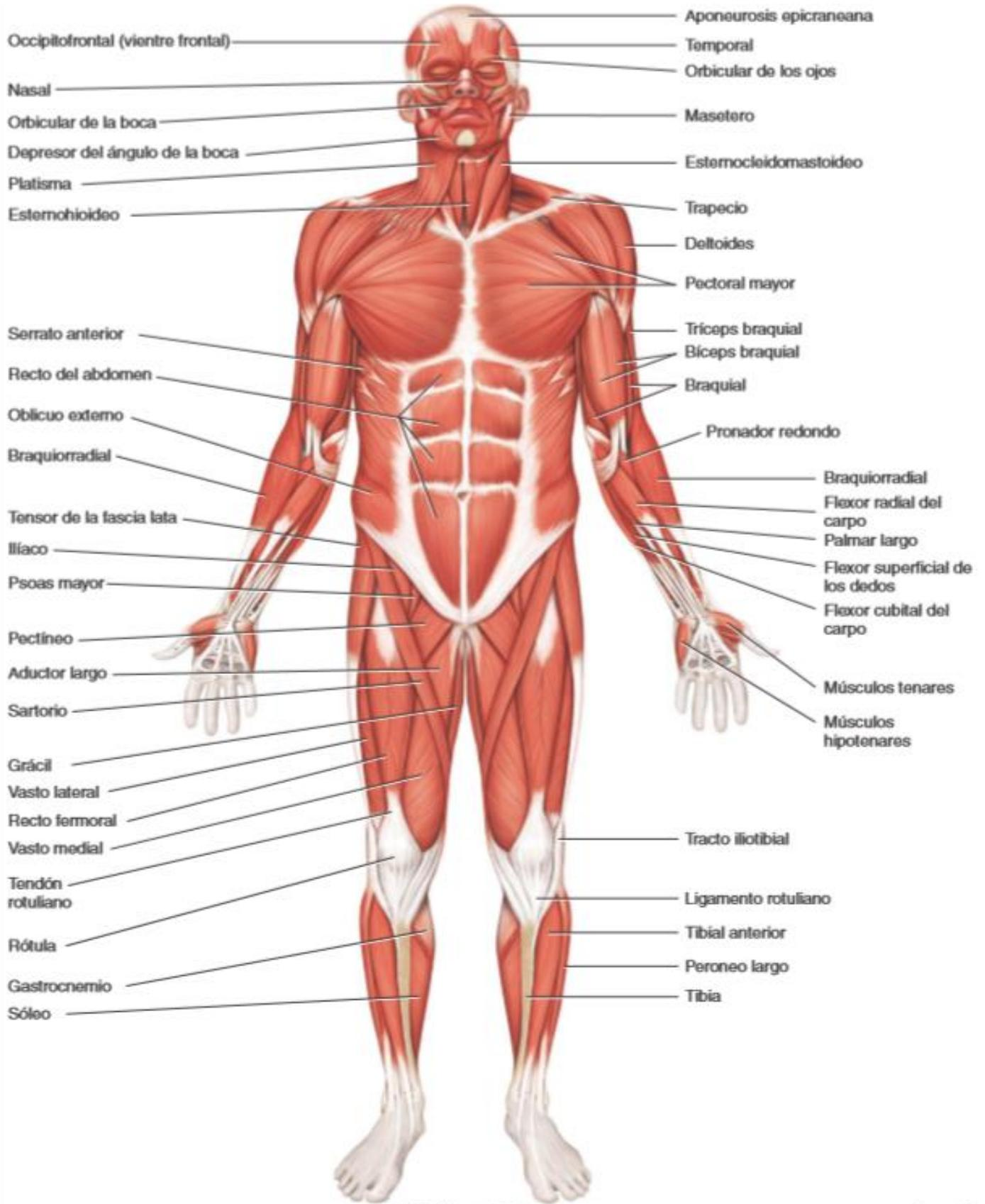

(a) Vista anterior

FIGURA 11



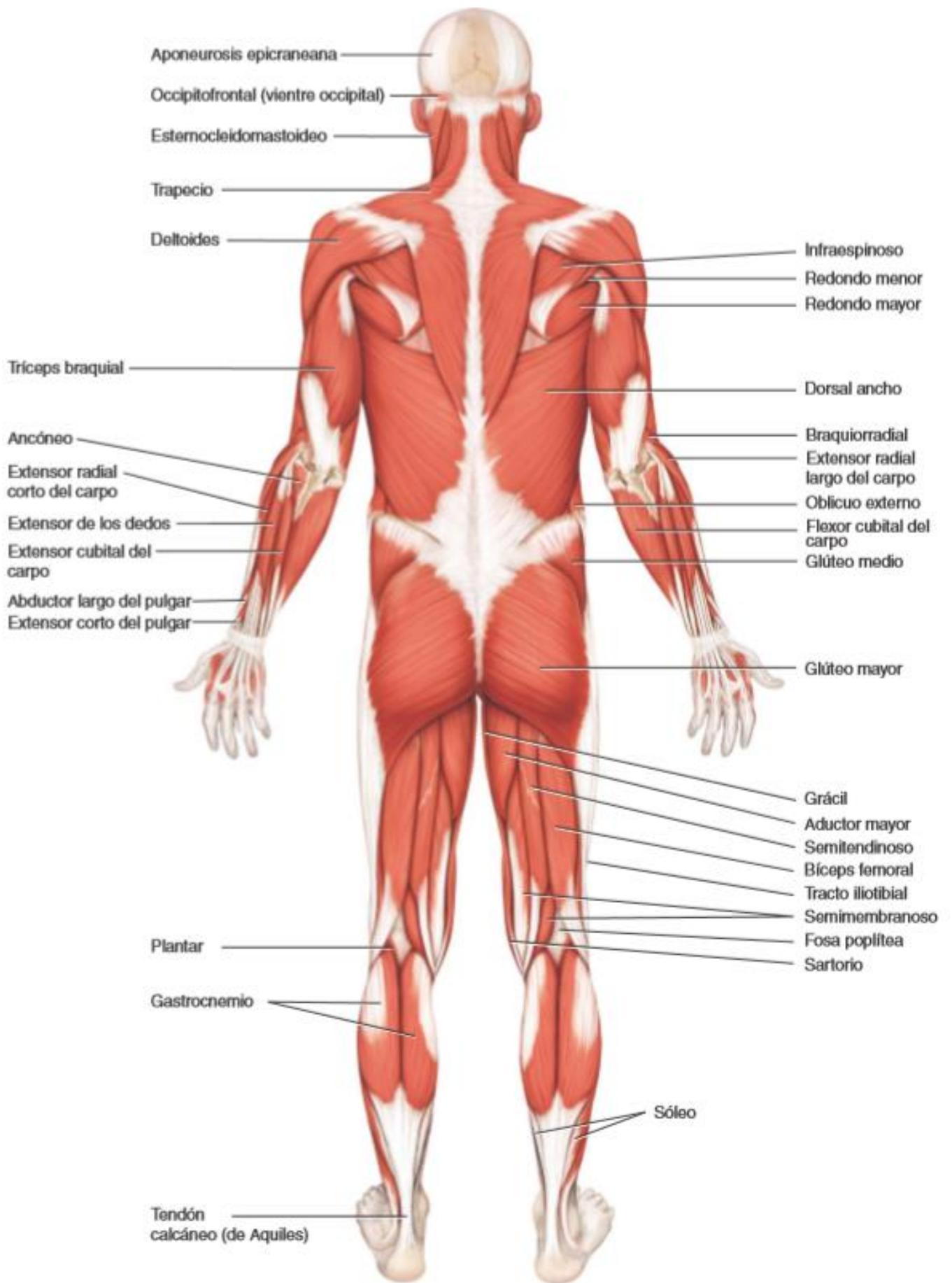

(b) Vista posterior

FUENTE:

Principios de anatomía y fisiología. 13^a Edición, editorial médica panamericana. Buenos aires-Bogotá-Caracas-Madrid-México-Porto alegre por: Gerard J. Tortora y Bryan Derrickson